

FIG. 1

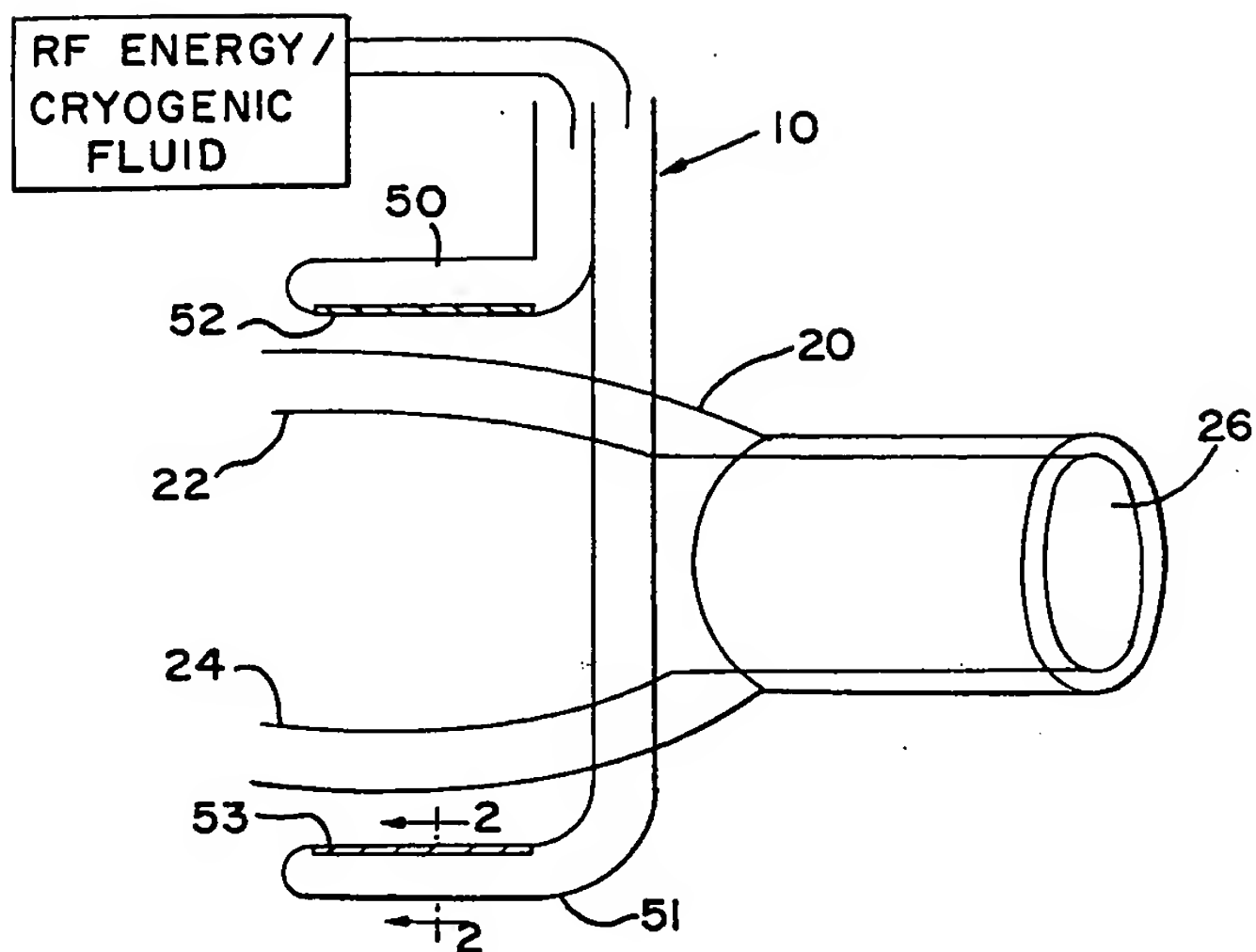

FIG. 2

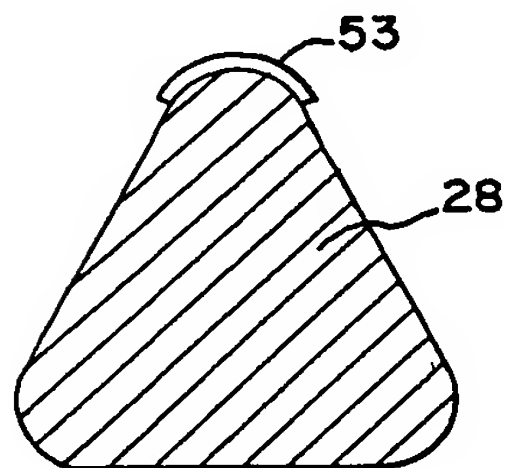

FIG. 3

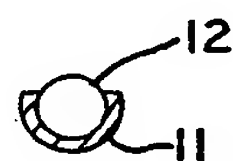

FIG. 4

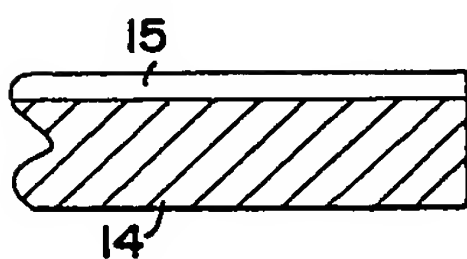

FIG. 5

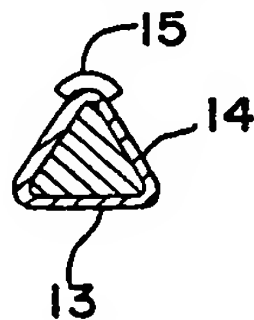

FIG. 6



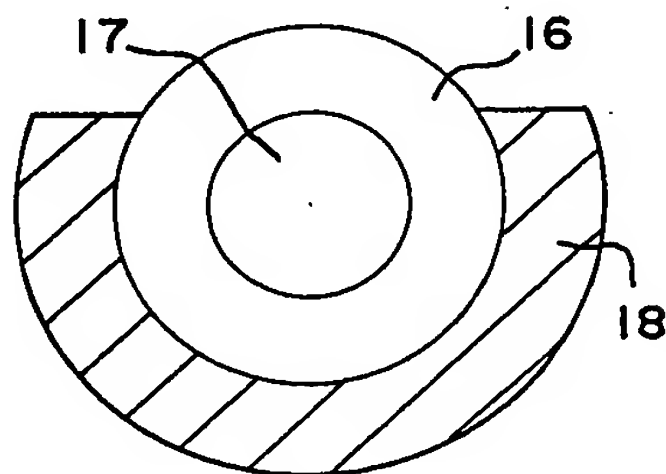

10015862-121201

FIG.7

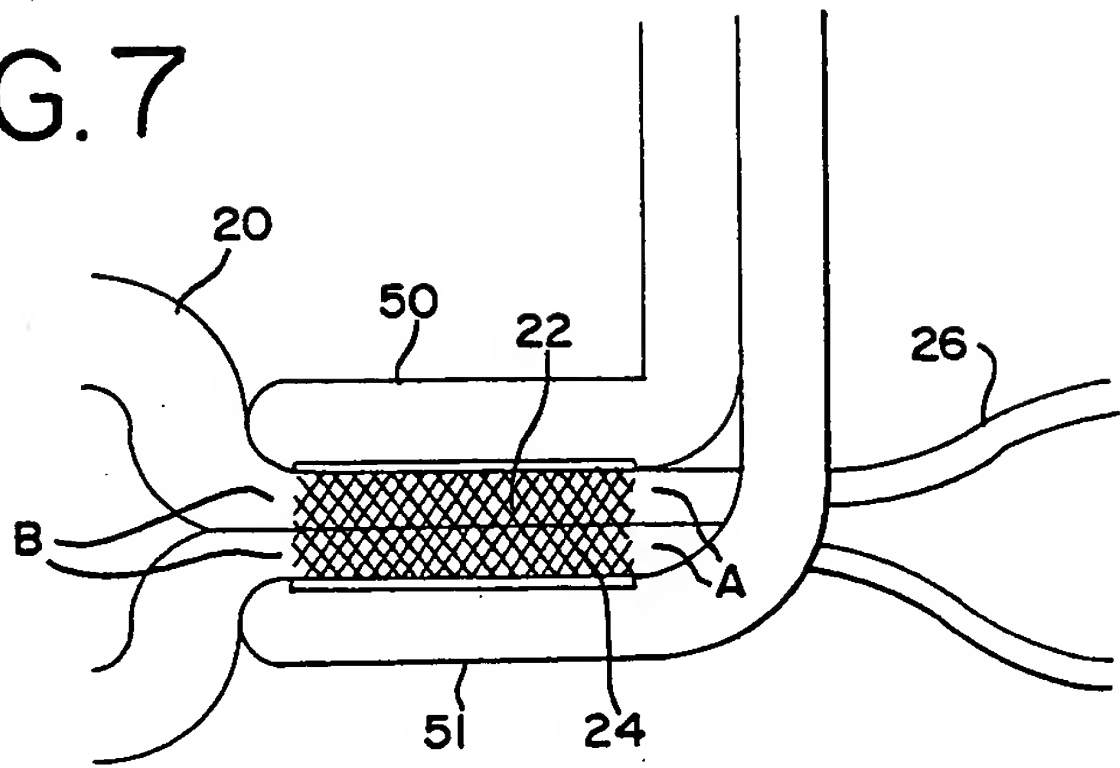

FIG.8

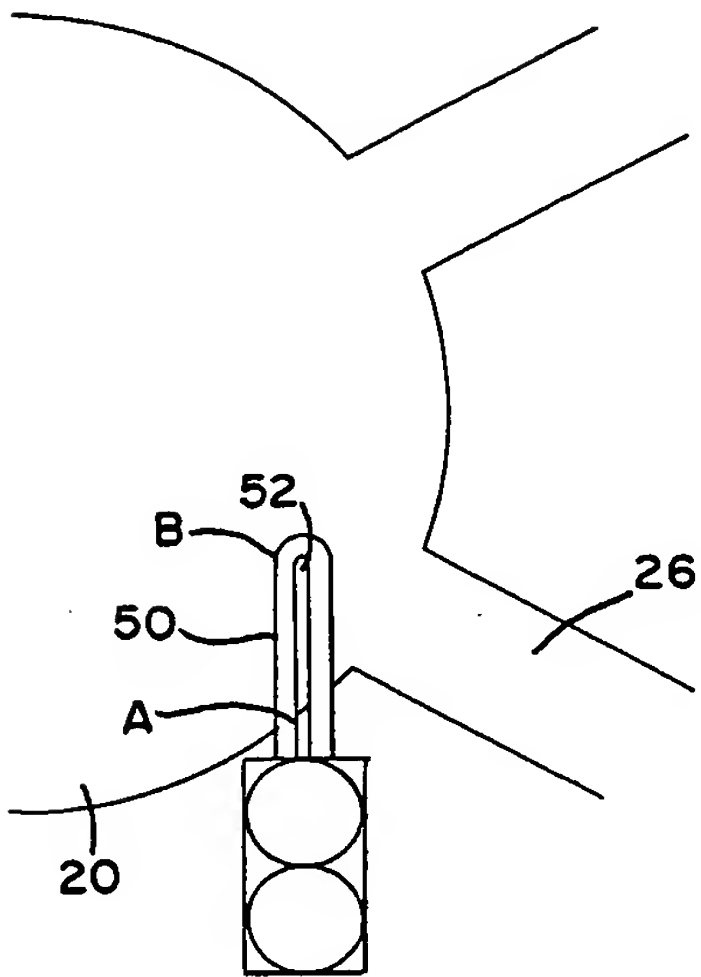

FIG.9

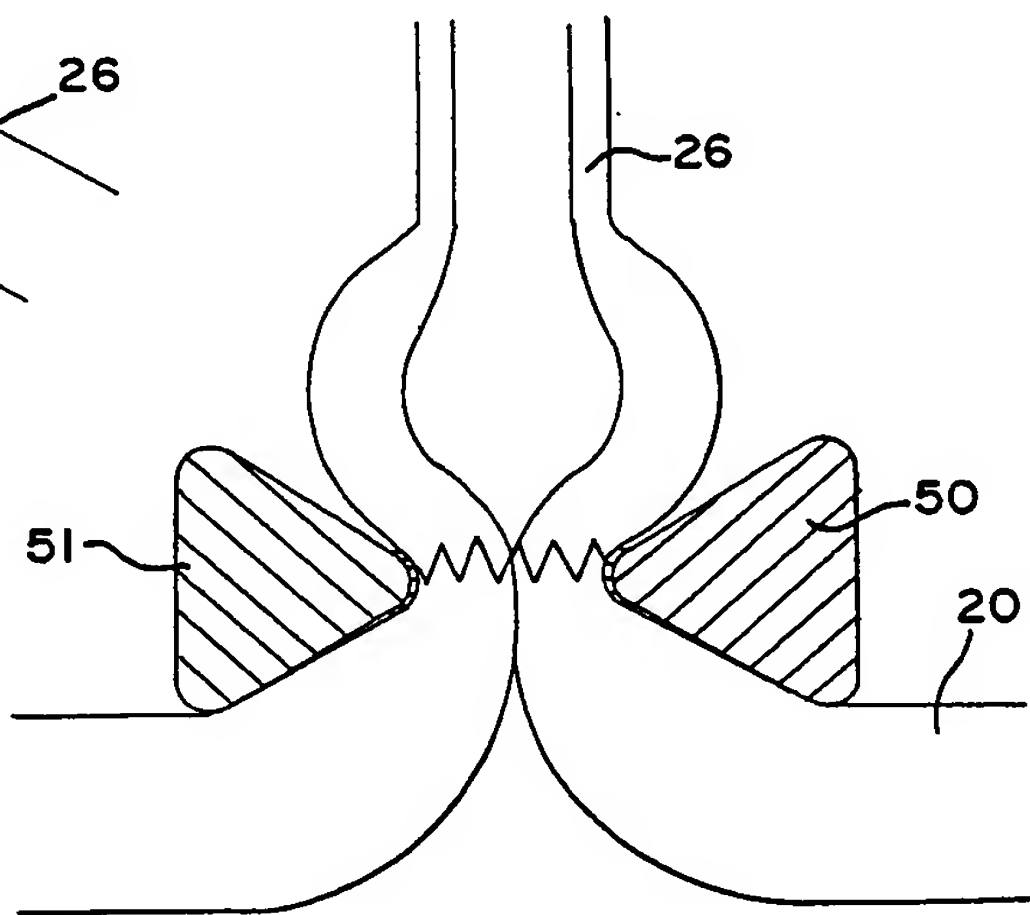

FIG.10

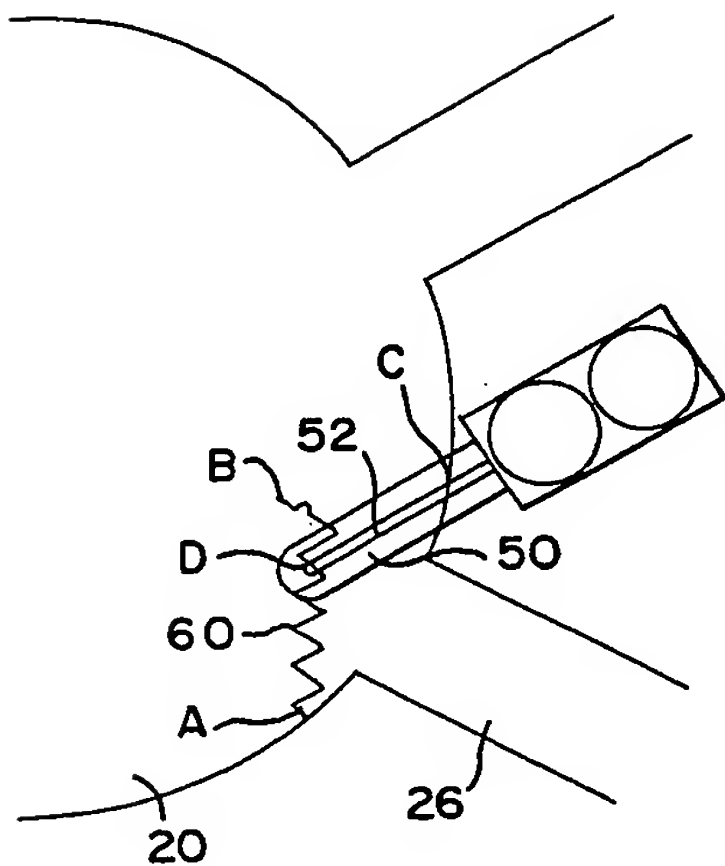

FIG.11

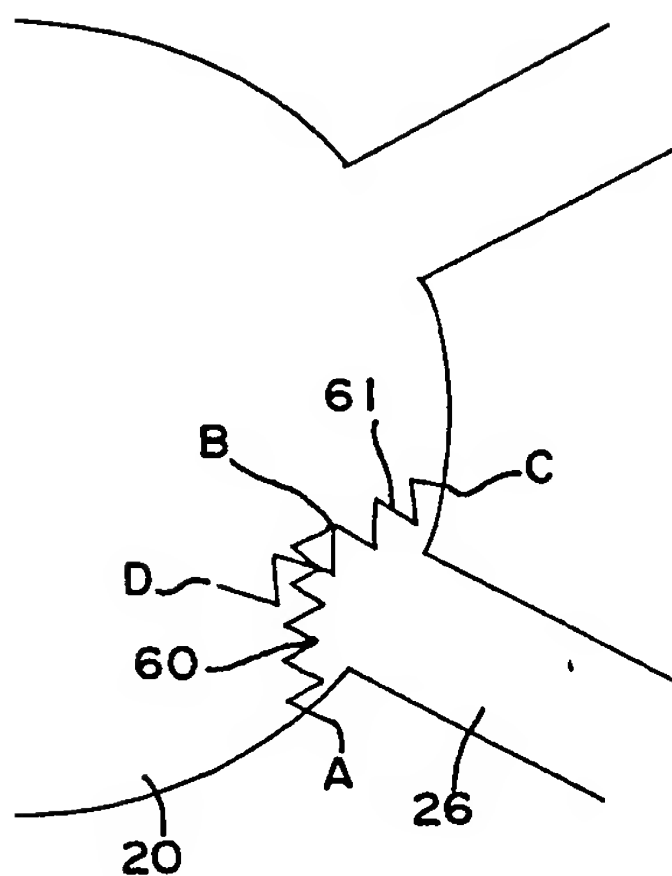

FIG.12

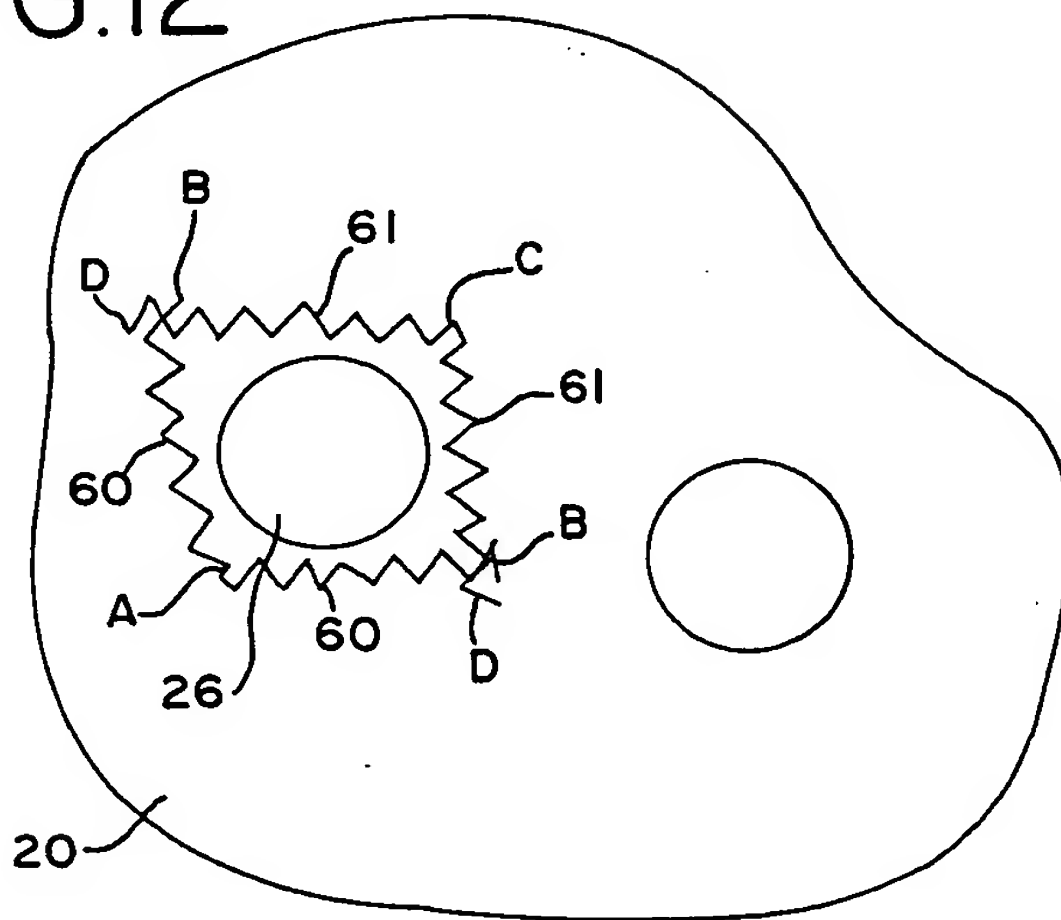

FIG.13

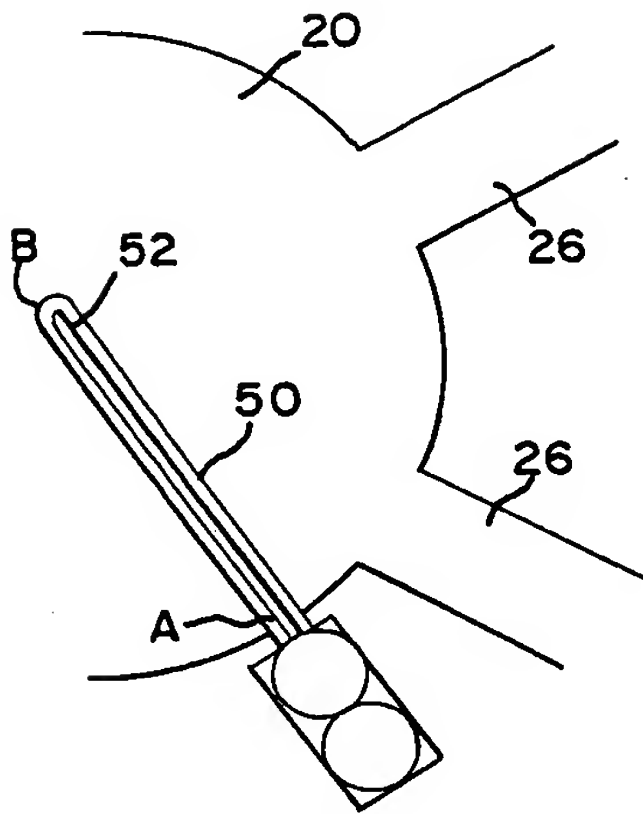

FIG.14

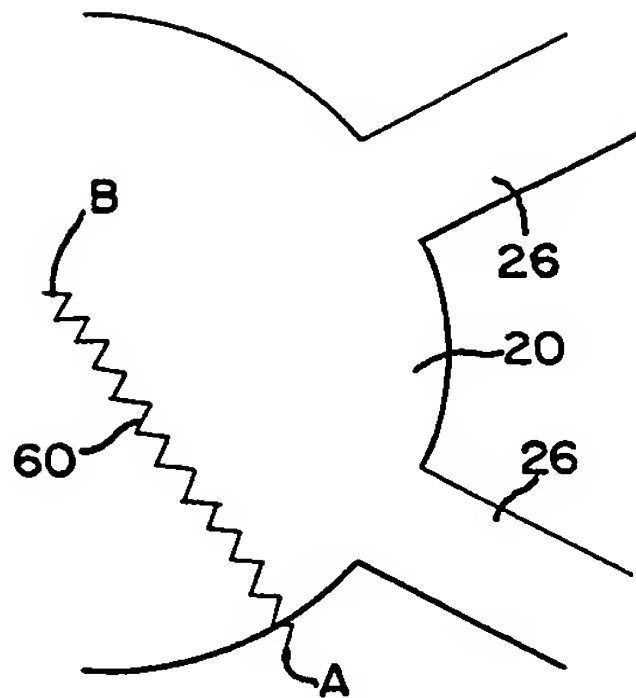

FIG.16

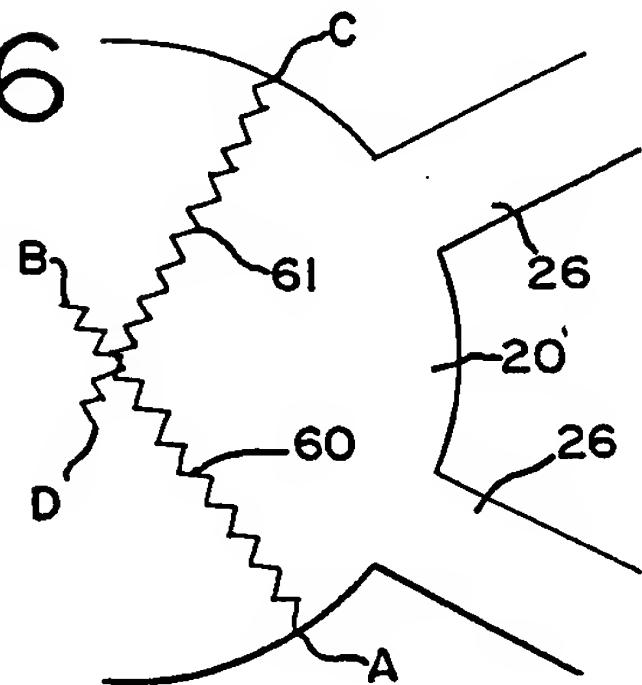

FIG.15

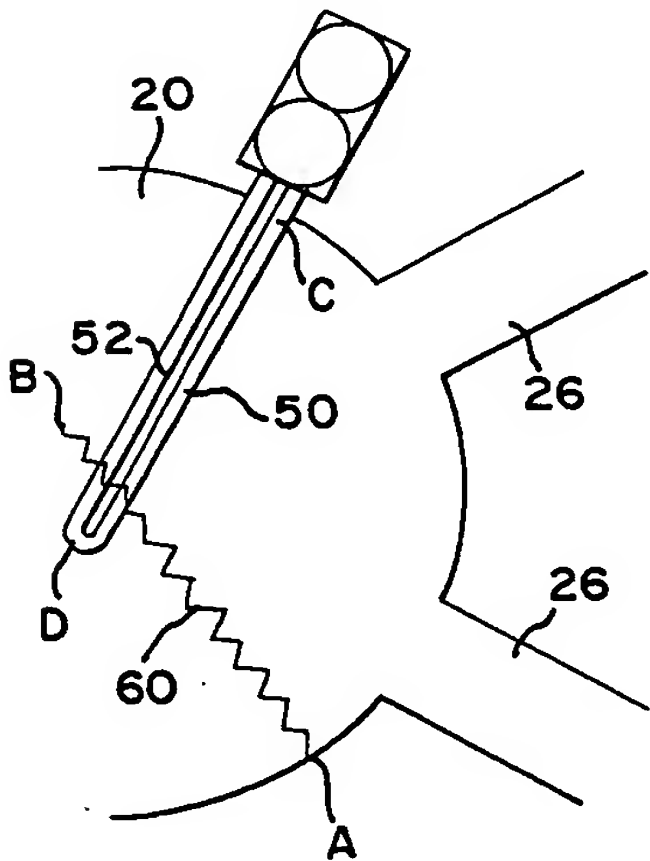

FIG.17

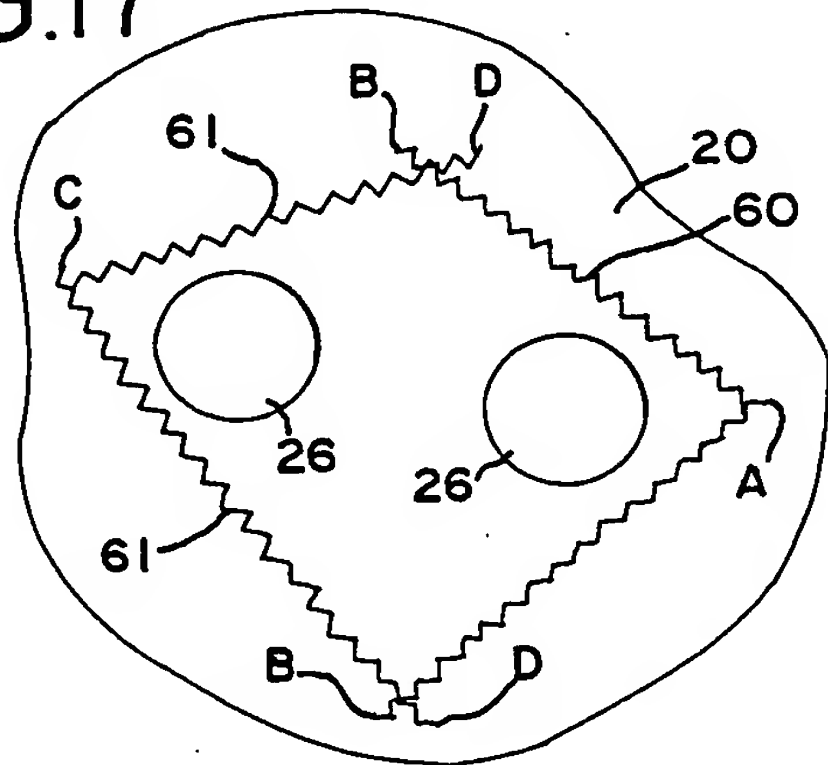

FIG. 18

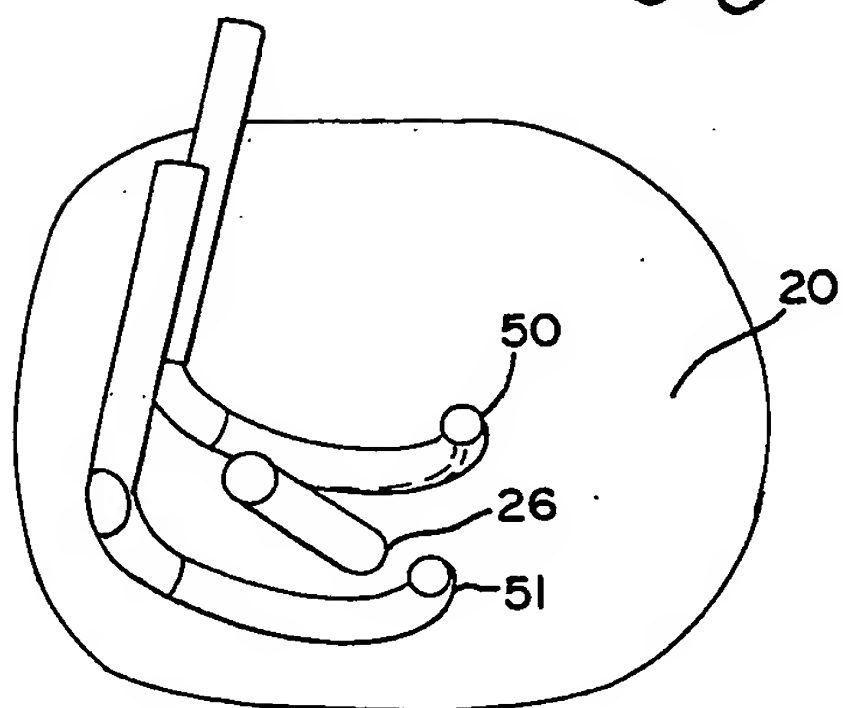

FIG. 20

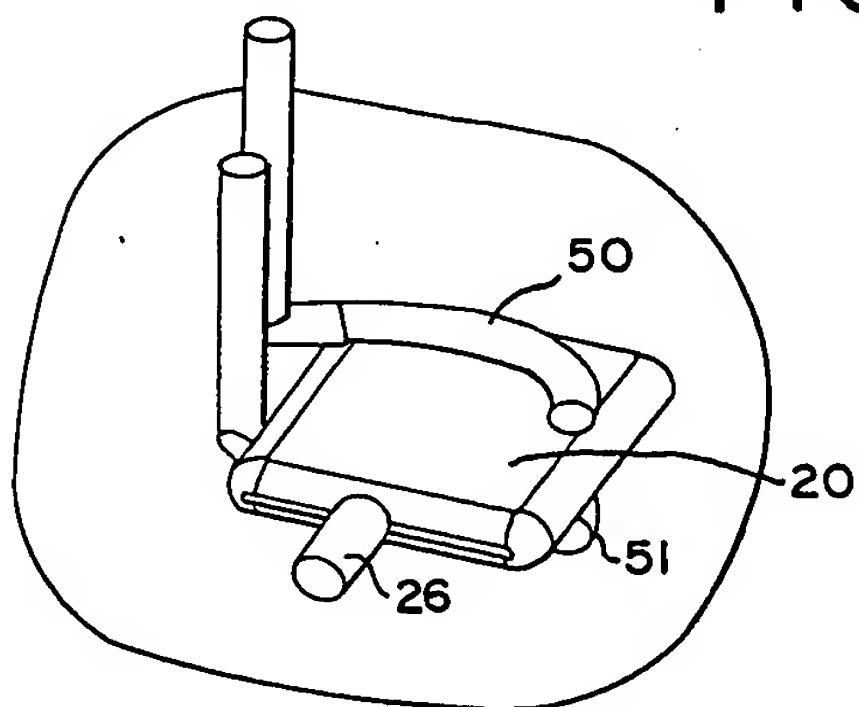

FIG. 19

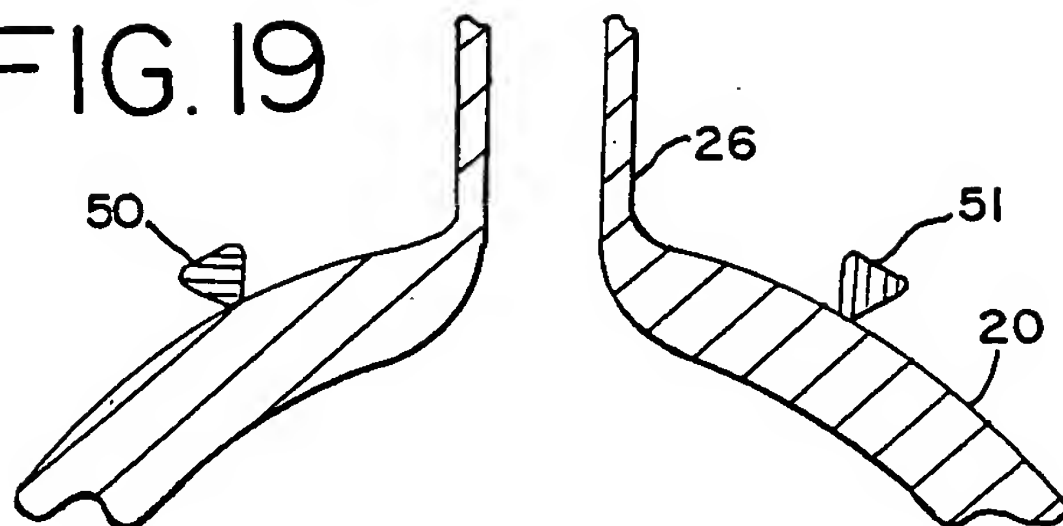

FIG. 21

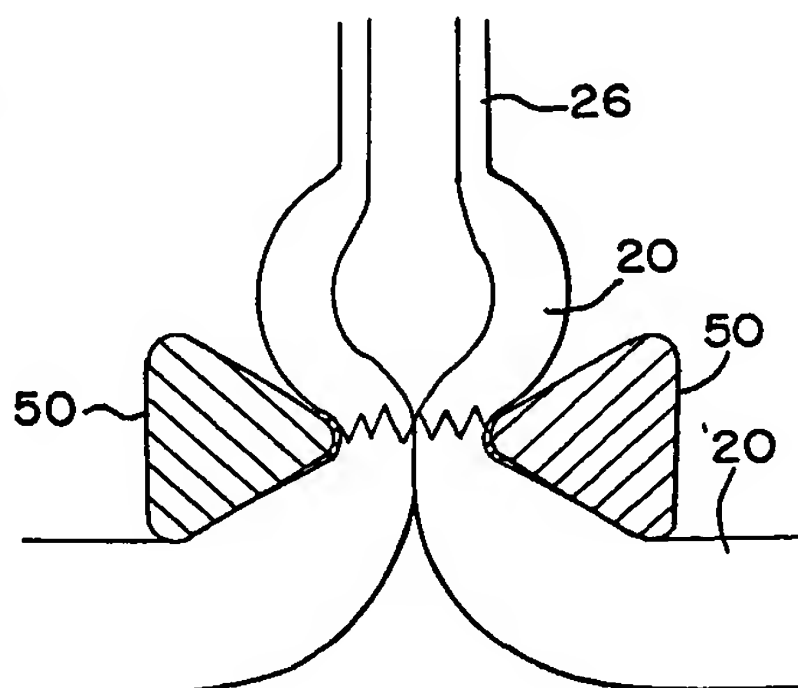

FIG. 22



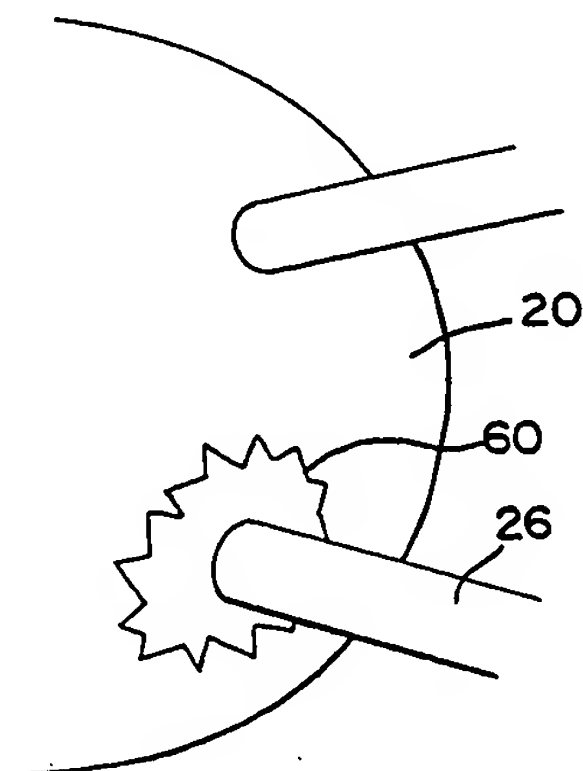

10015862.121201

FIG.24

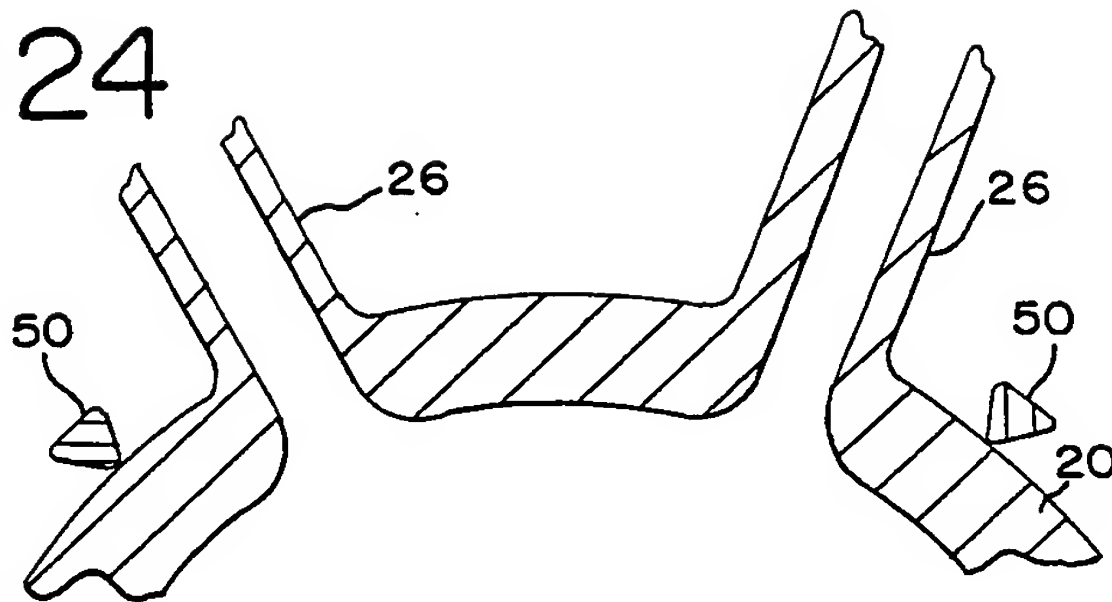

FIG.23

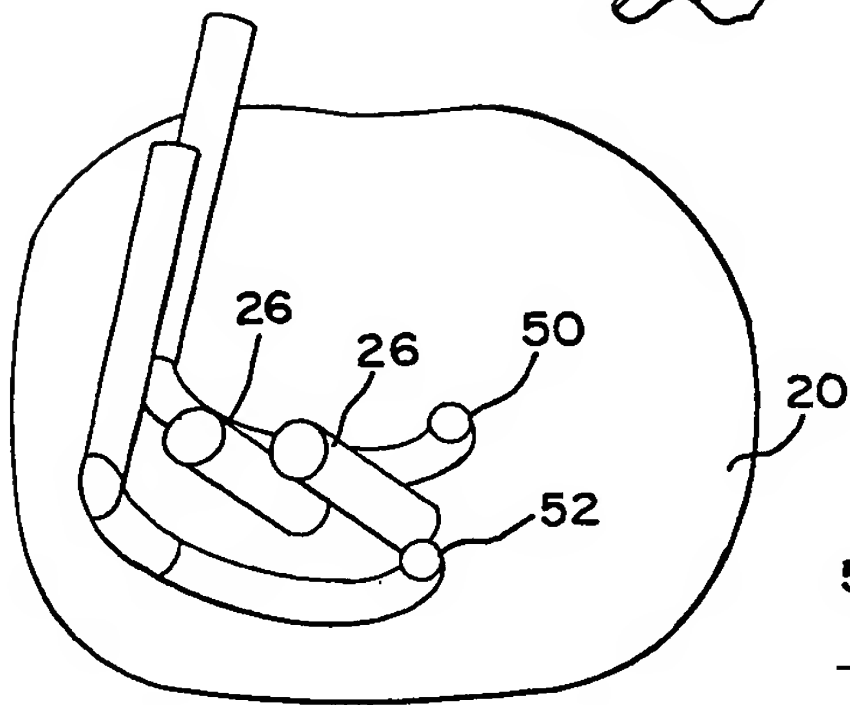

FIG.26

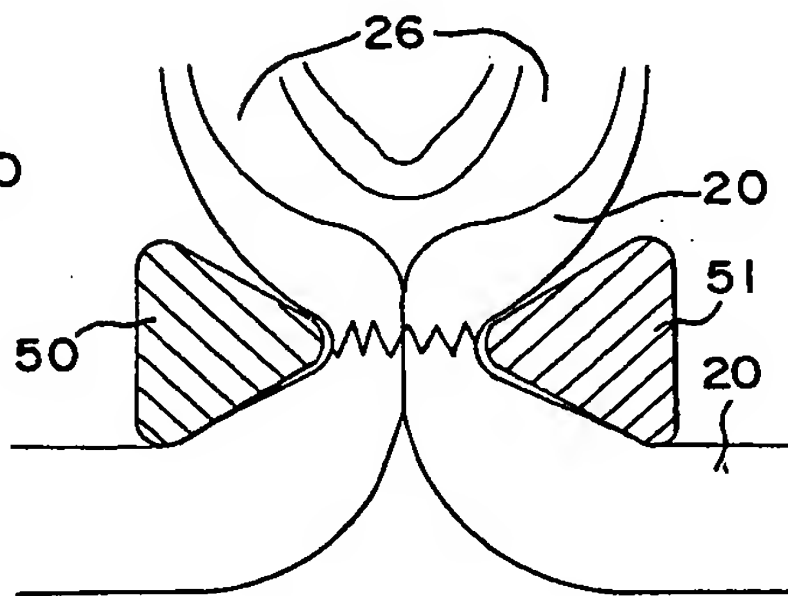

FIG.25

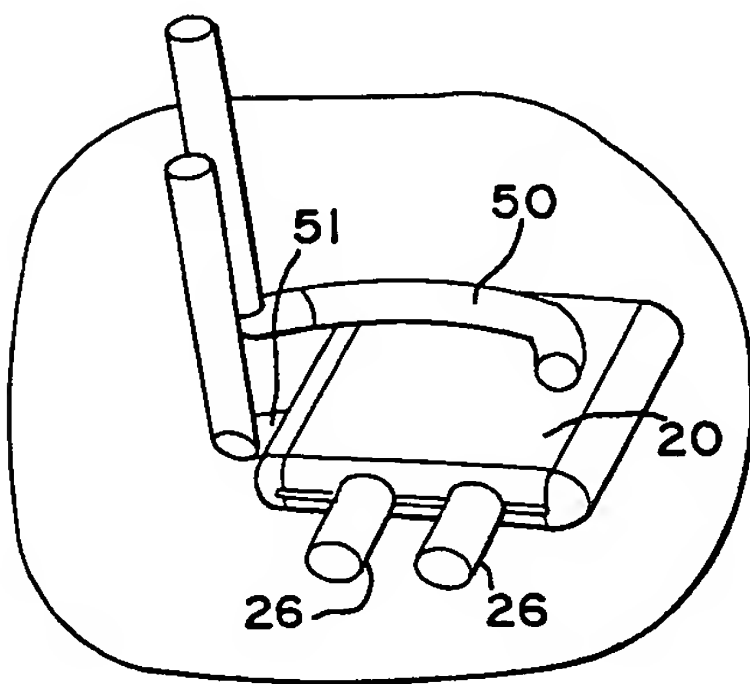

FIG.27

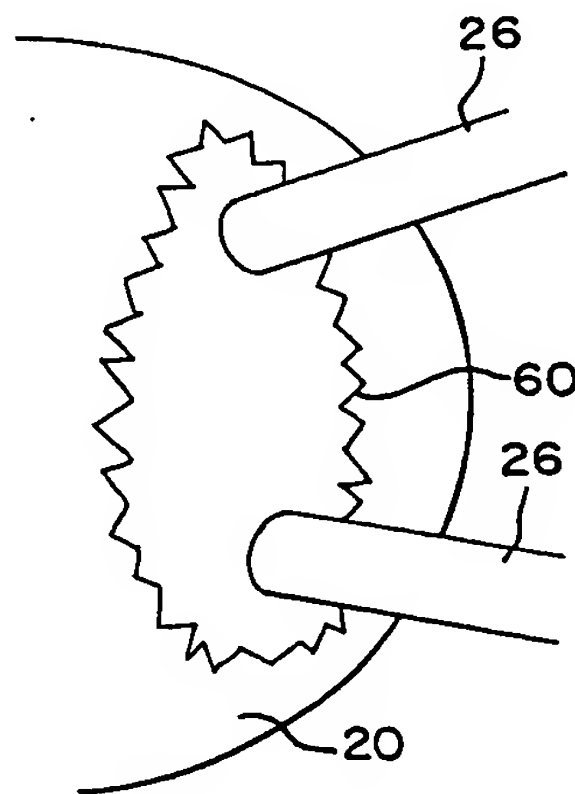

FIG. 28

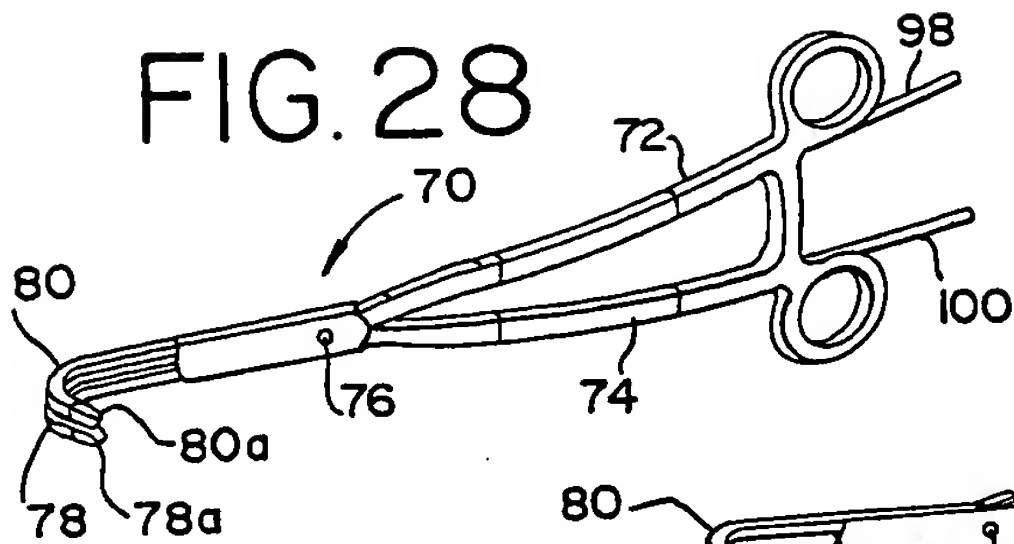

FIG. 29

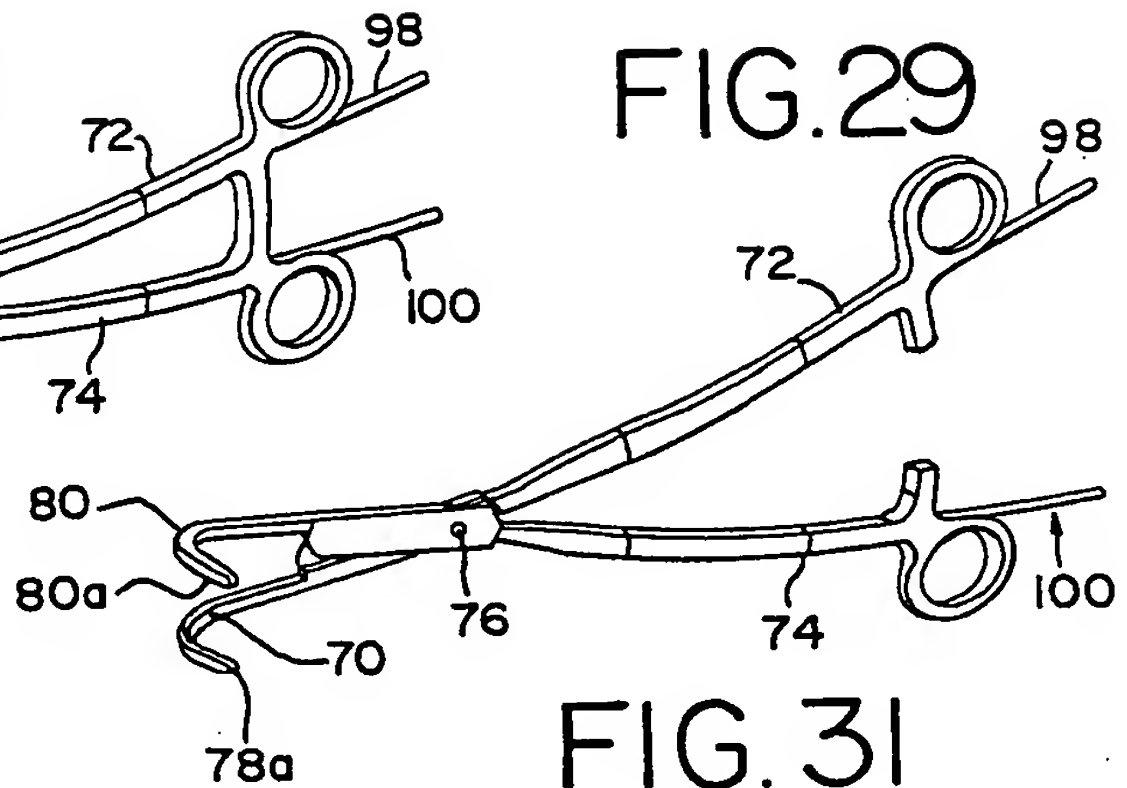

FIG. 30

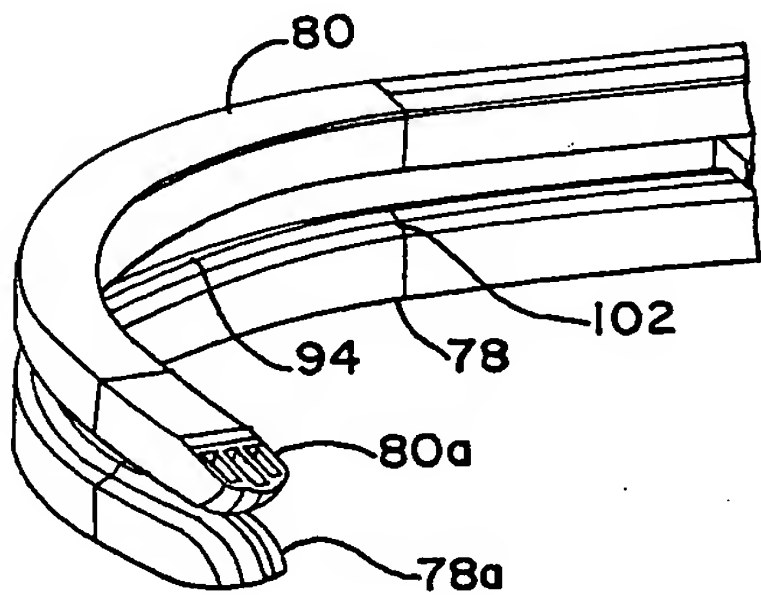

FIG. 31

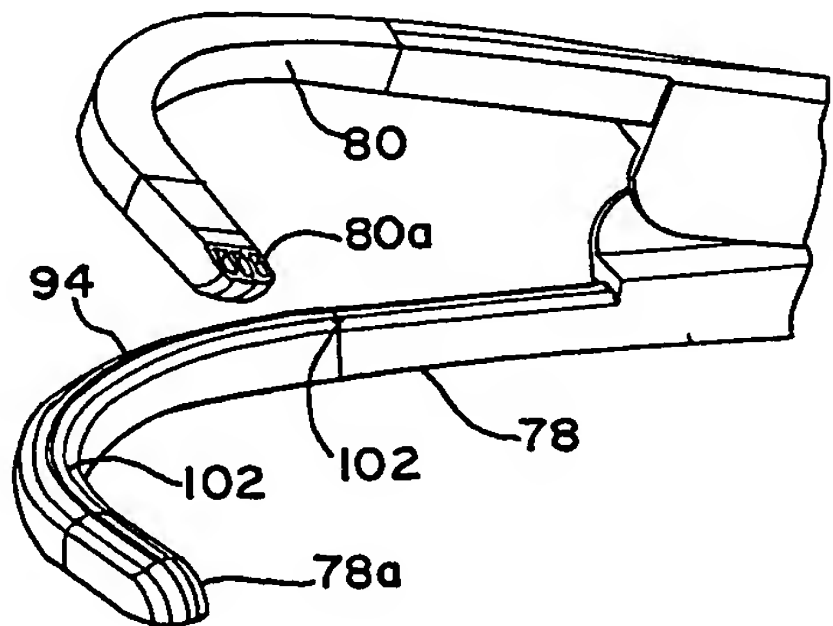

FIG. 32



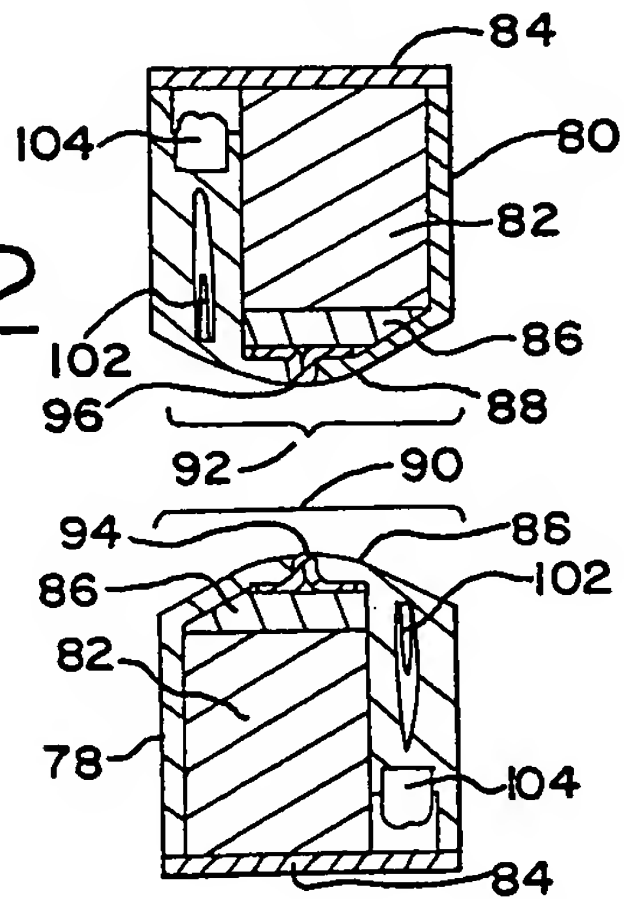

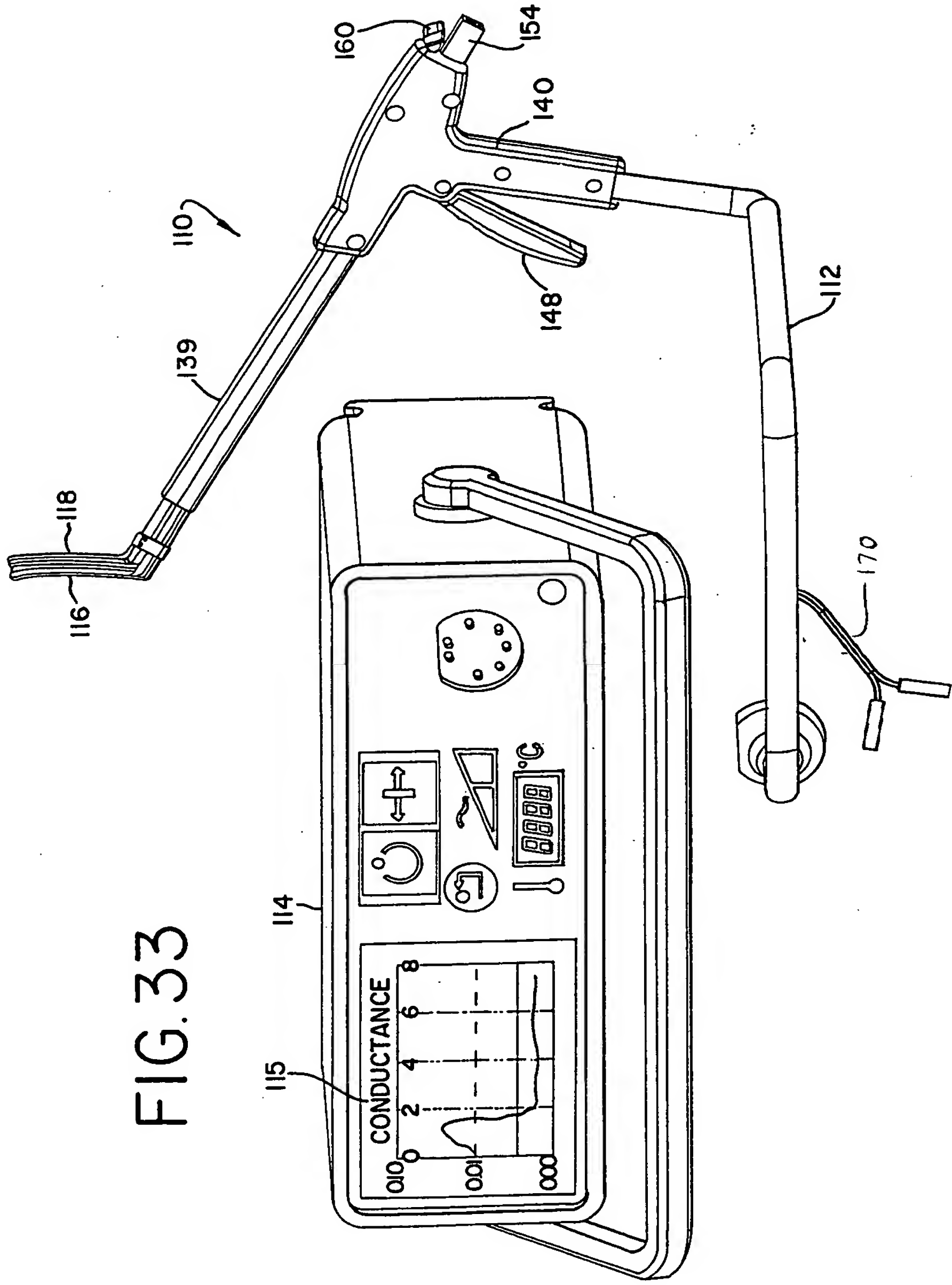

FIG. 34

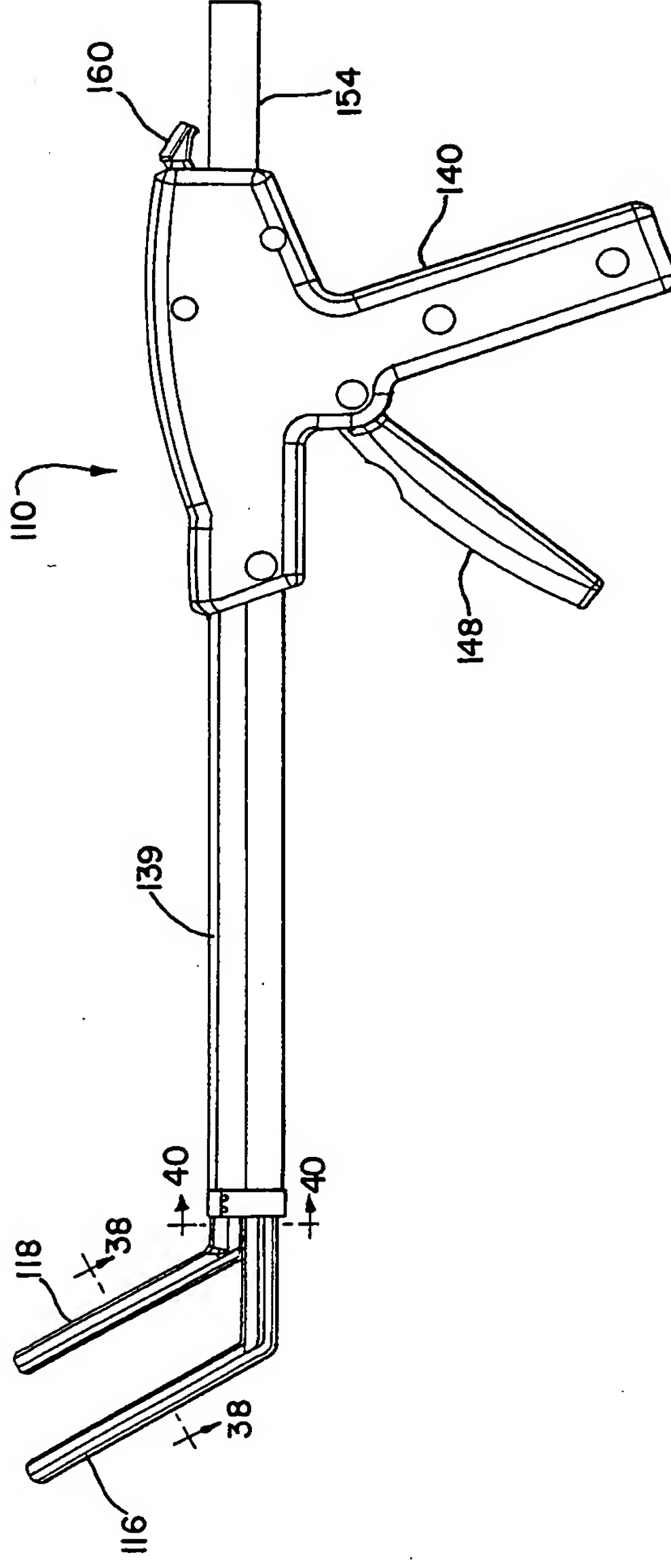

FIG.35



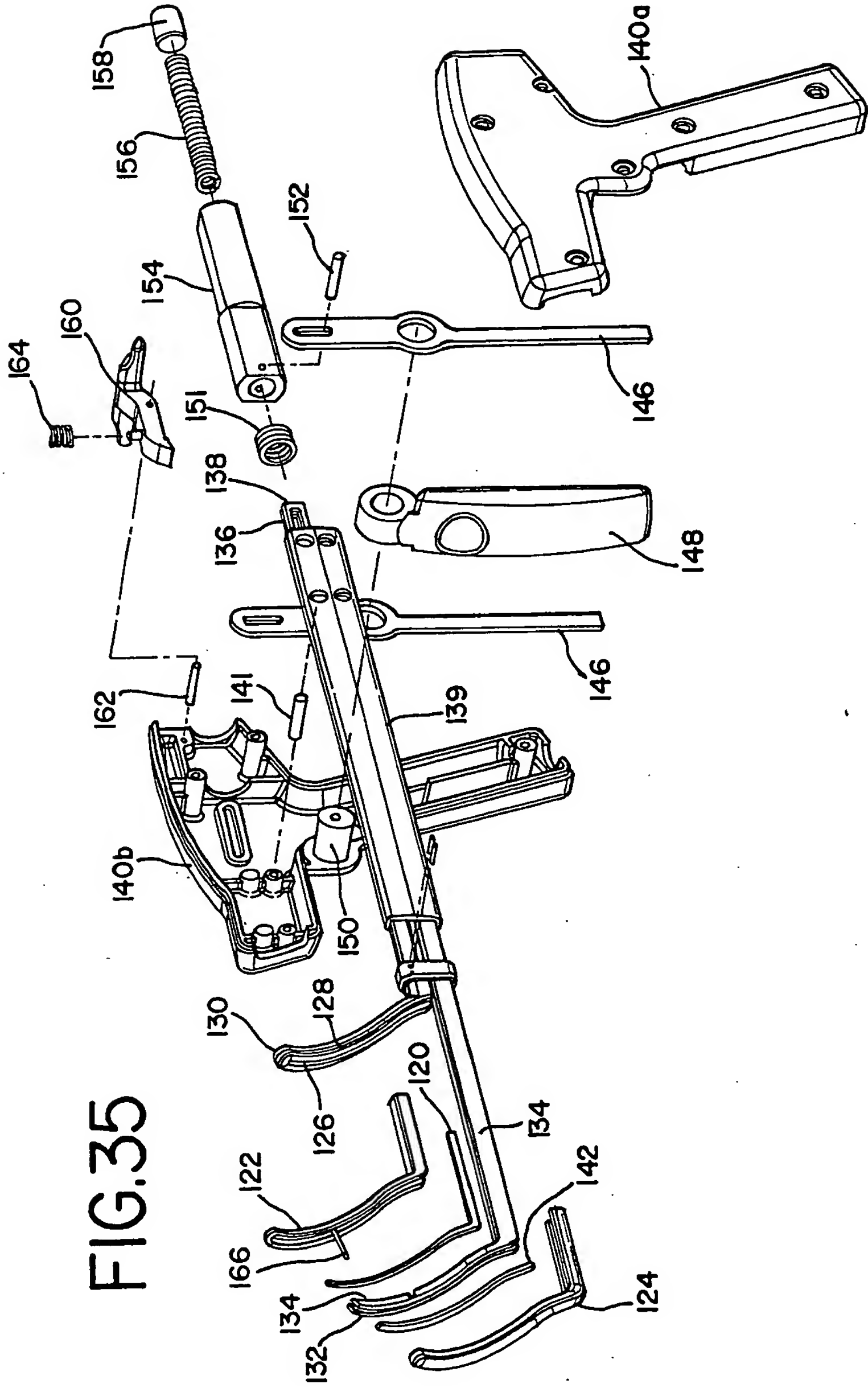

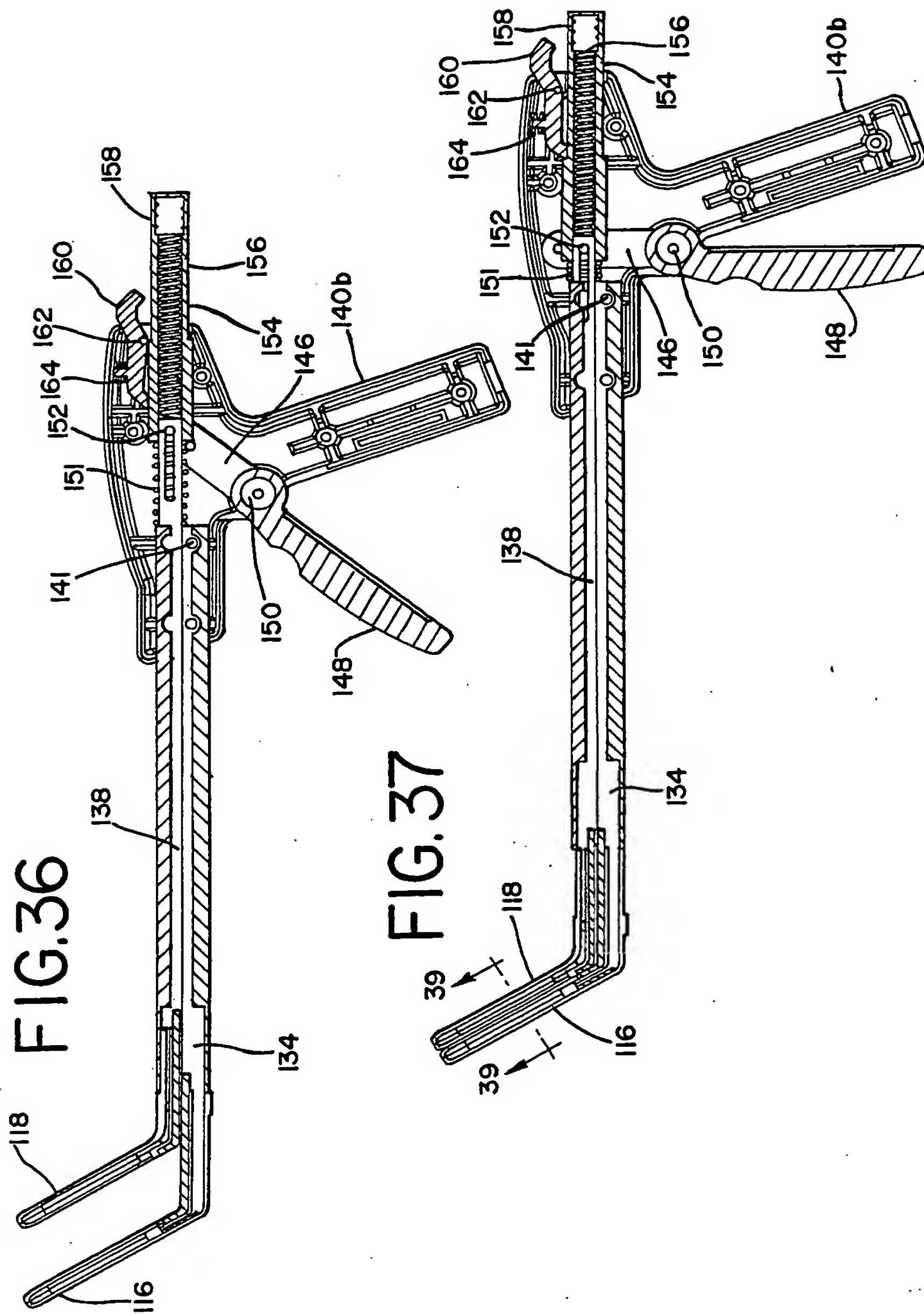

FIG.38

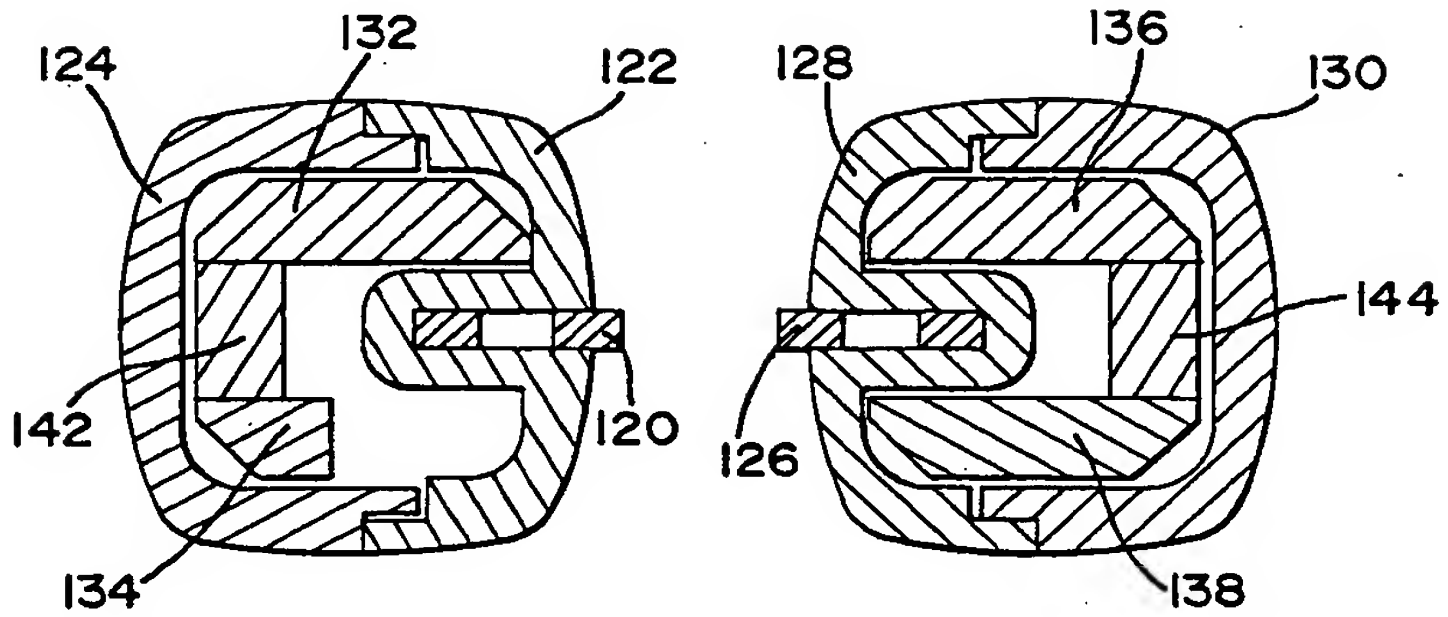

FIG.39

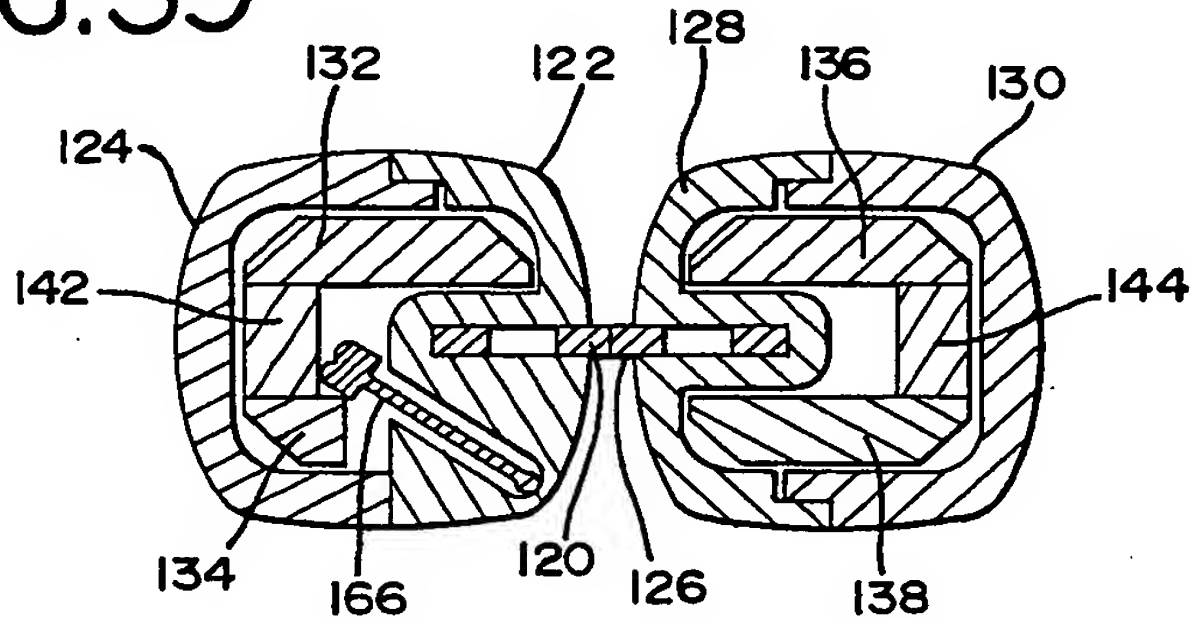

FIG.40

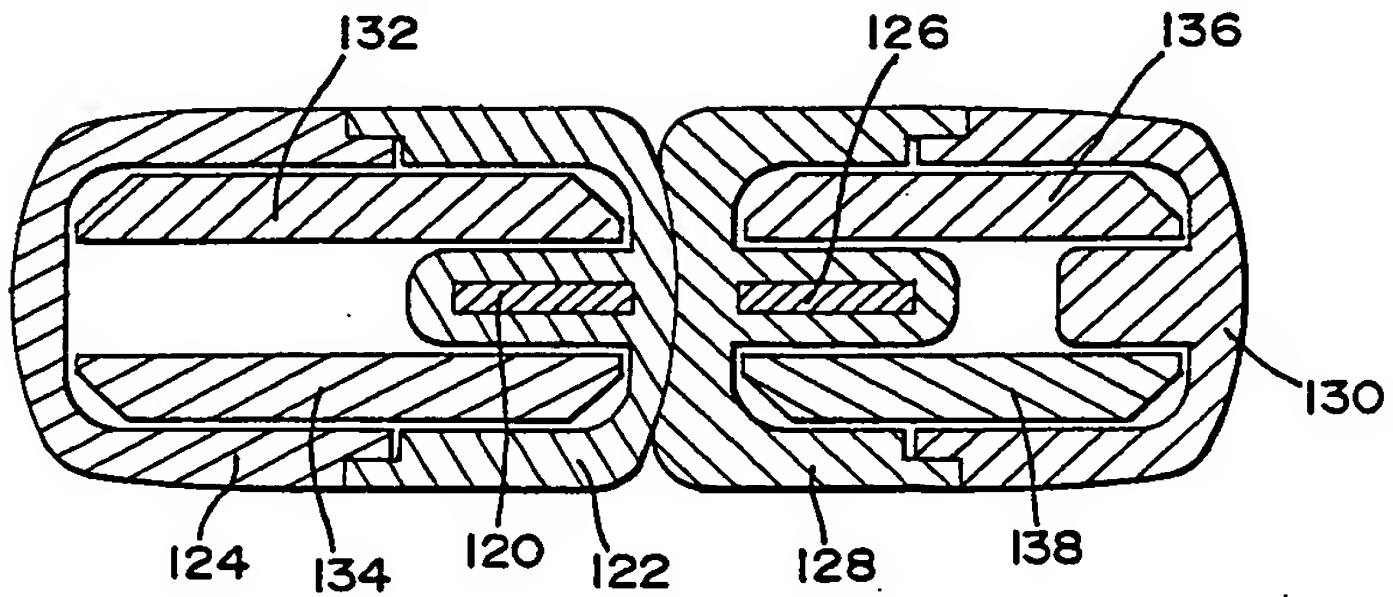

FIG.41

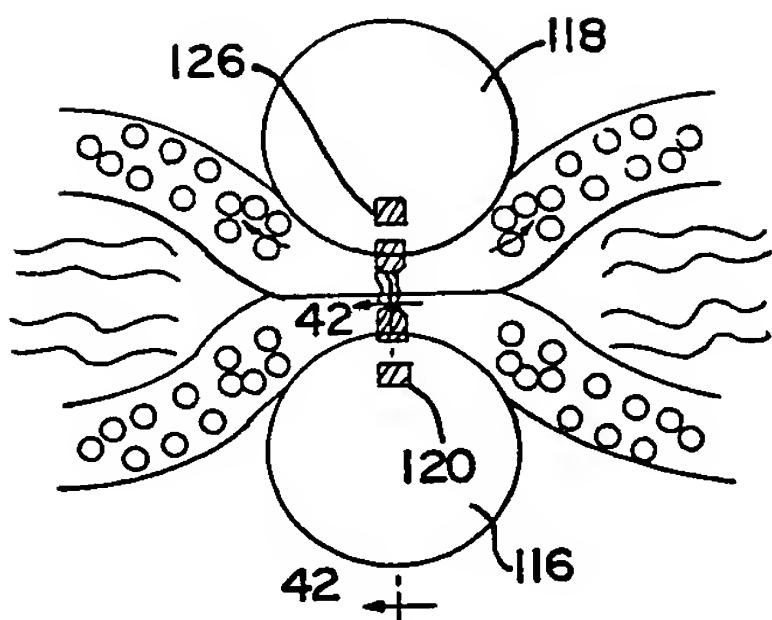

FIG.42

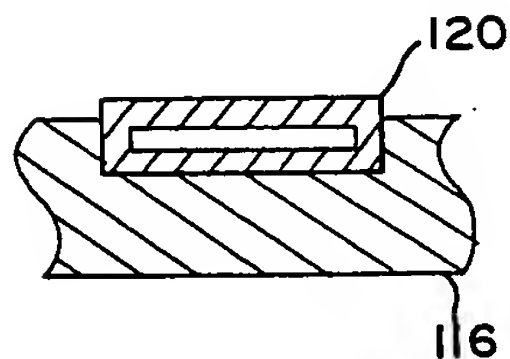

FIG.43

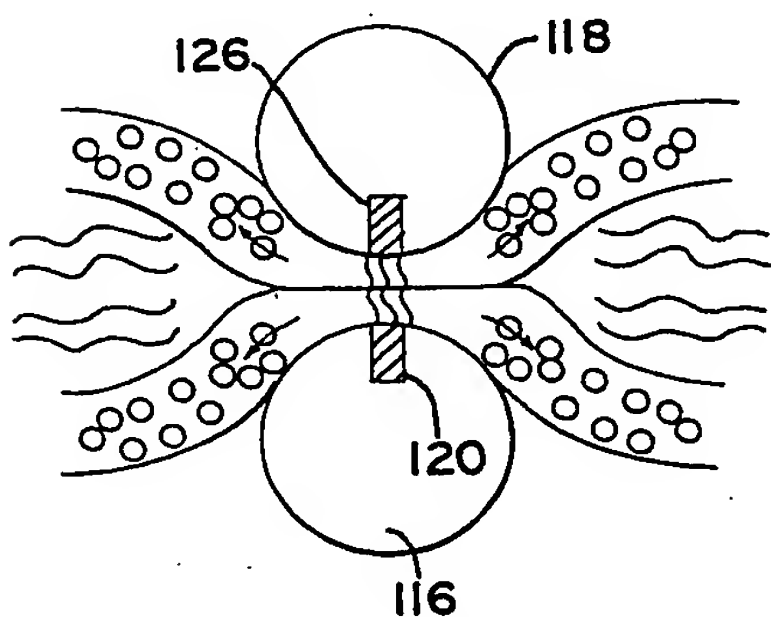

FIG.44

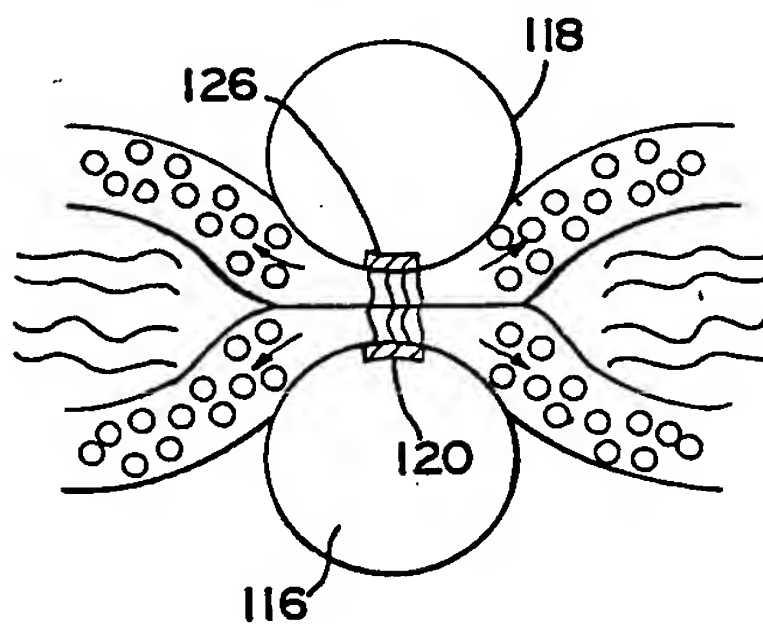

FIG.45

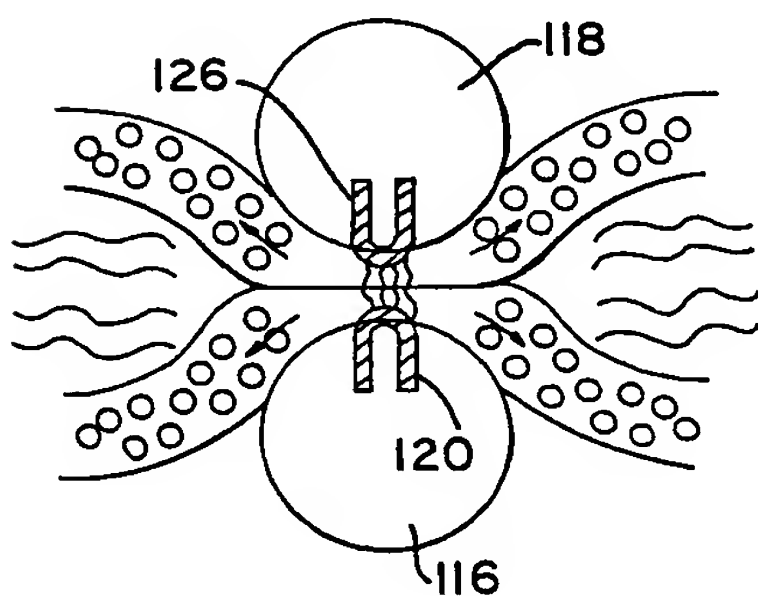

FIG.46

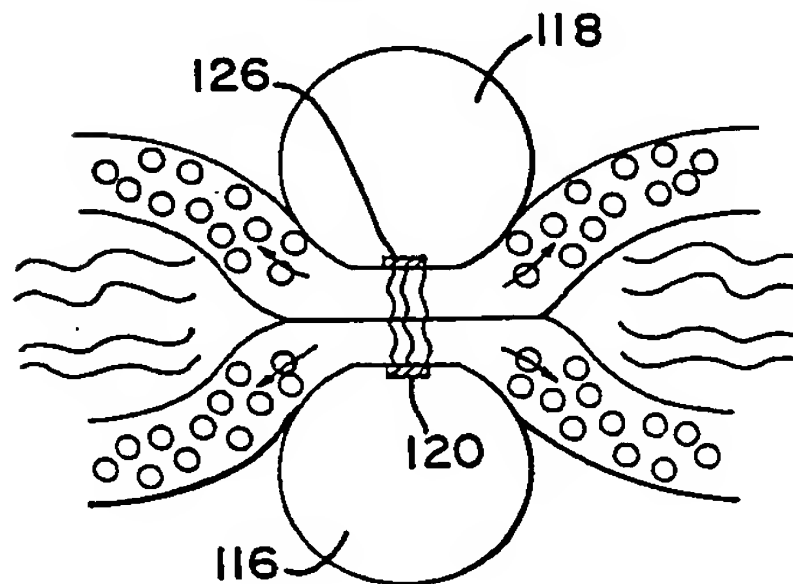

FIG.47

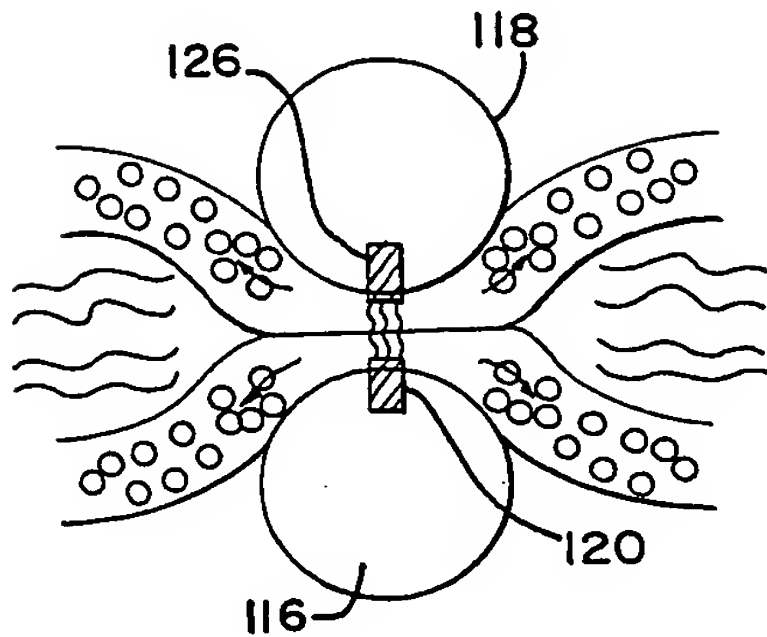

FIG.48

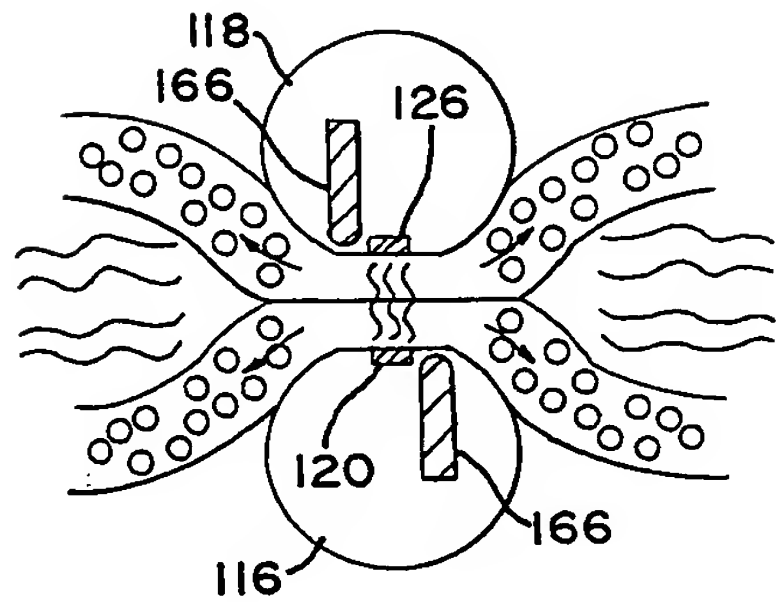

FIG.49

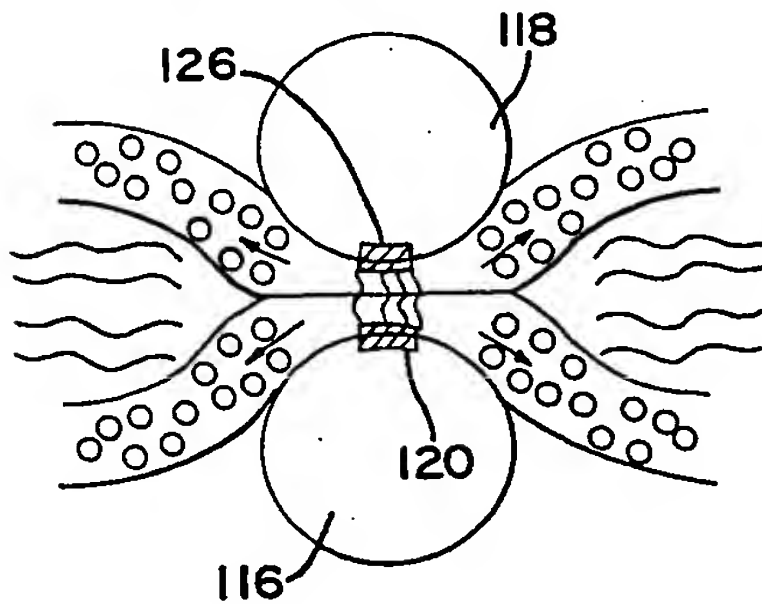

FIG.50

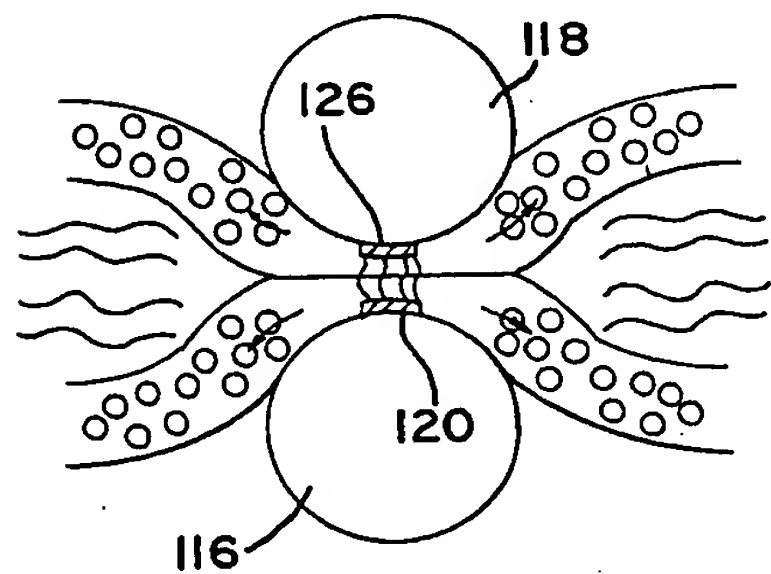

FIG.51

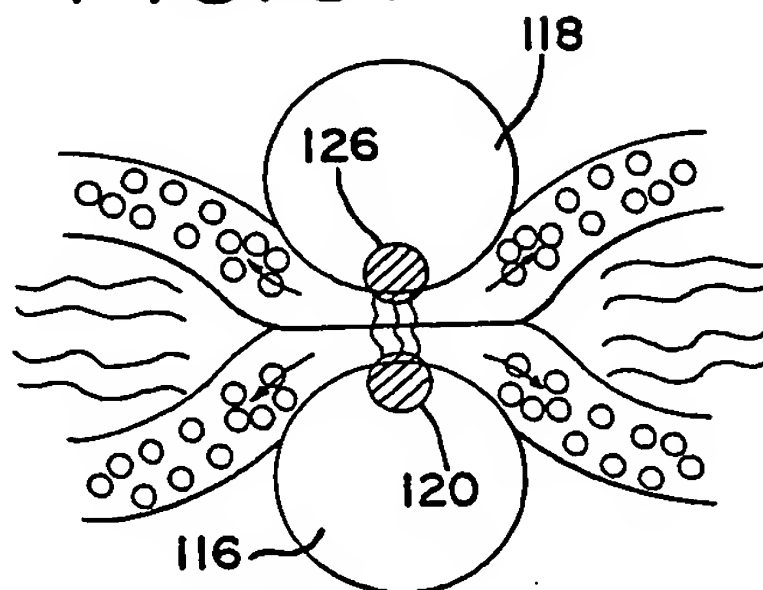

FIG.52A

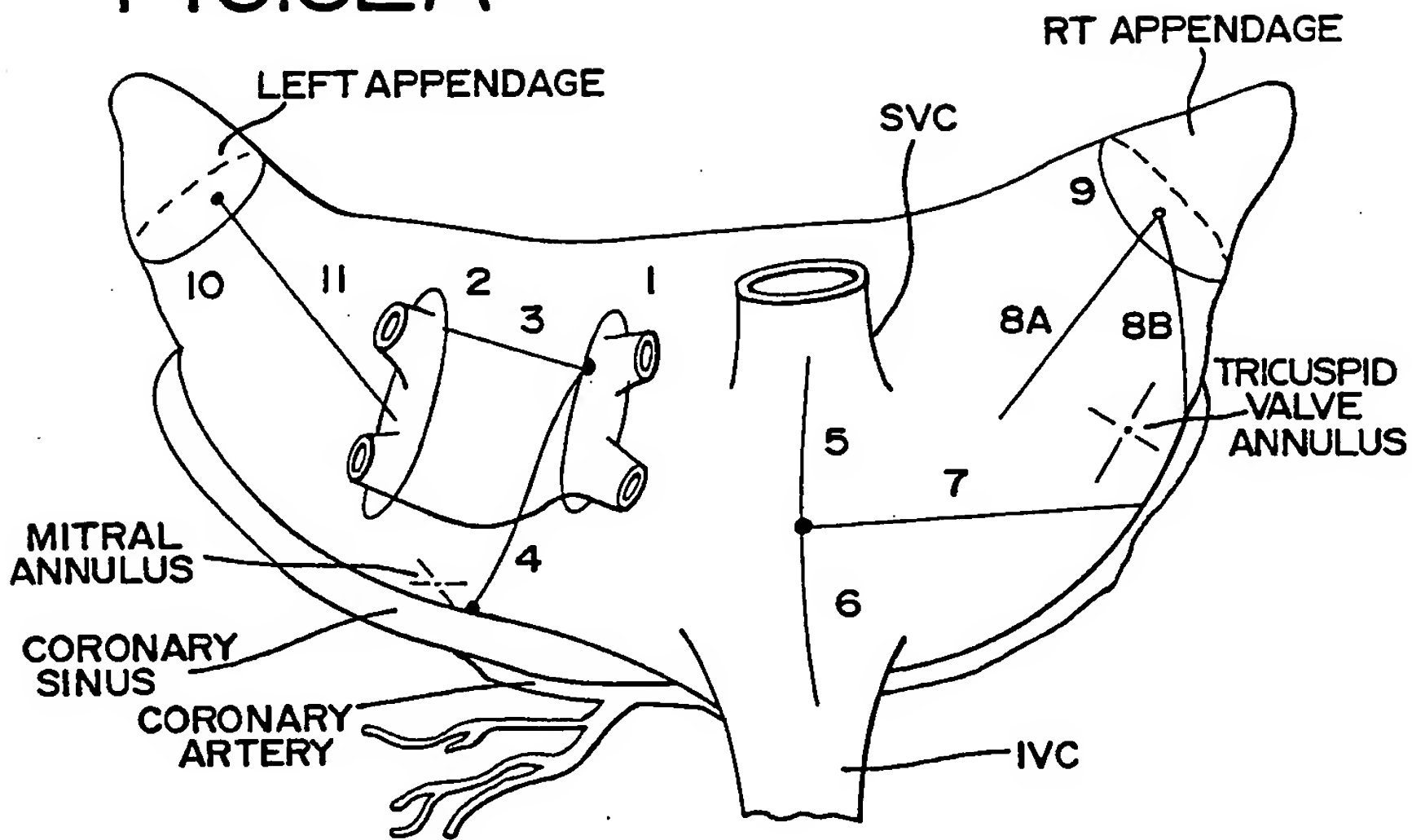

FIG.52B

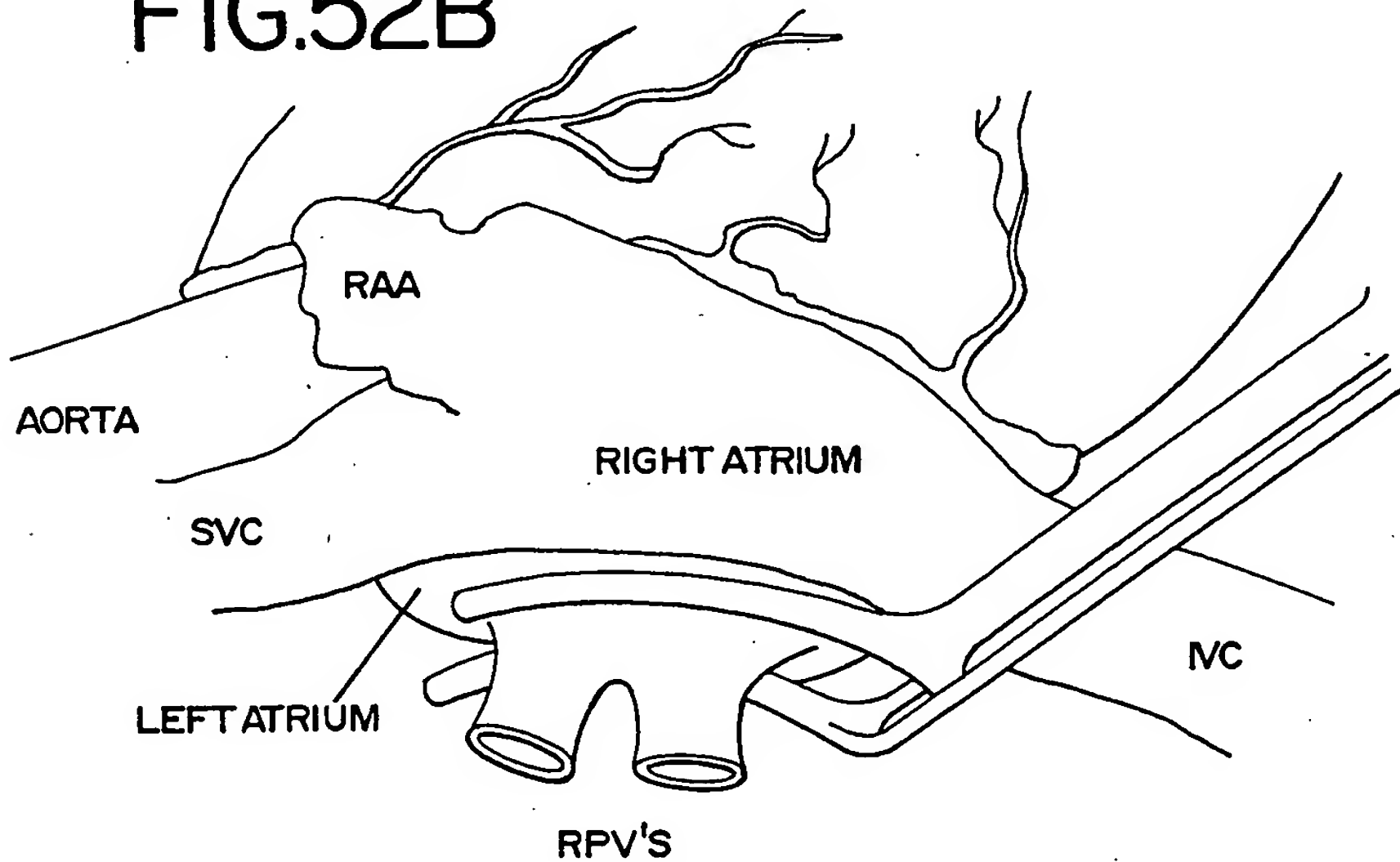

FIG.52C

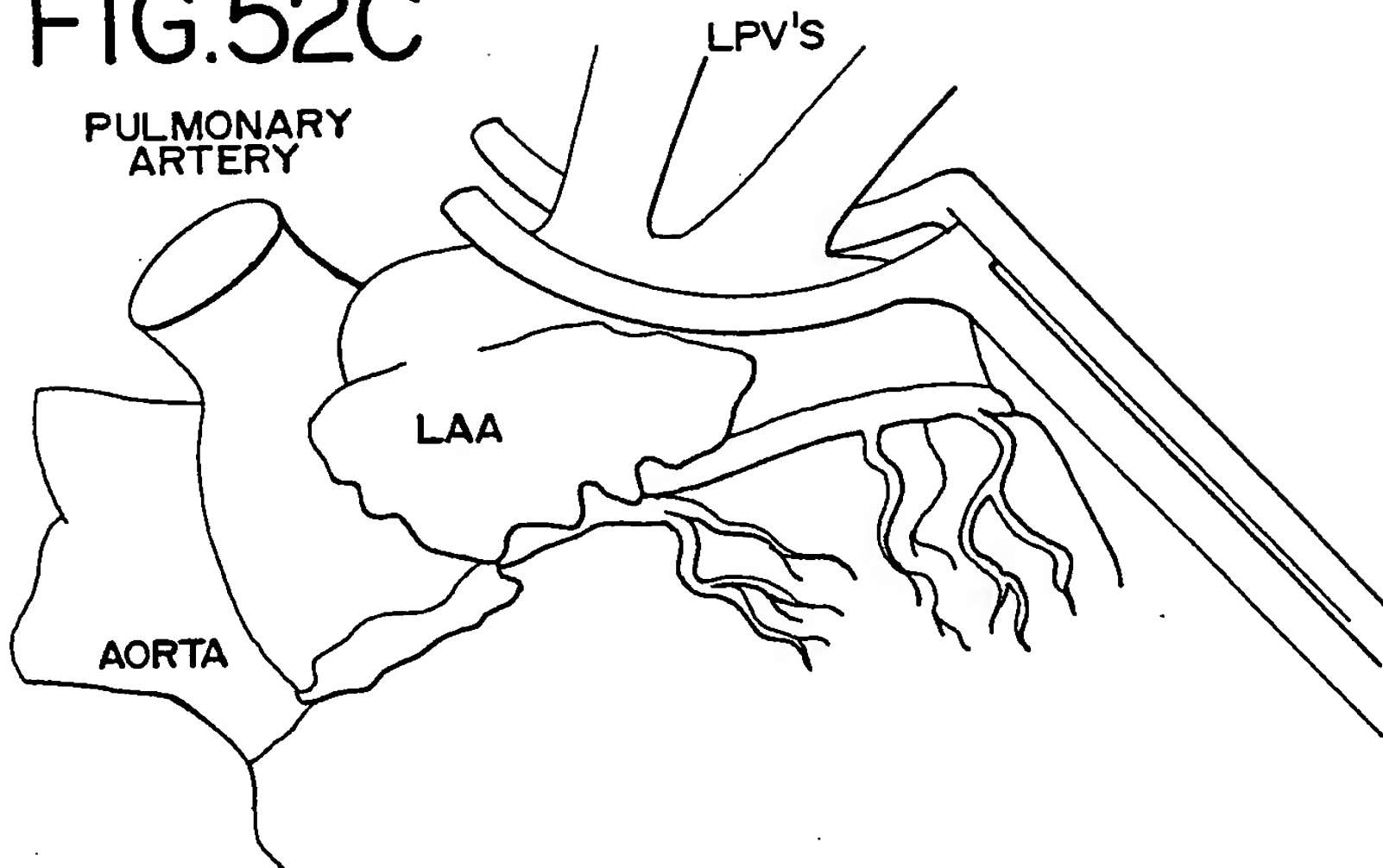

FIG.52D

HEART LIFTED

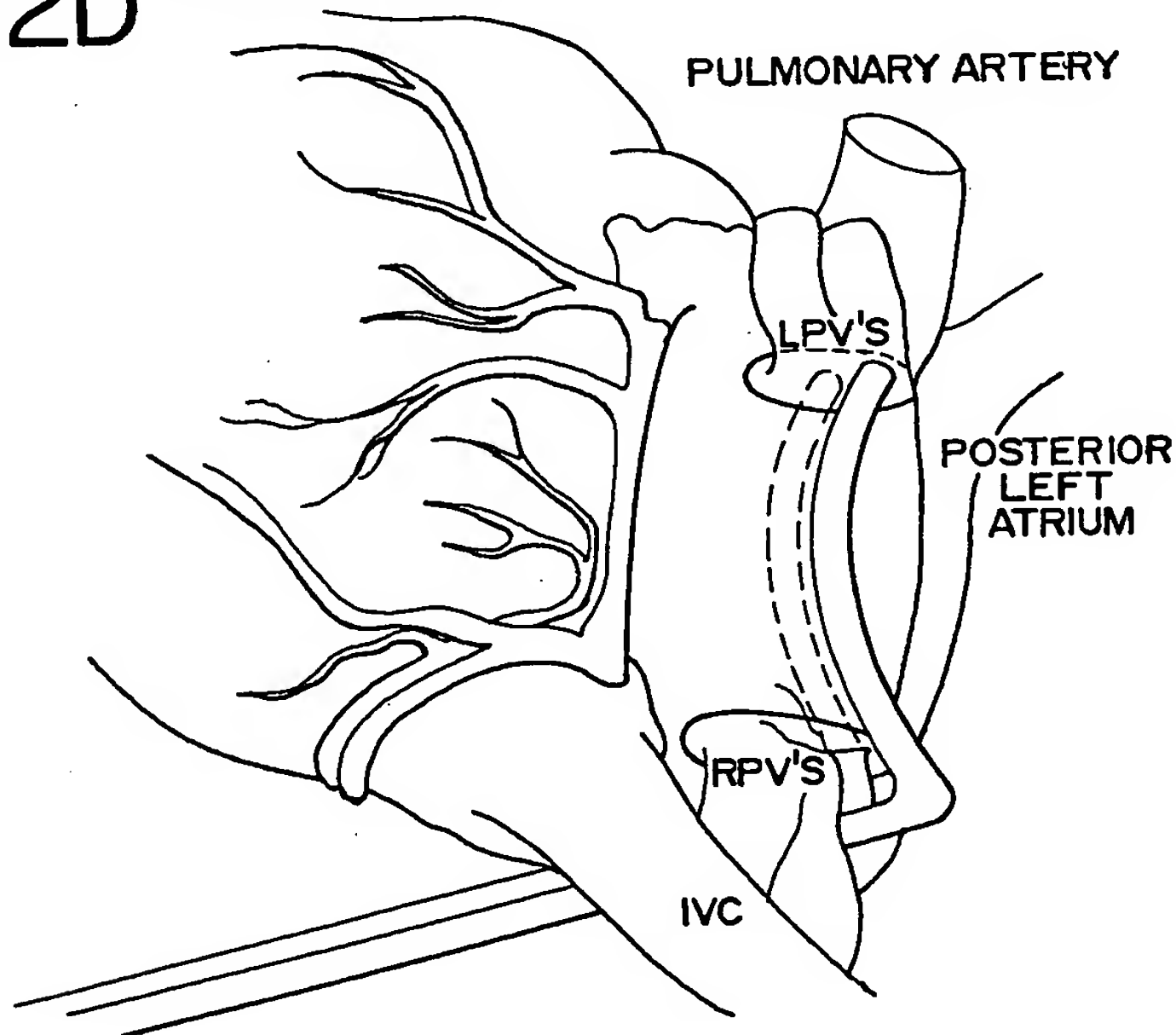

FIG.52E

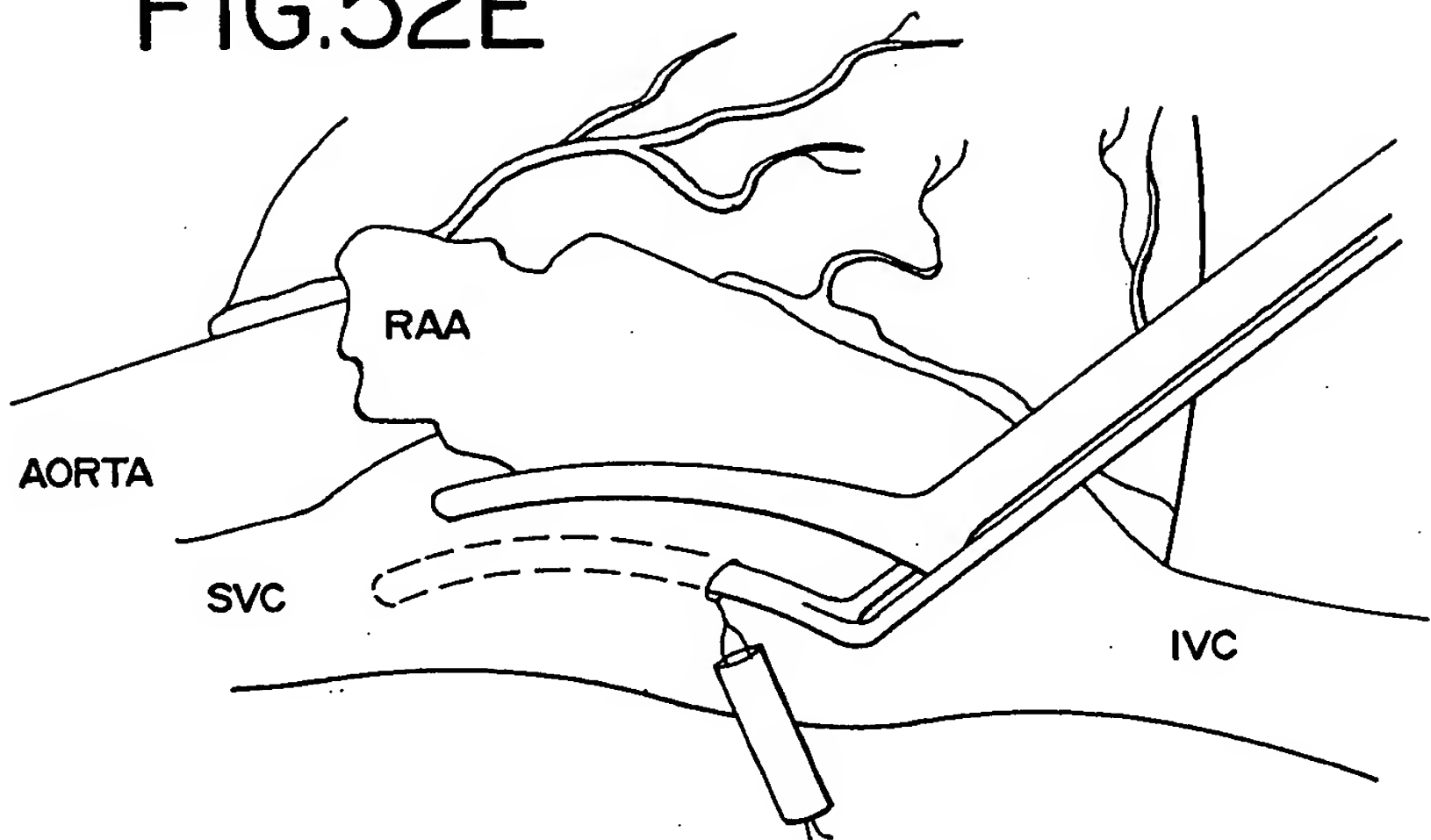

FIG.52F

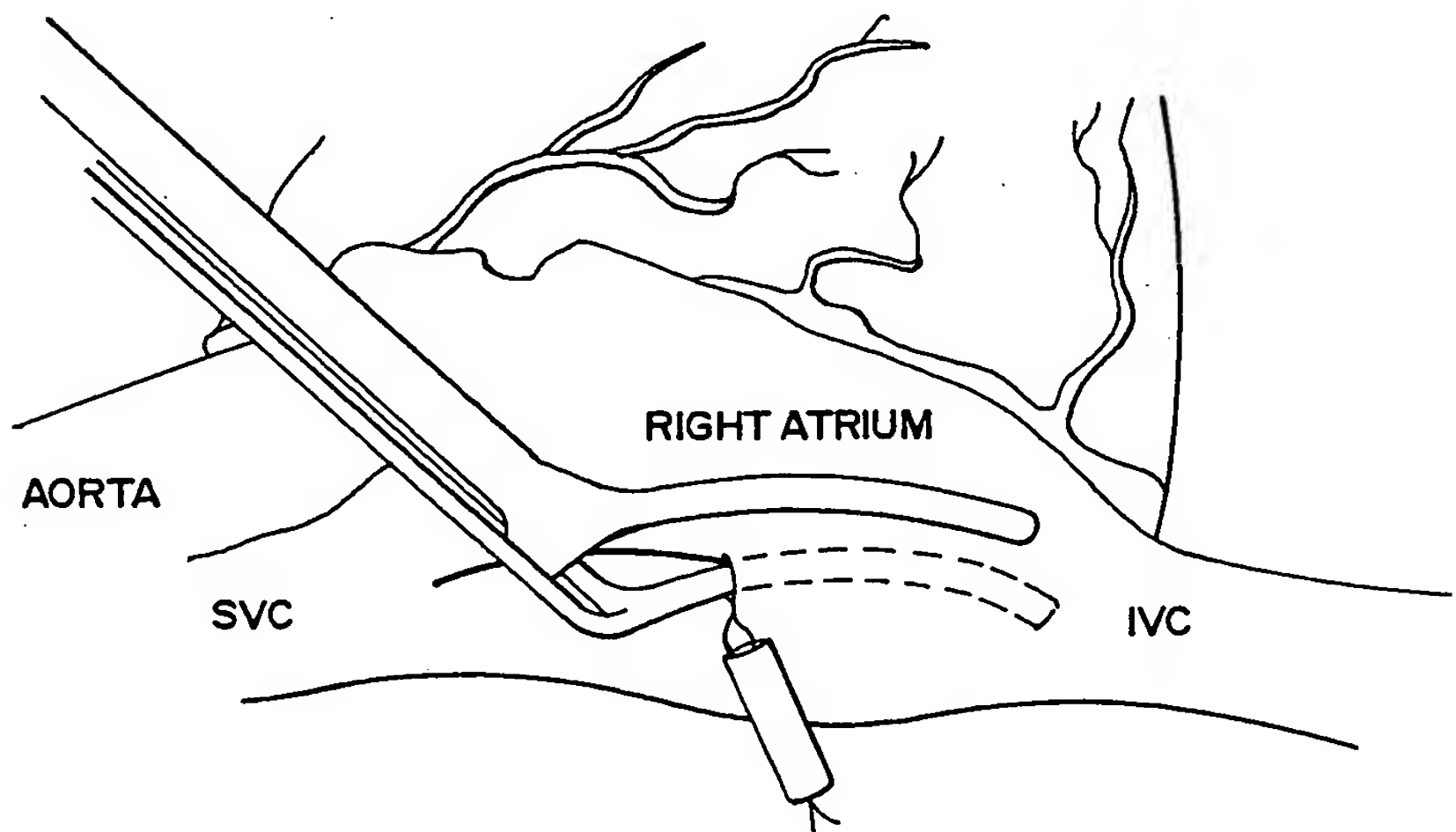

FIG.52G

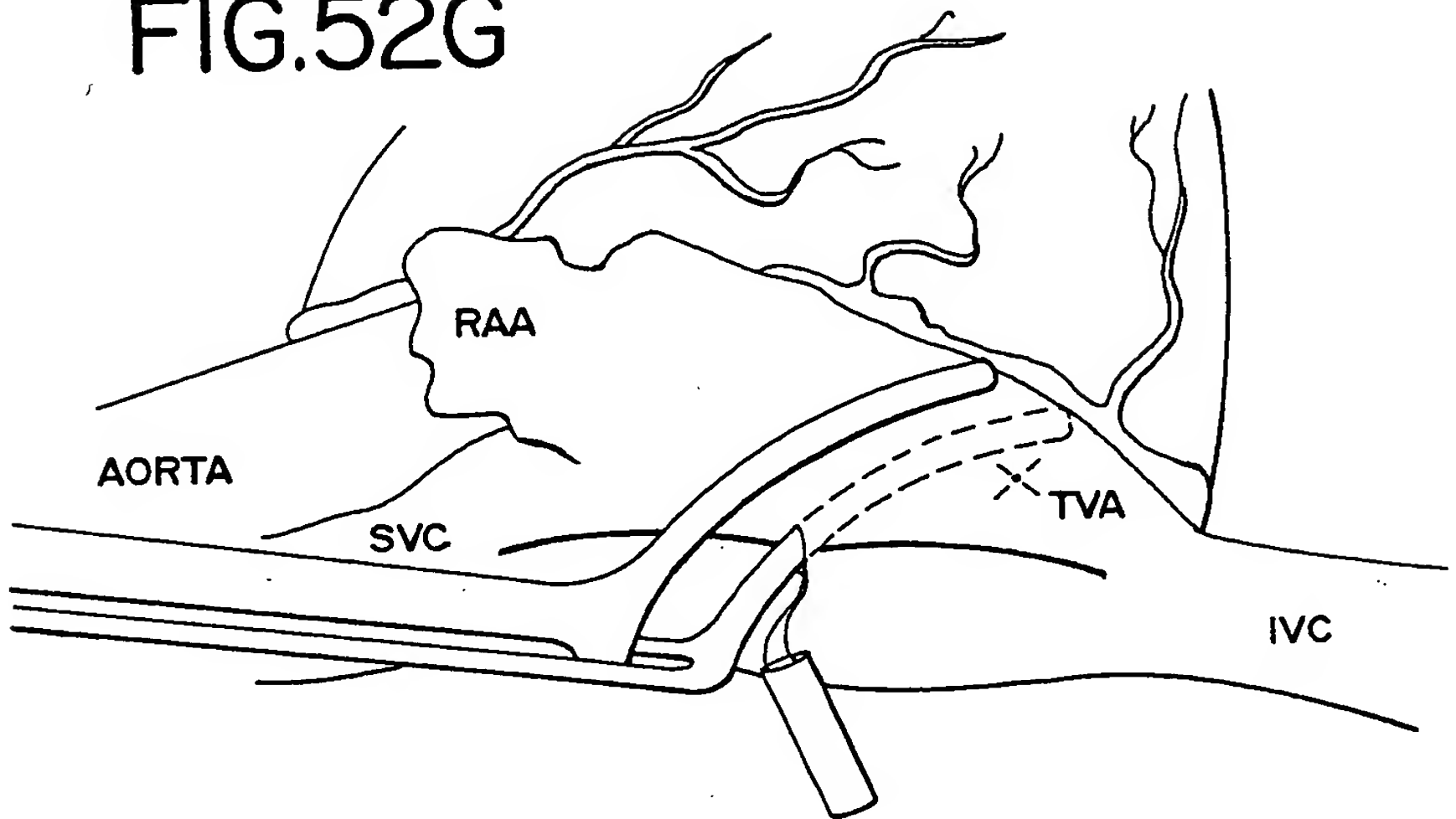

FIG.52H



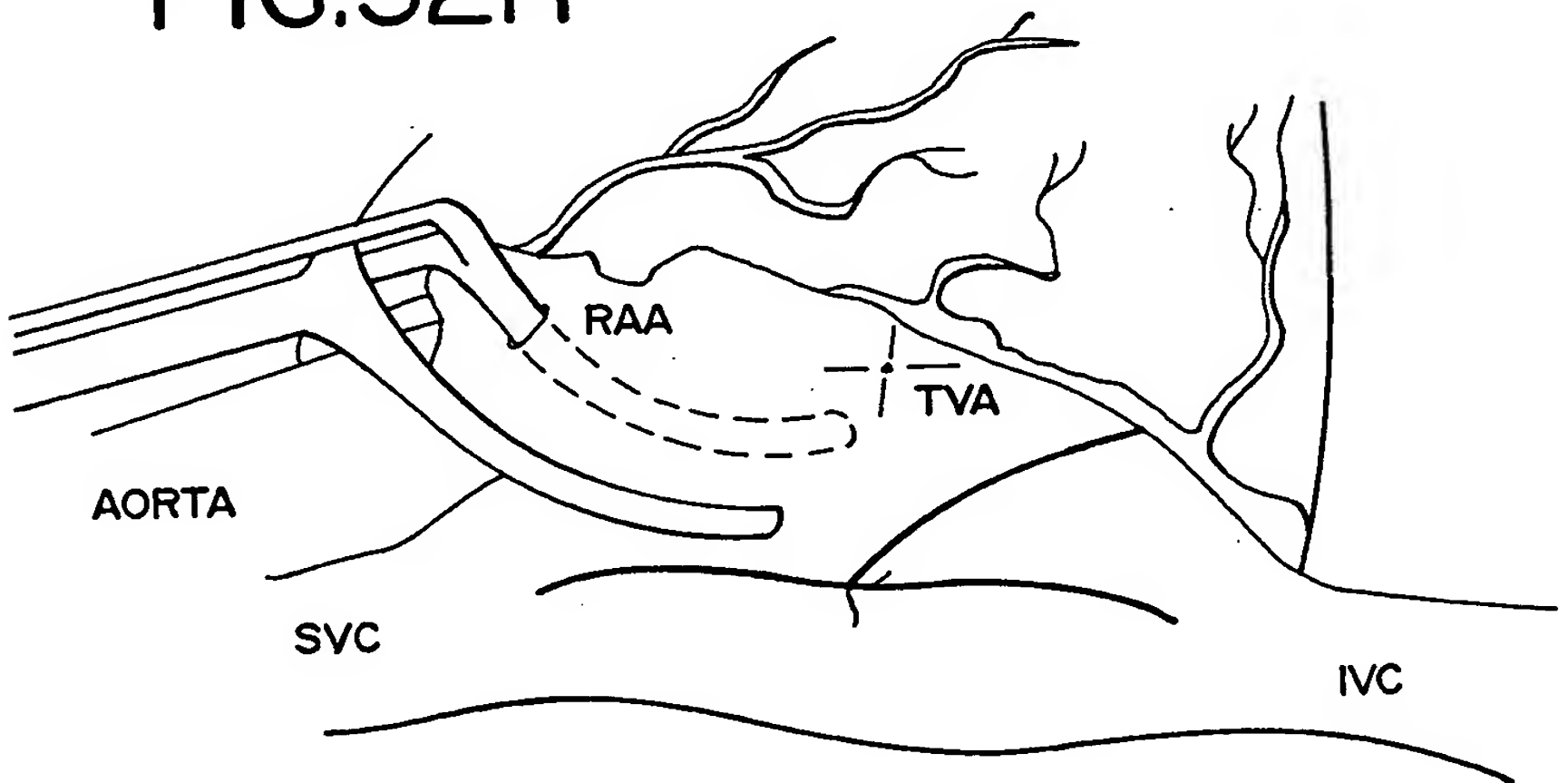

10015862.121201

FIG.52I

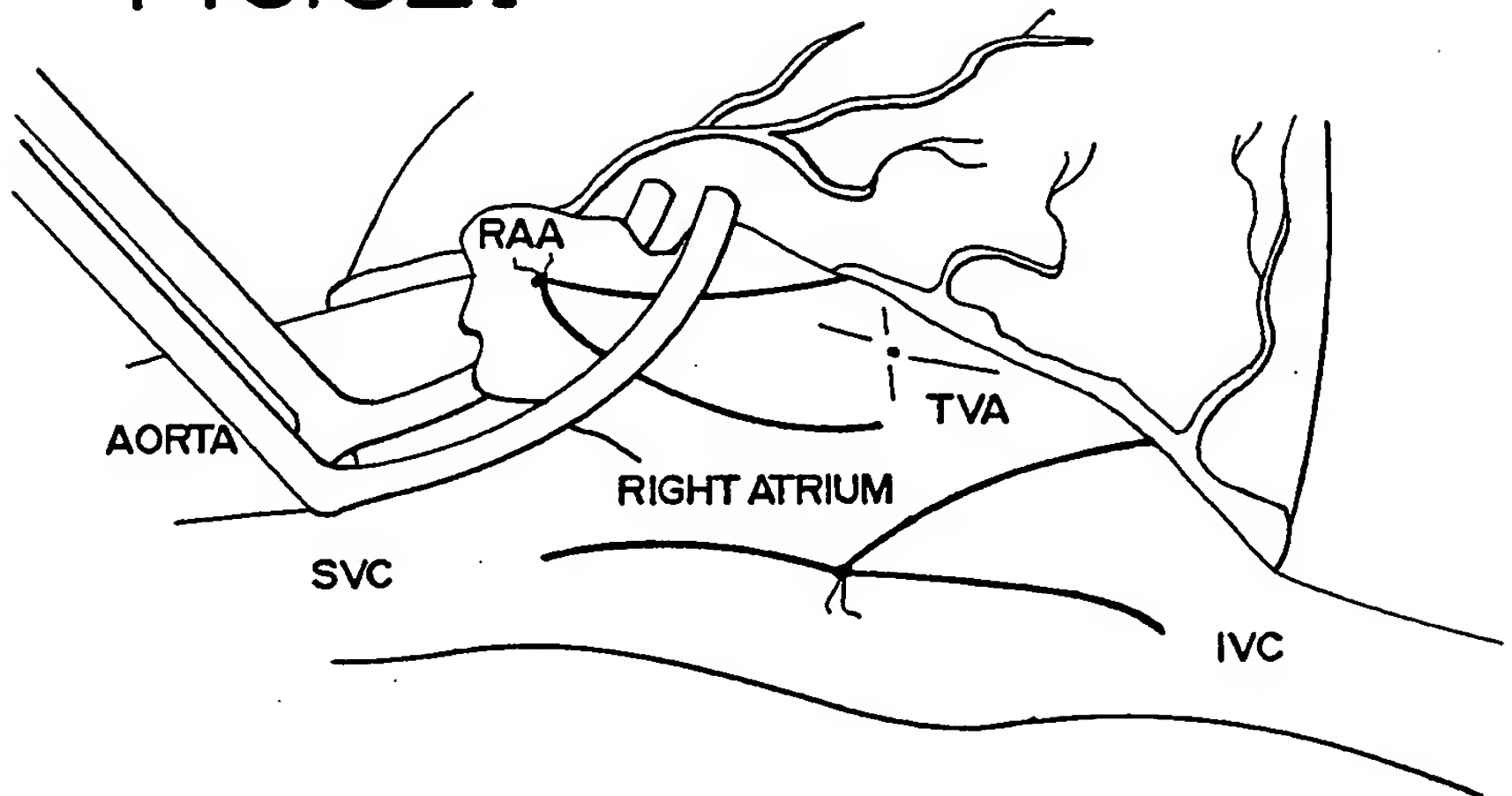

FIG.52J

PULMONARY ARTERY

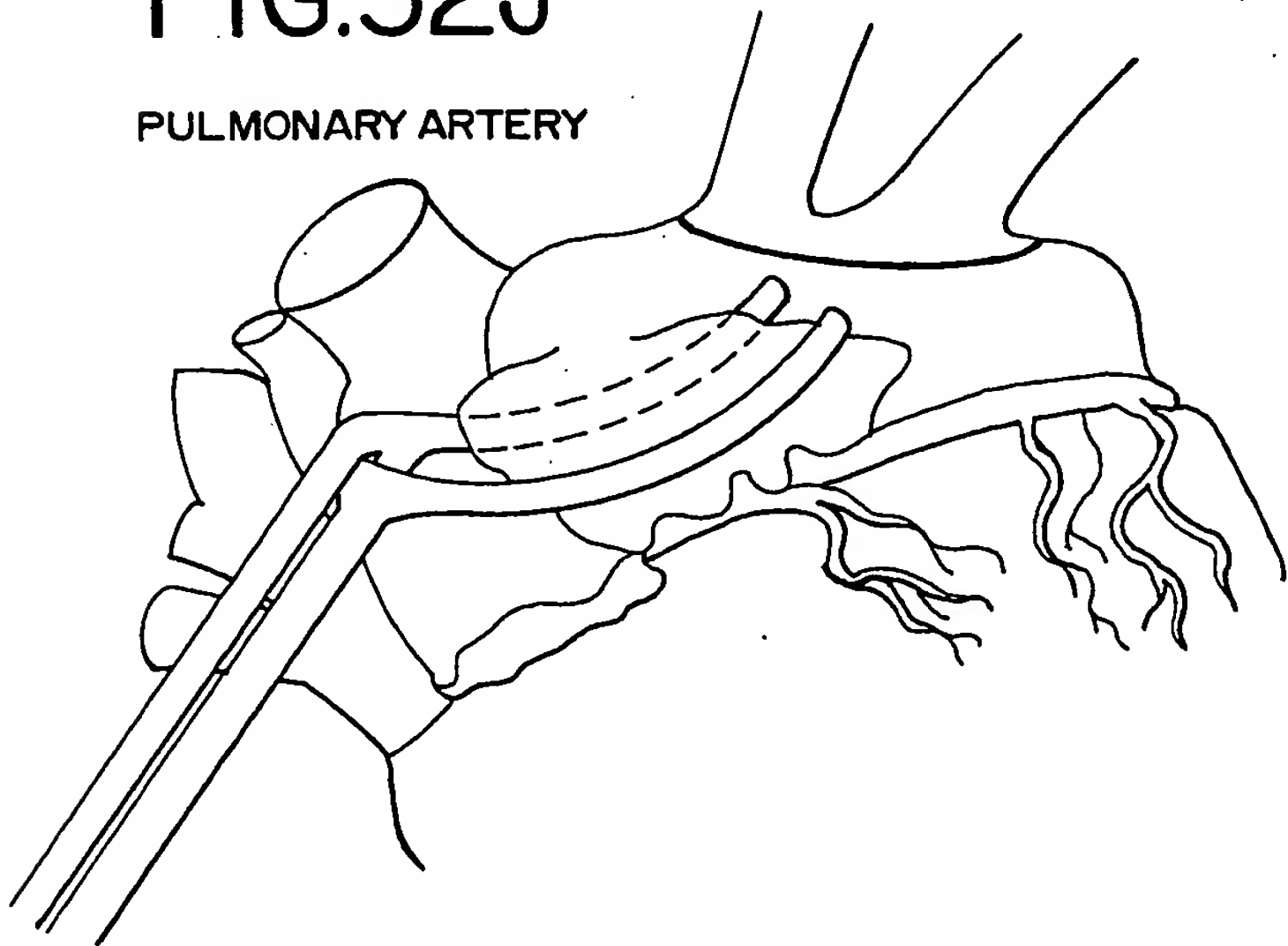

FIG.52K



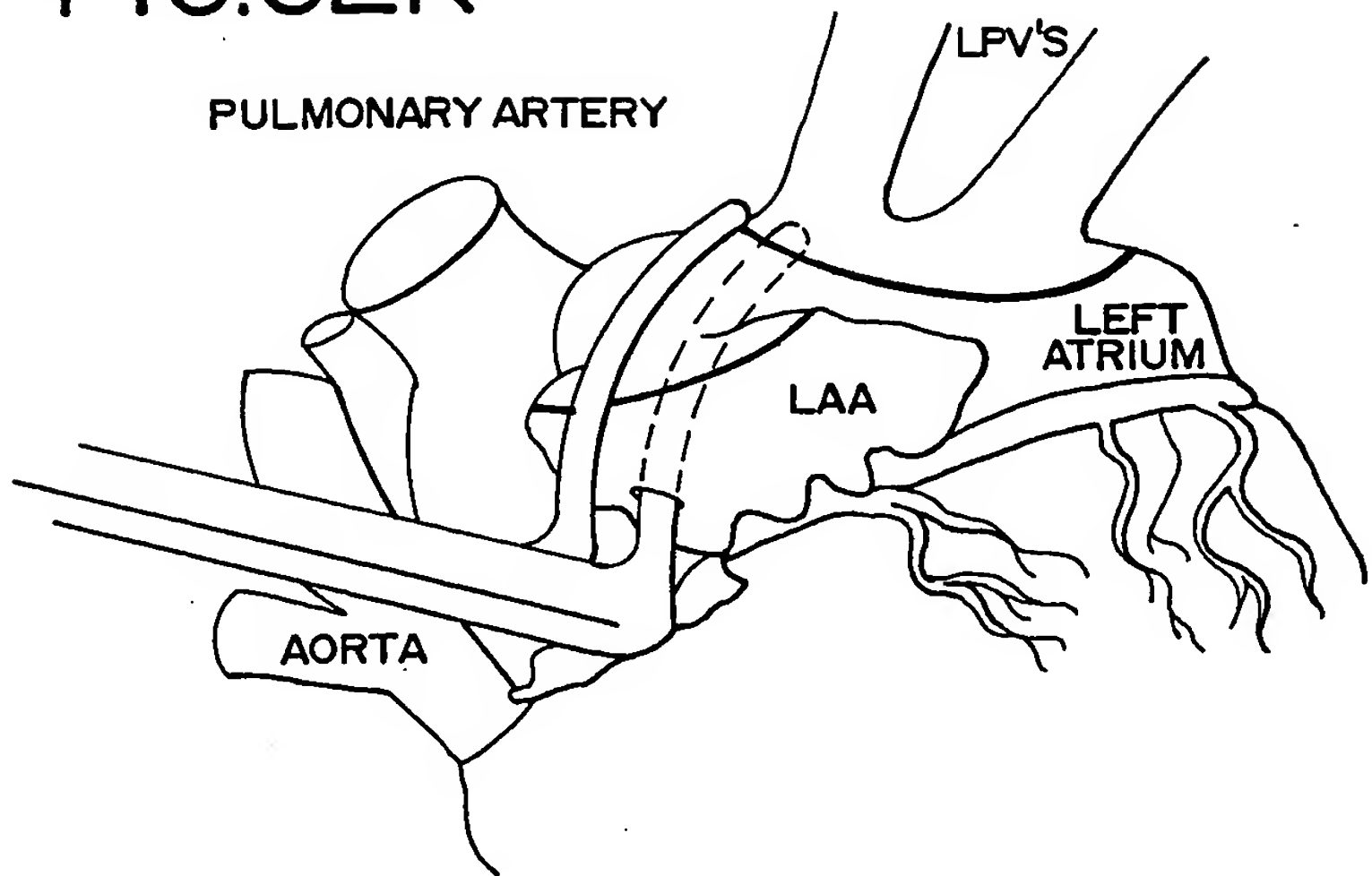

10015862 121201

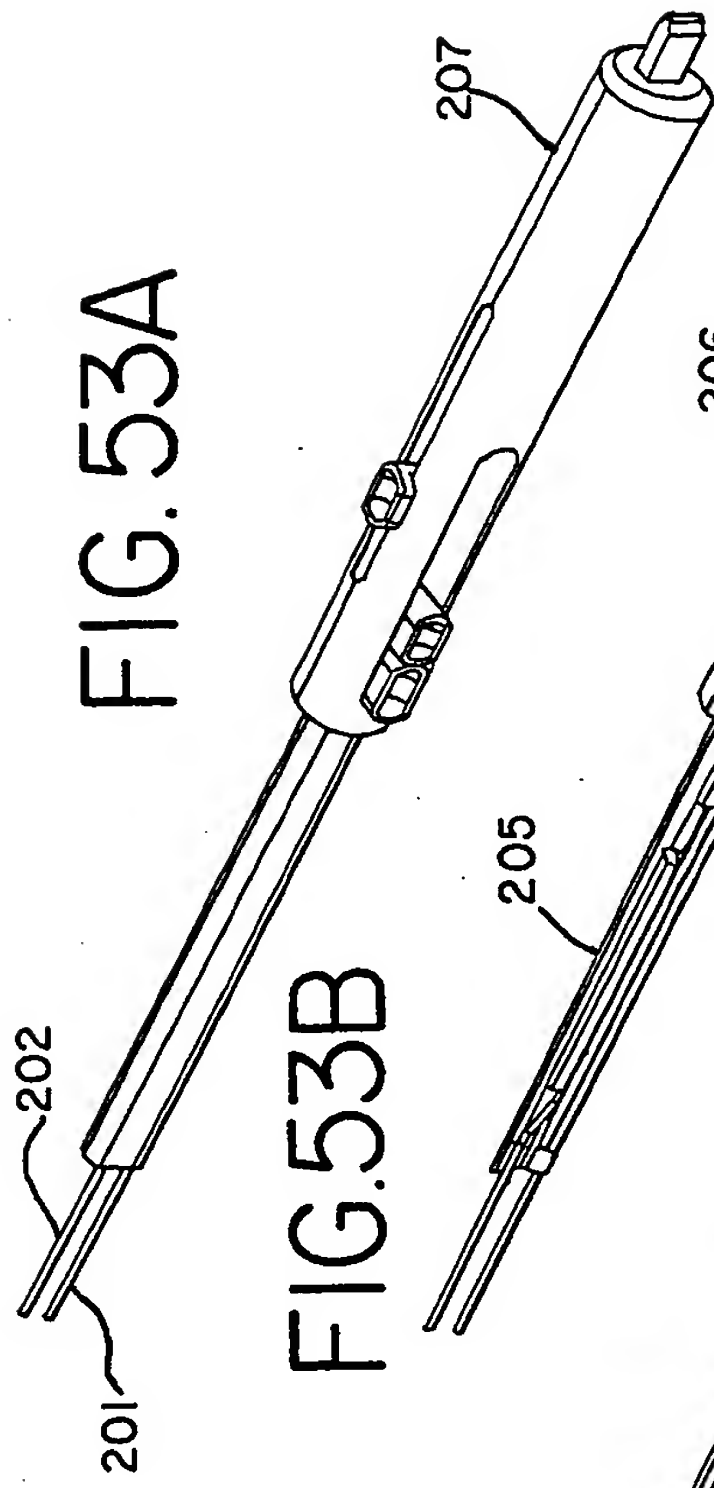

FIG. 53B

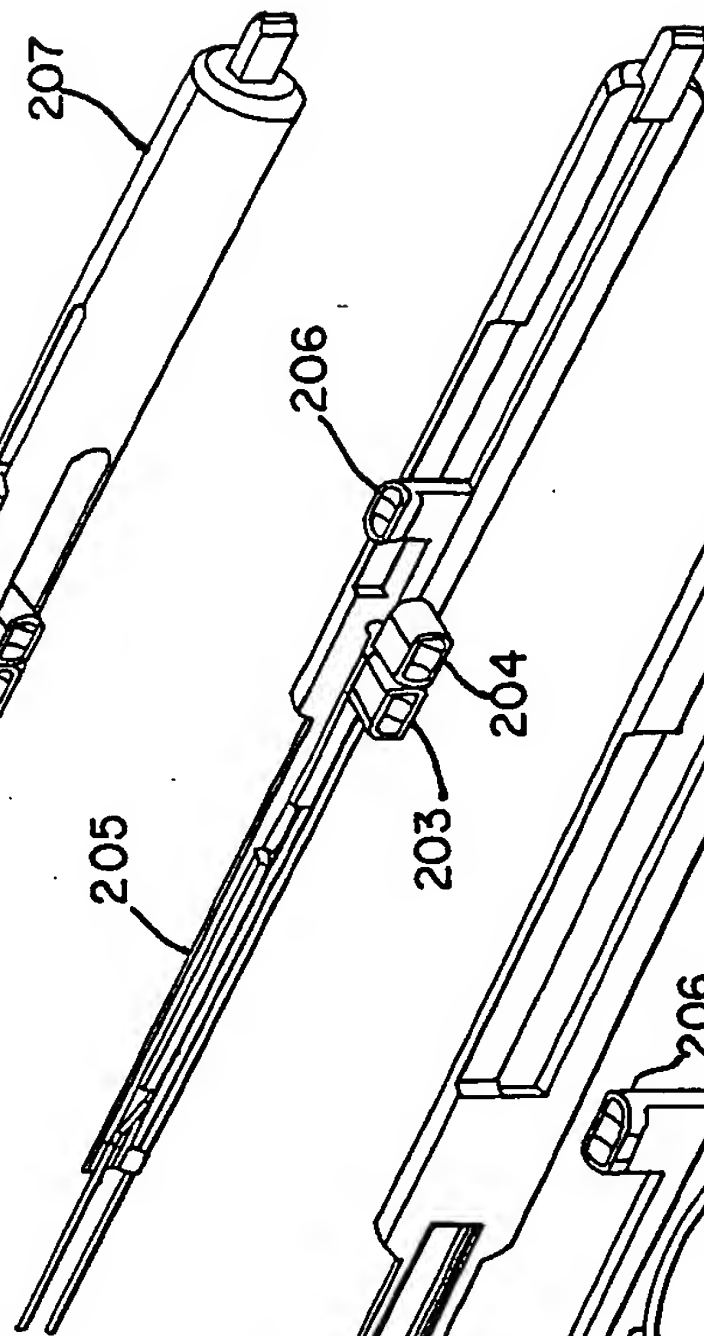

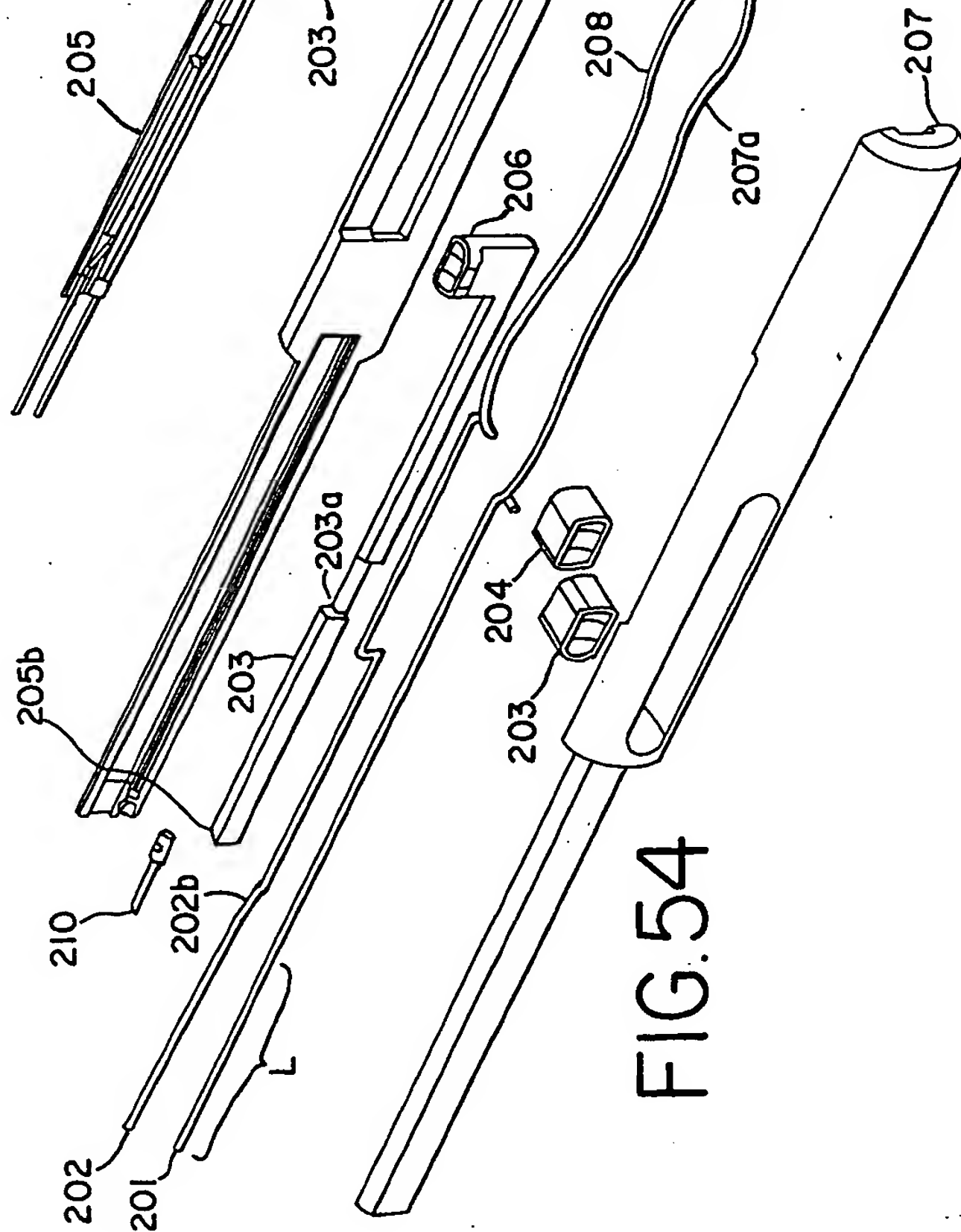

FIG. 54

FIG. 55

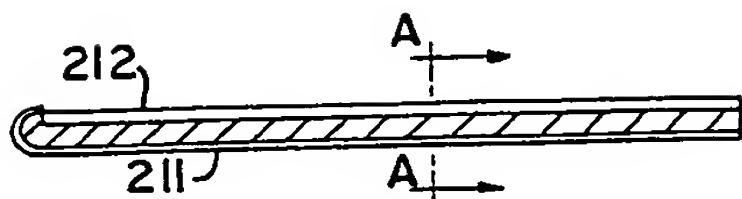

FIG. 56

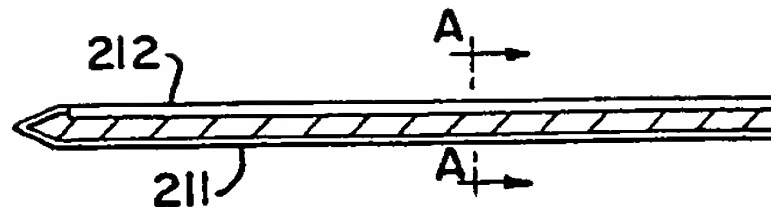

FIG. 57

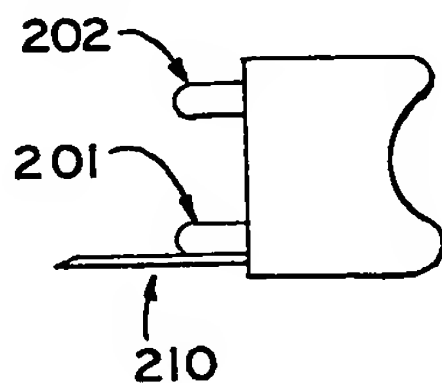

FIG. 58A

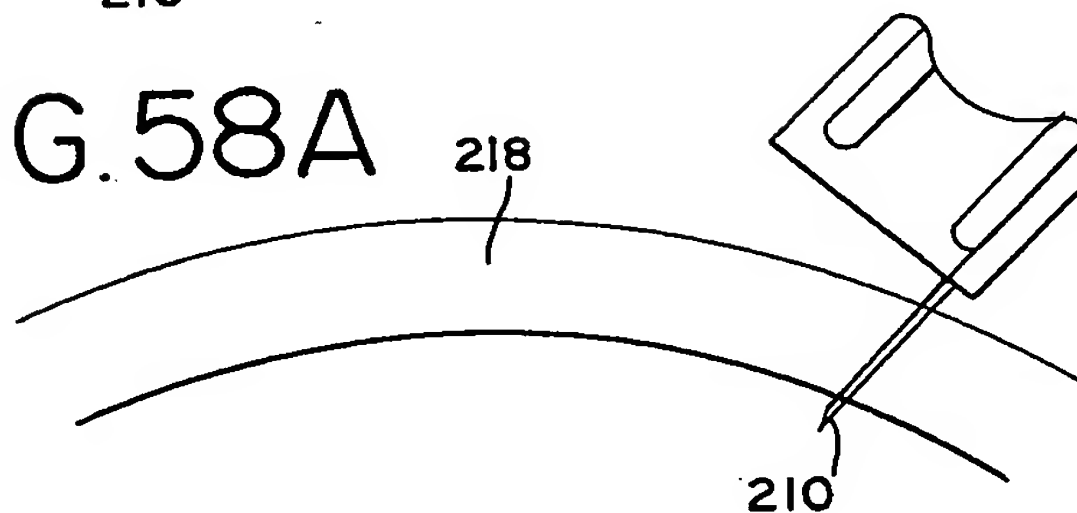

FIG. 58B

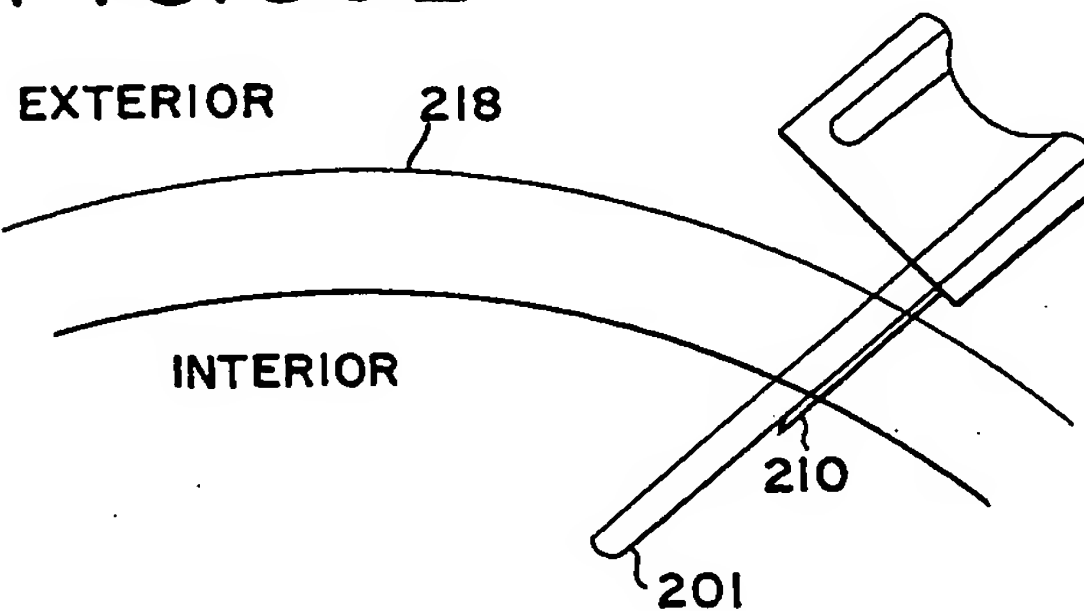

FIG. 58C

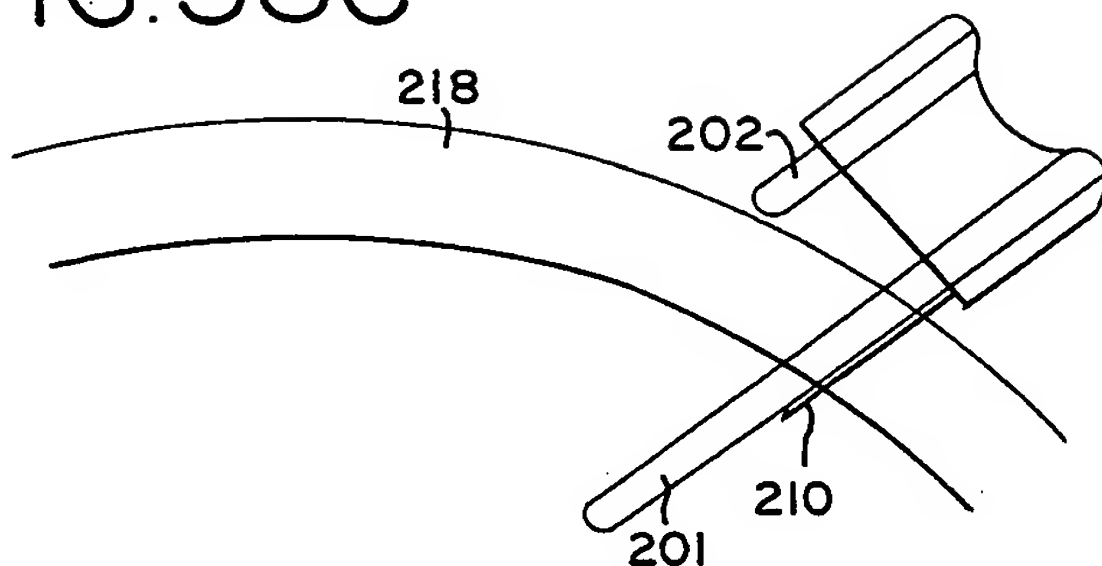

FIG. 58D

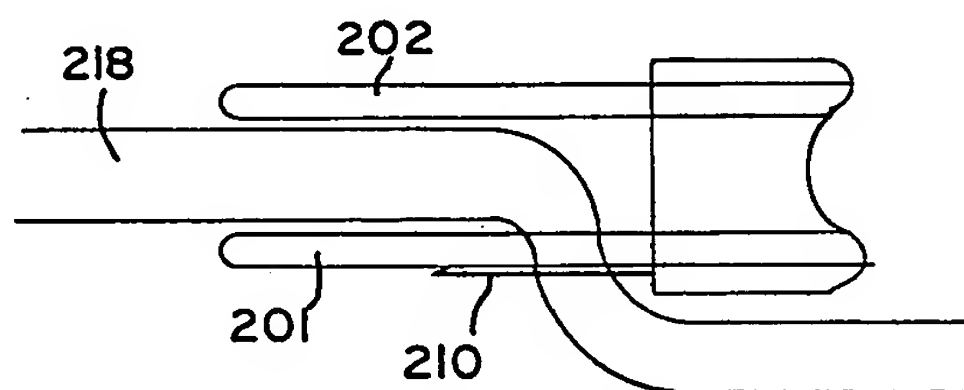

FIG. 58E

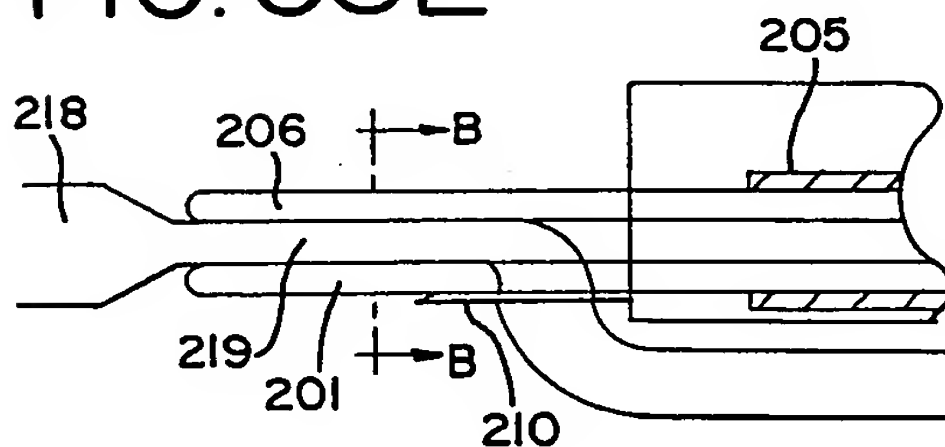

FIG. 58F

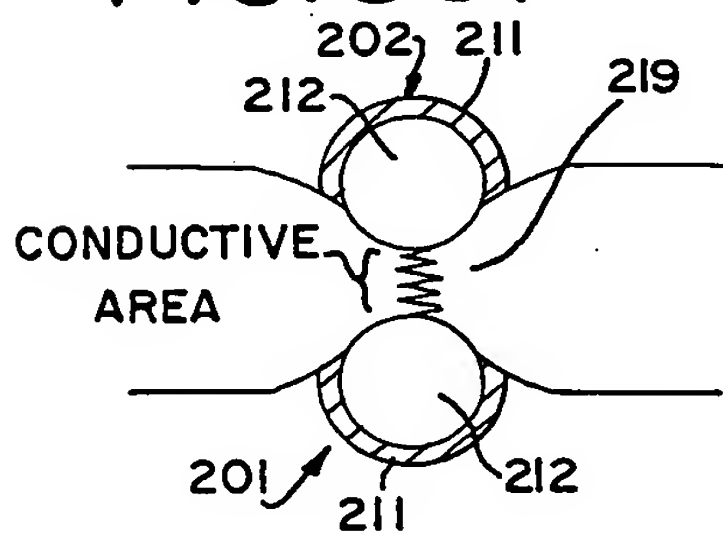

FIG. 58G

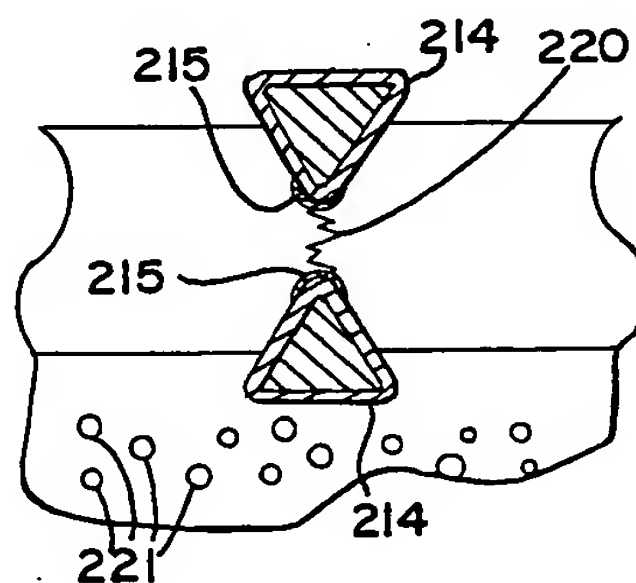

FIG. 59

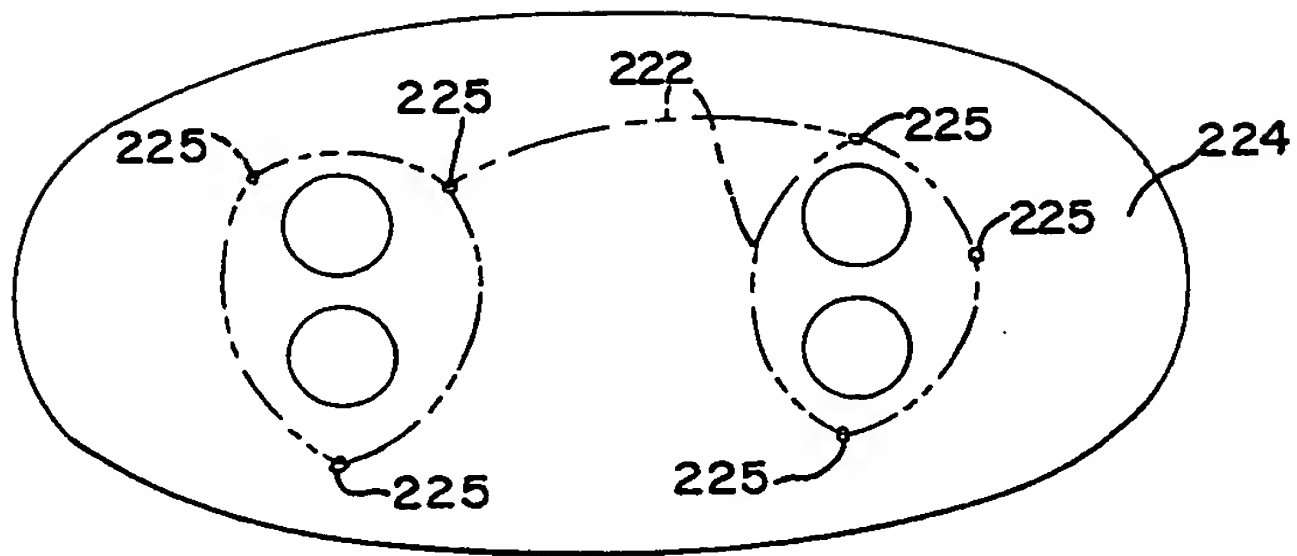

FIG. 60A

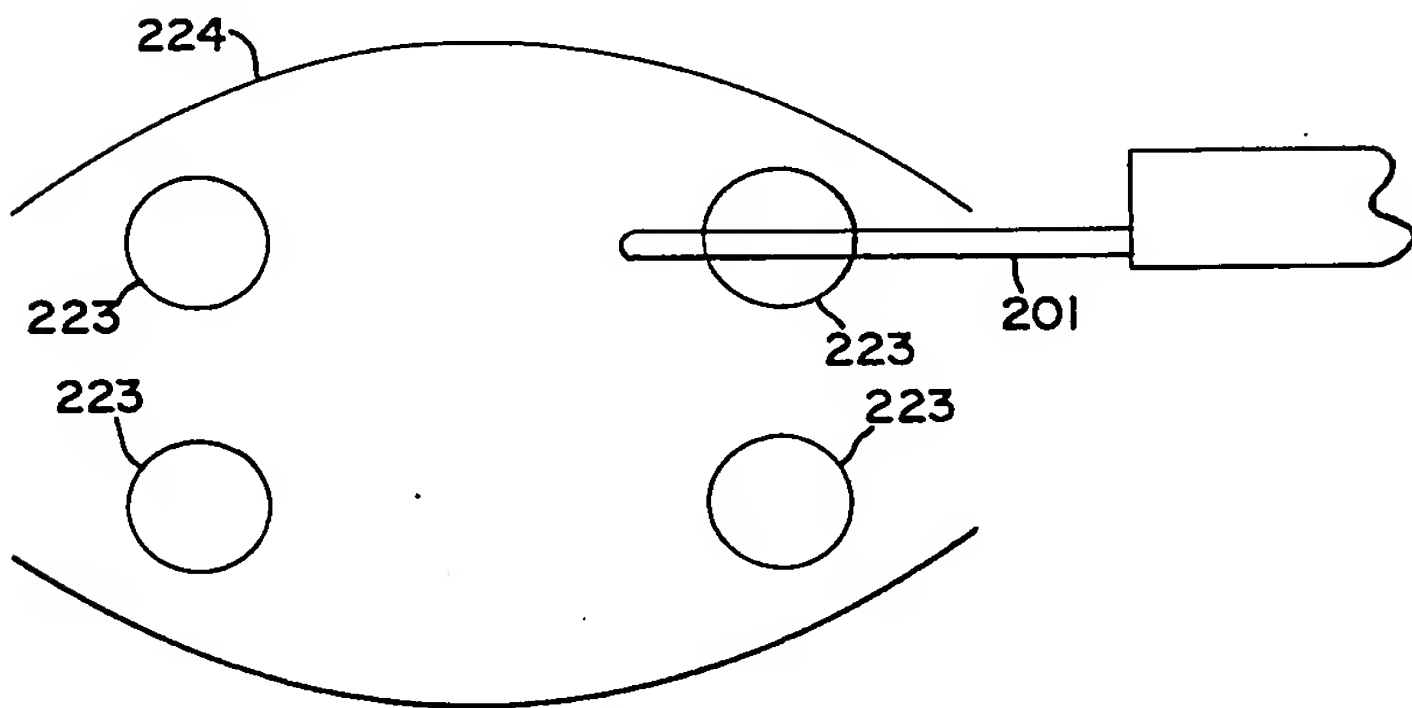

FIG. 59

FIG. 60B

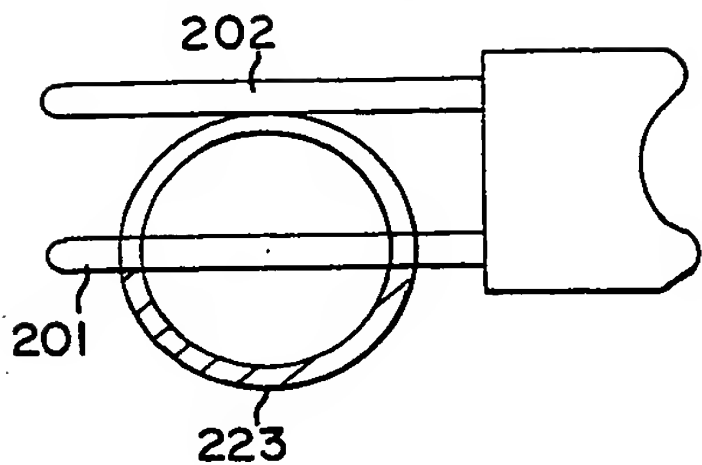

FIG. 60C

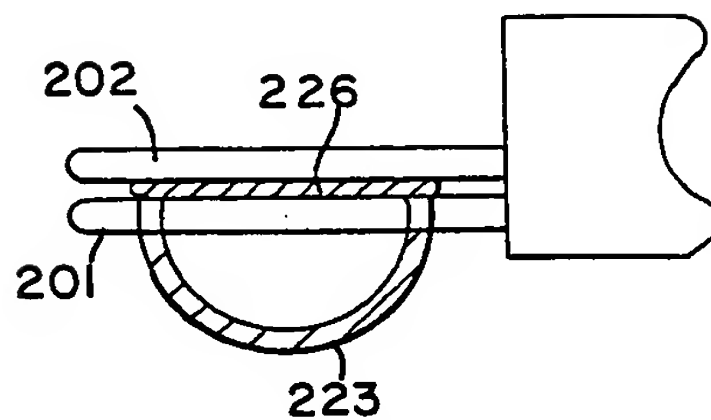

FIG. 60D

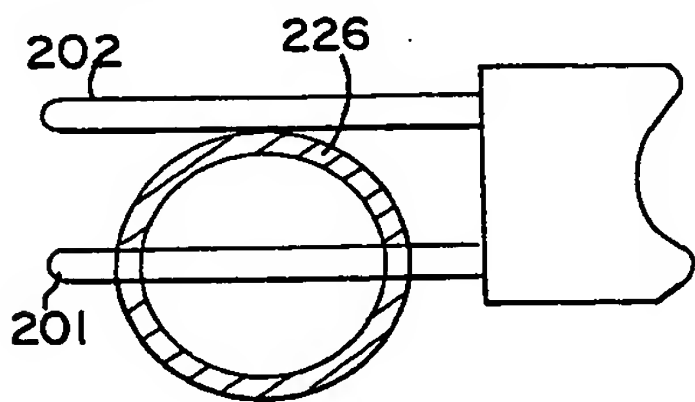

FIG. 60E

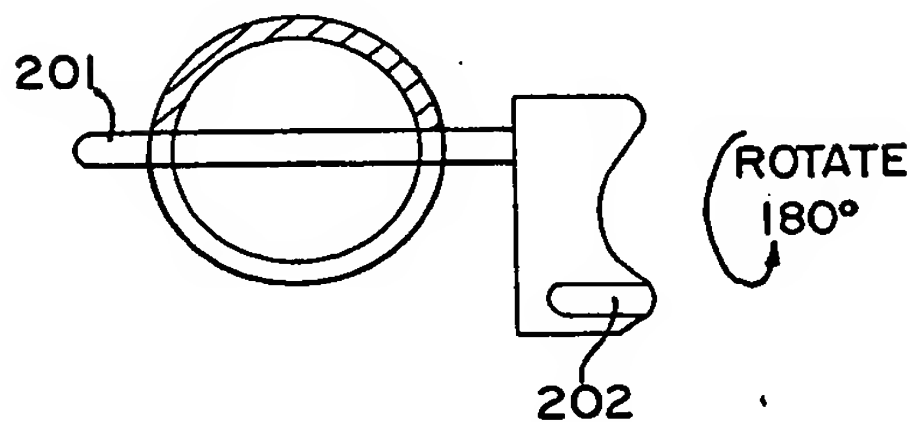

FIG. 60F

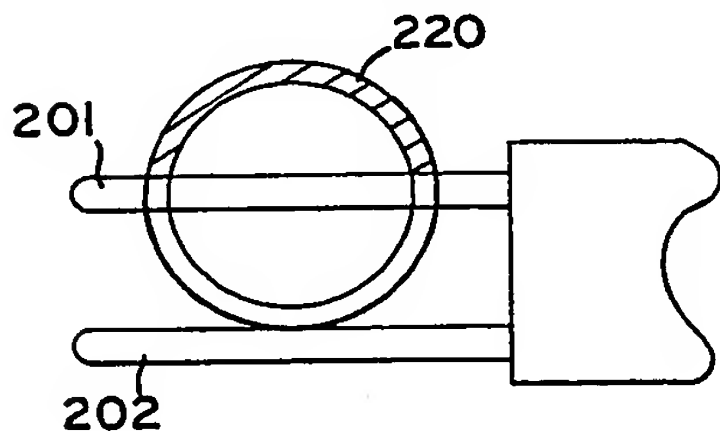

FIG. 60G

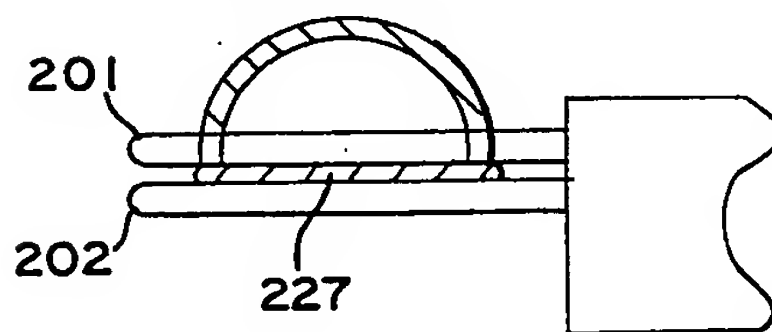

FIG. 60H

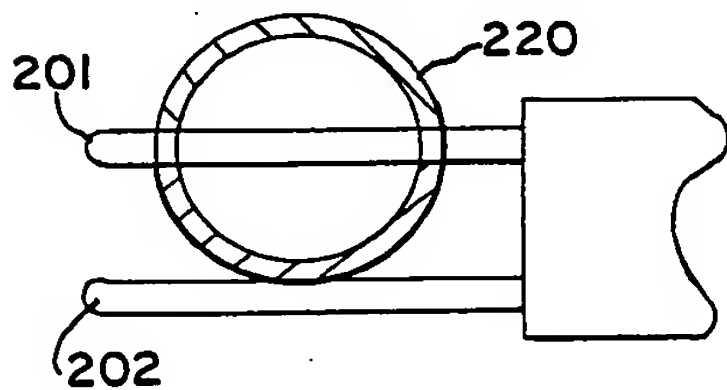

FIG. 60I



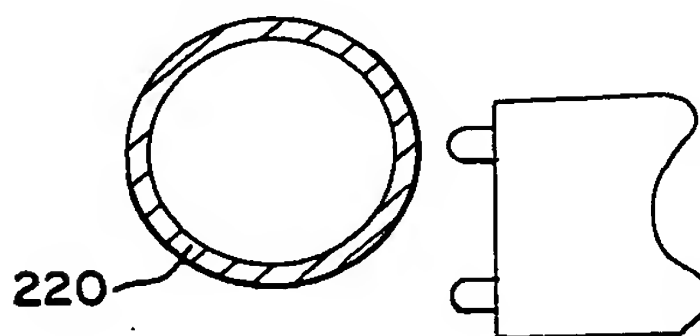

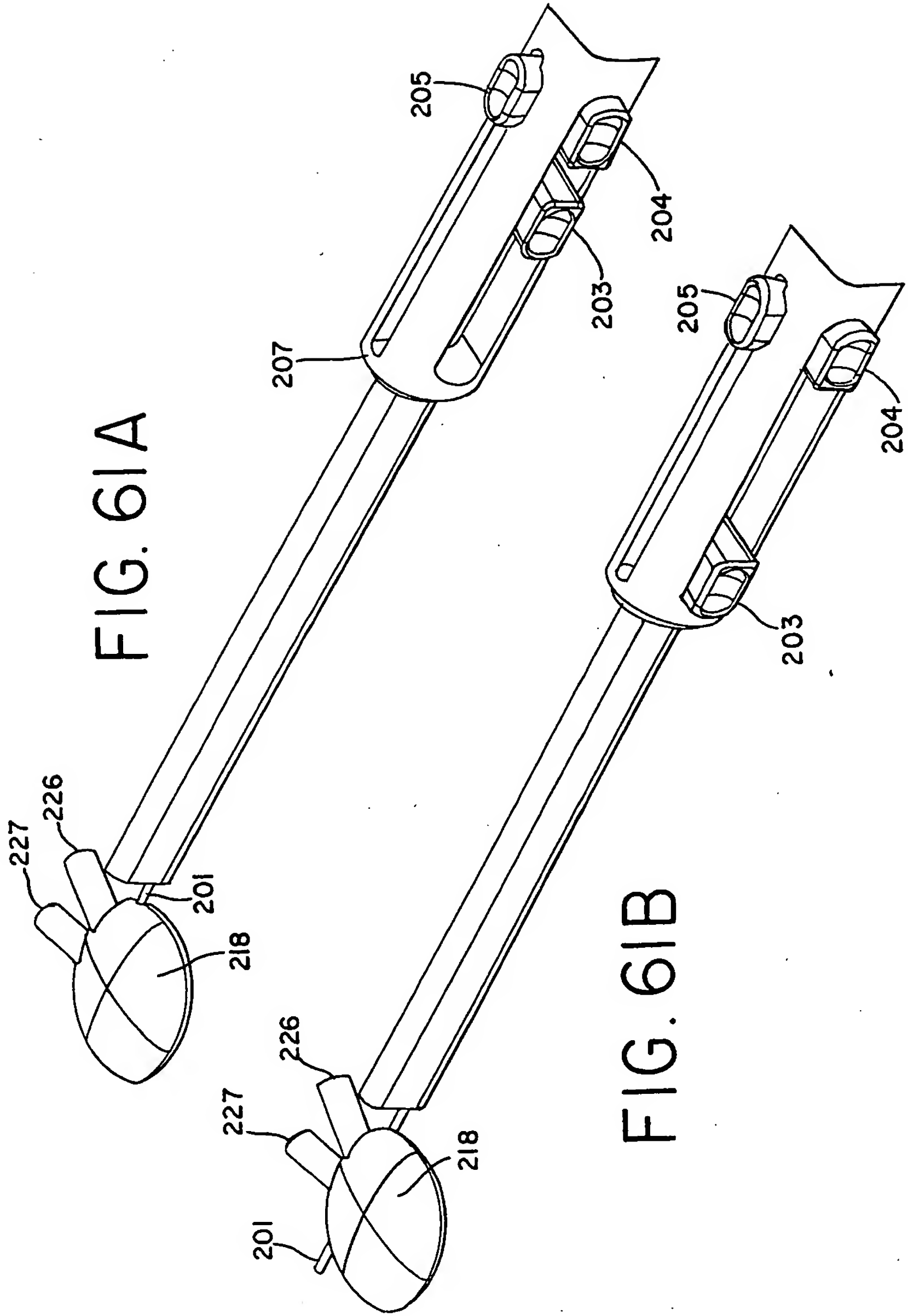

FIG. 6B

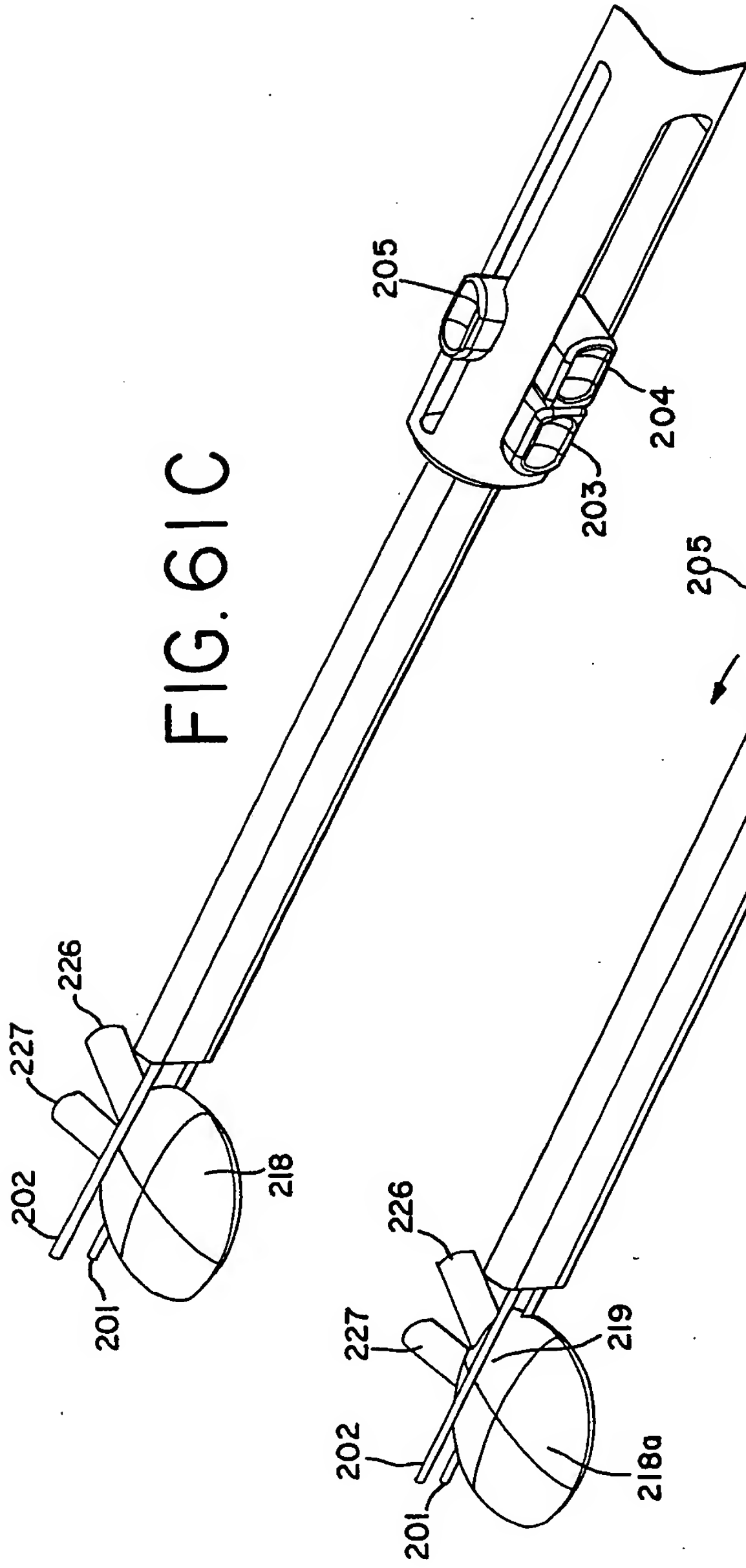

FIG. 61D



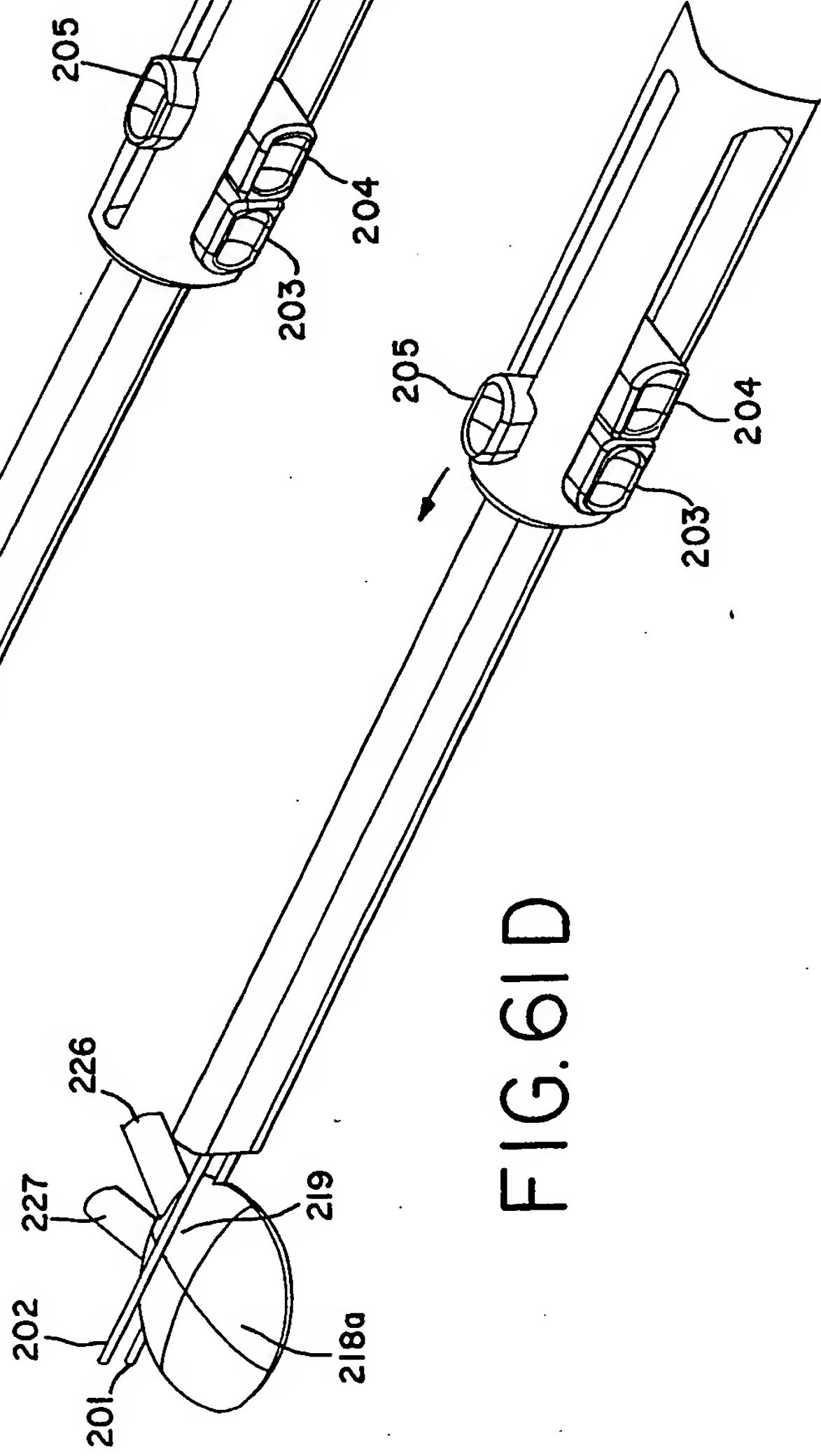

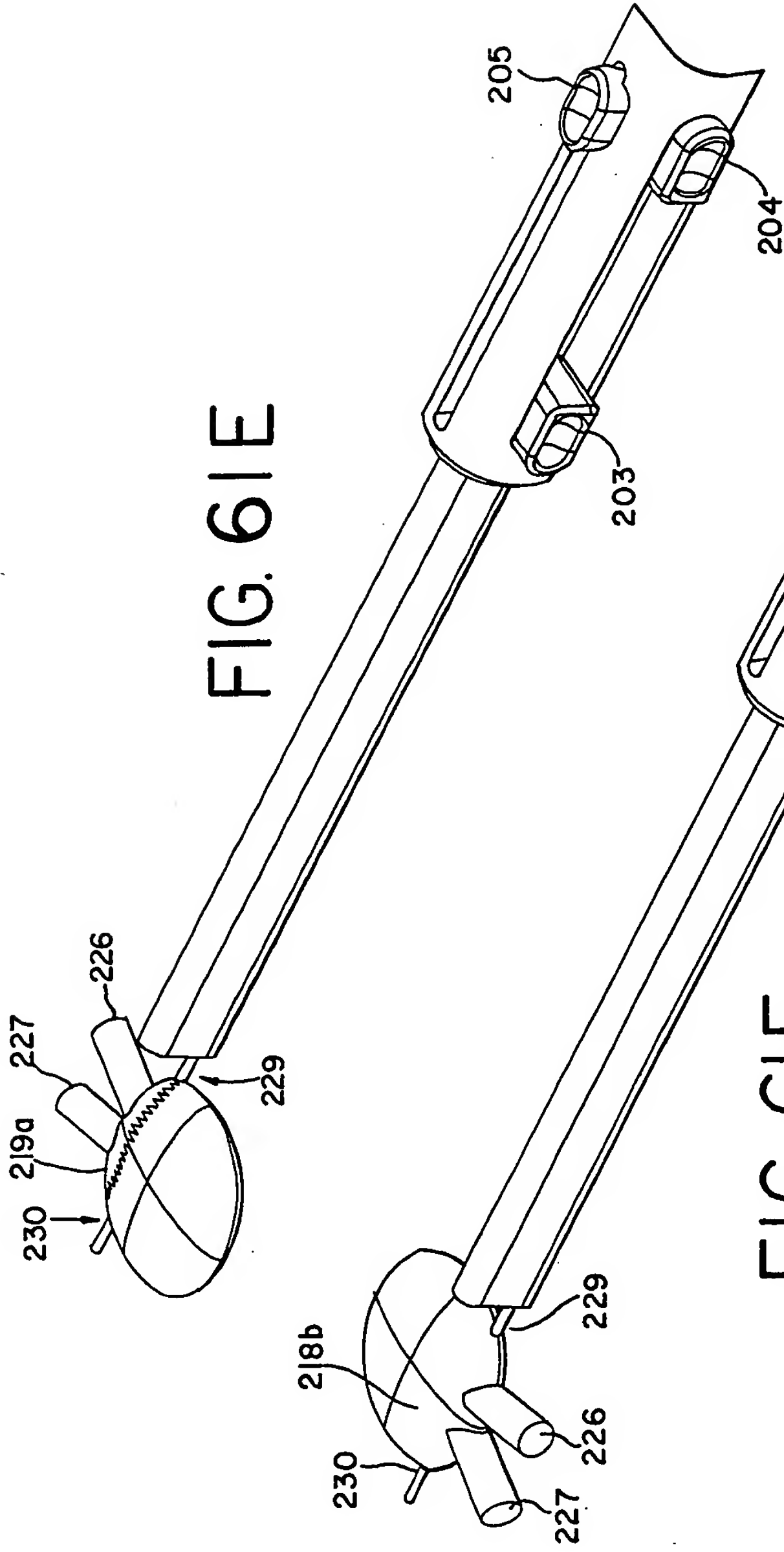

FIG. 61E

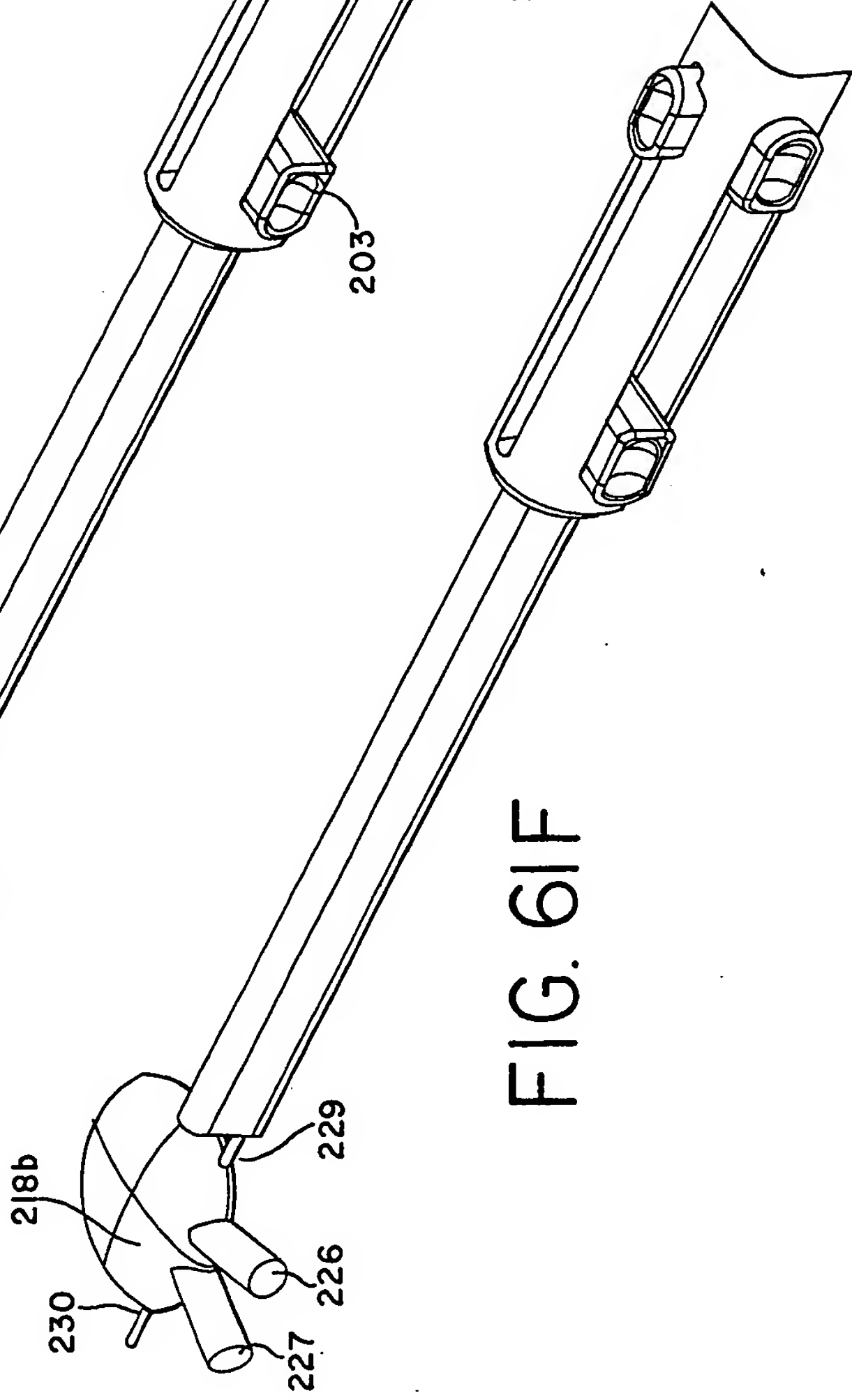

FIG. 61F



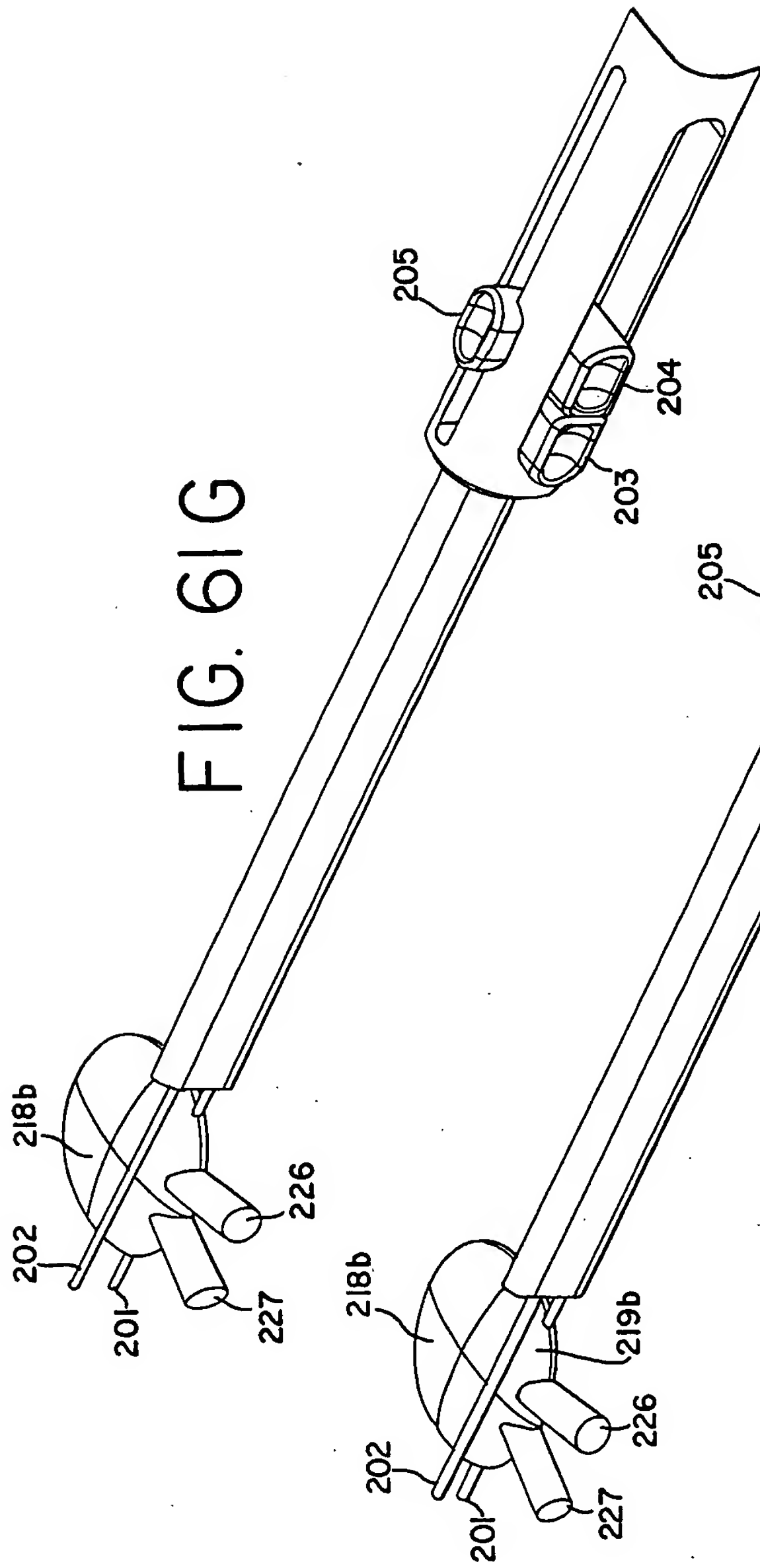

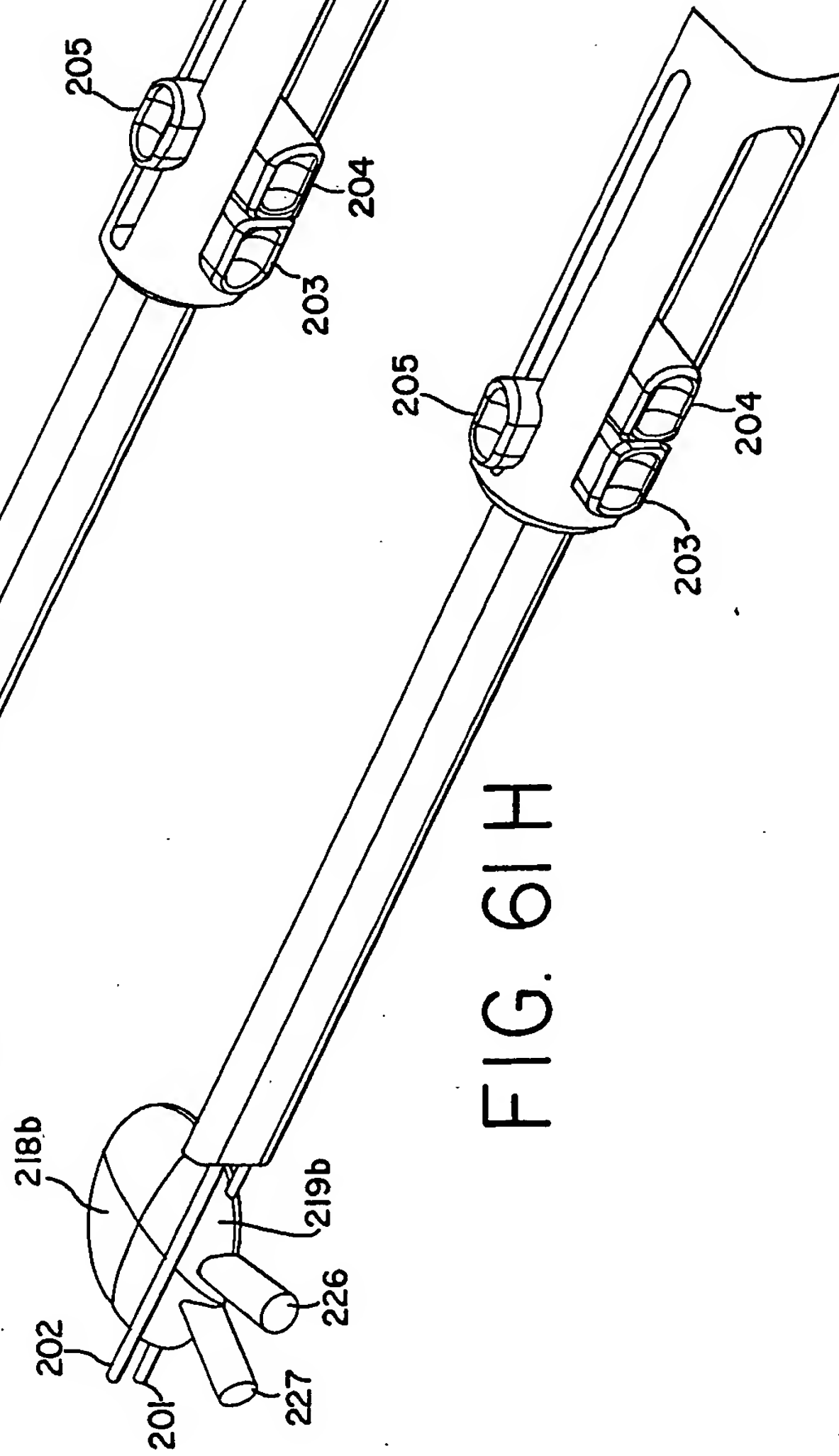

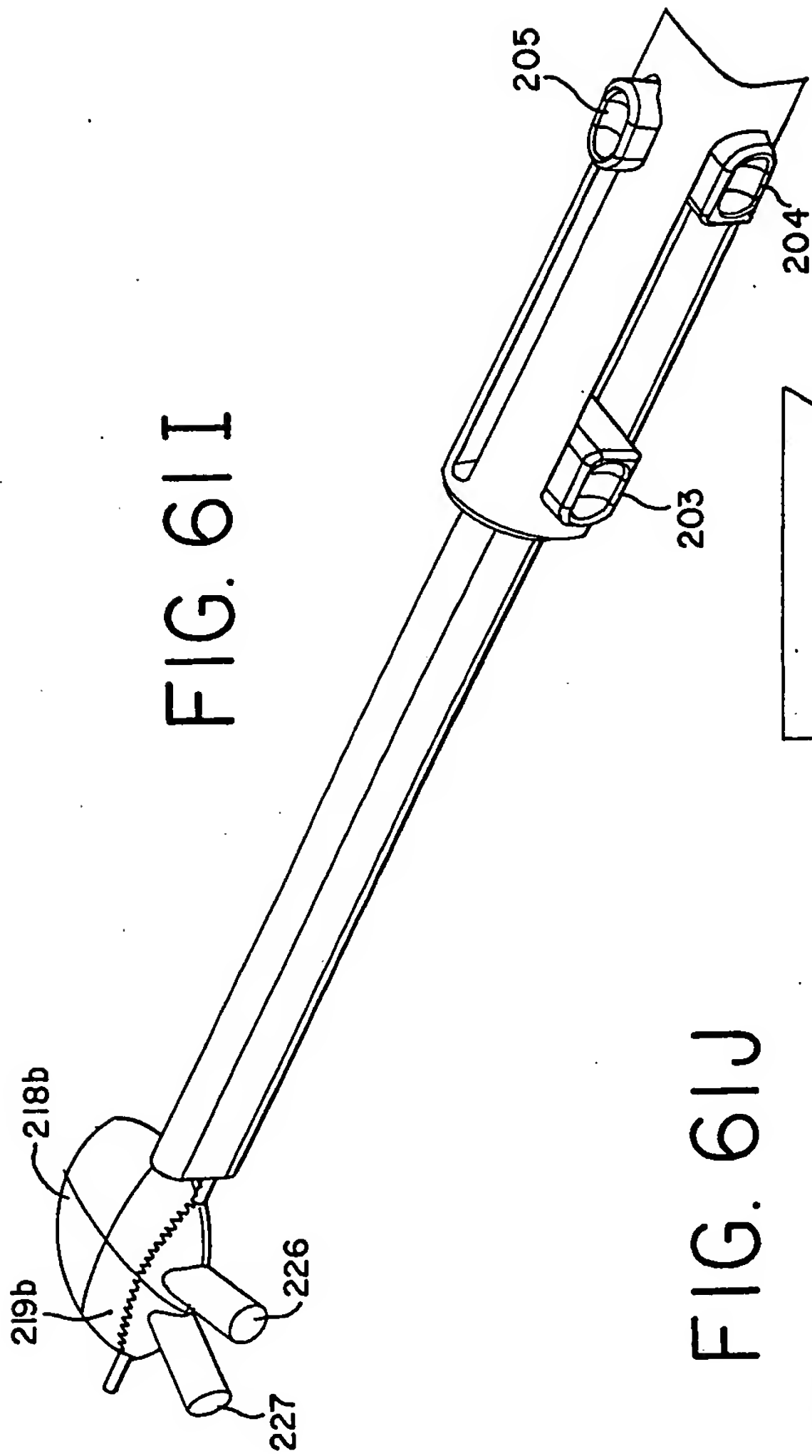

FIG. 61I

FIG. 61J

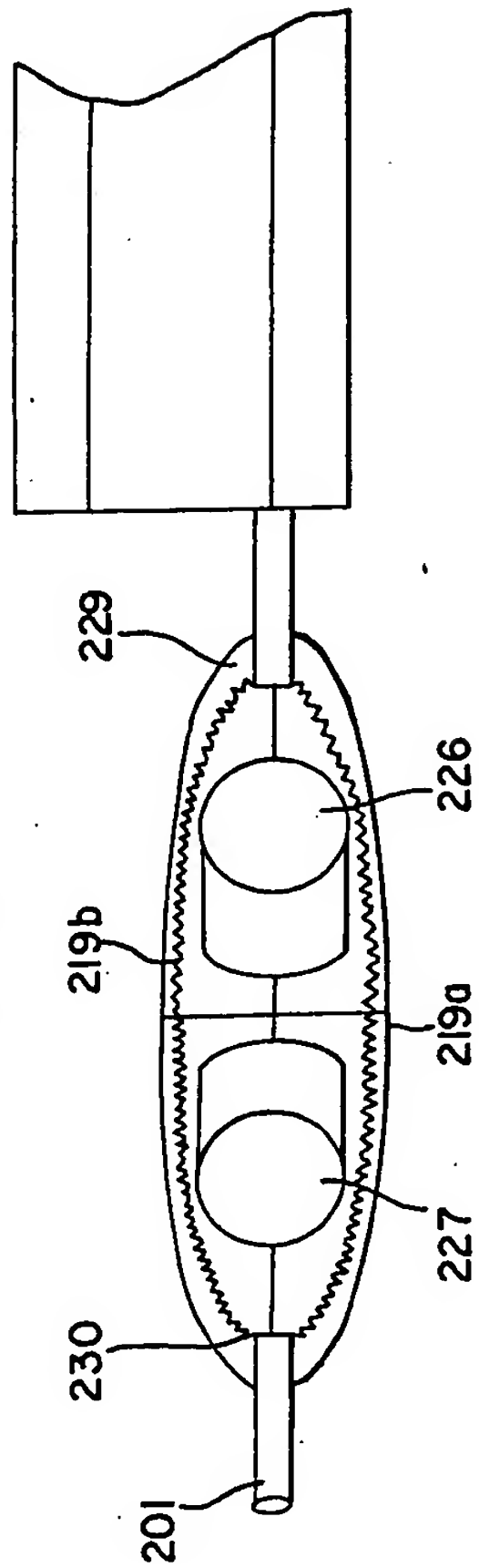

FIG.62A

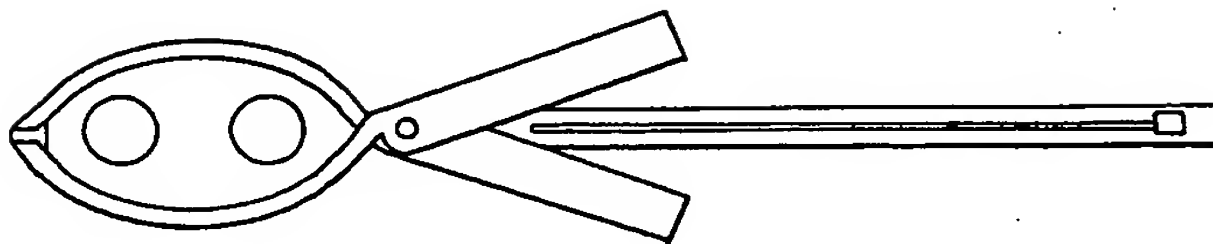

FIG.62B

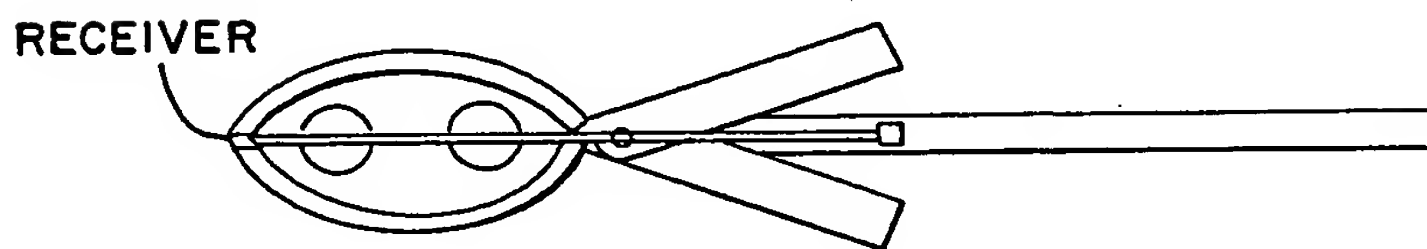

FIG.62C



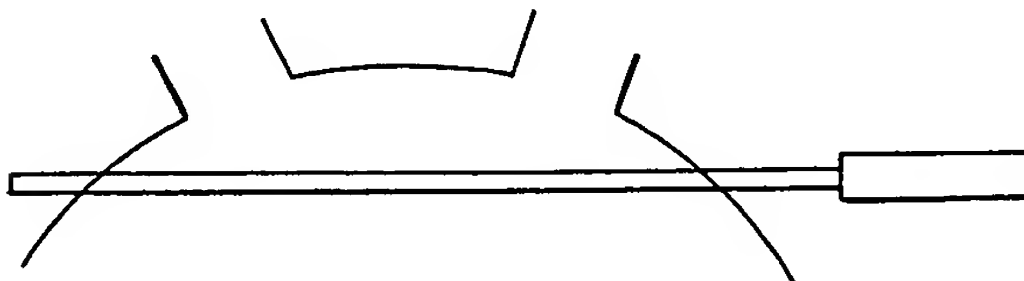

10015863 121201

FIG. 62D

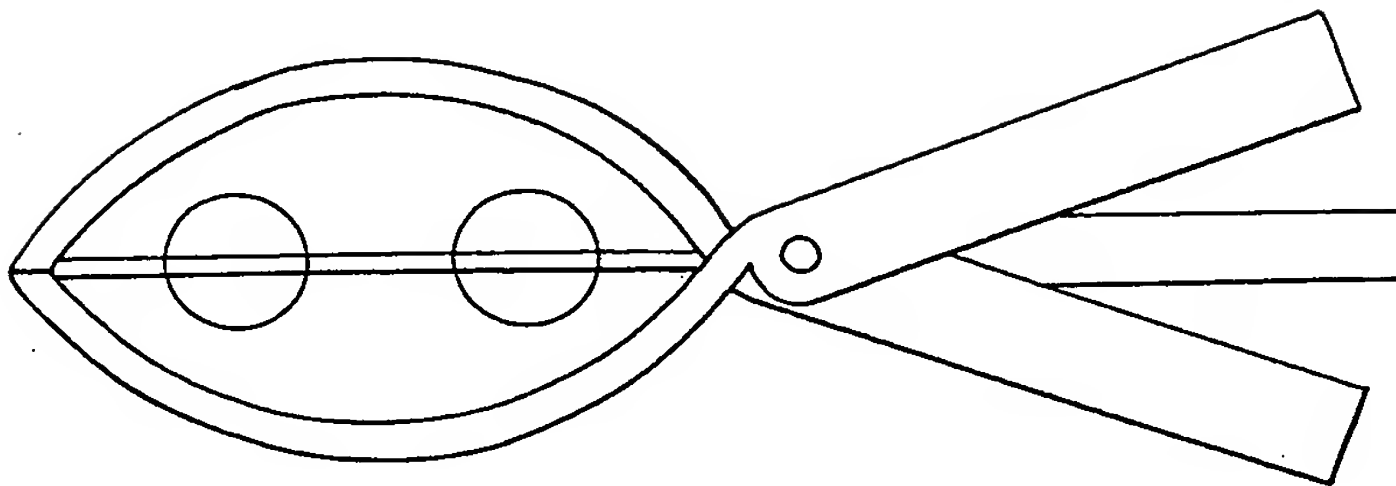

FIG. 62E

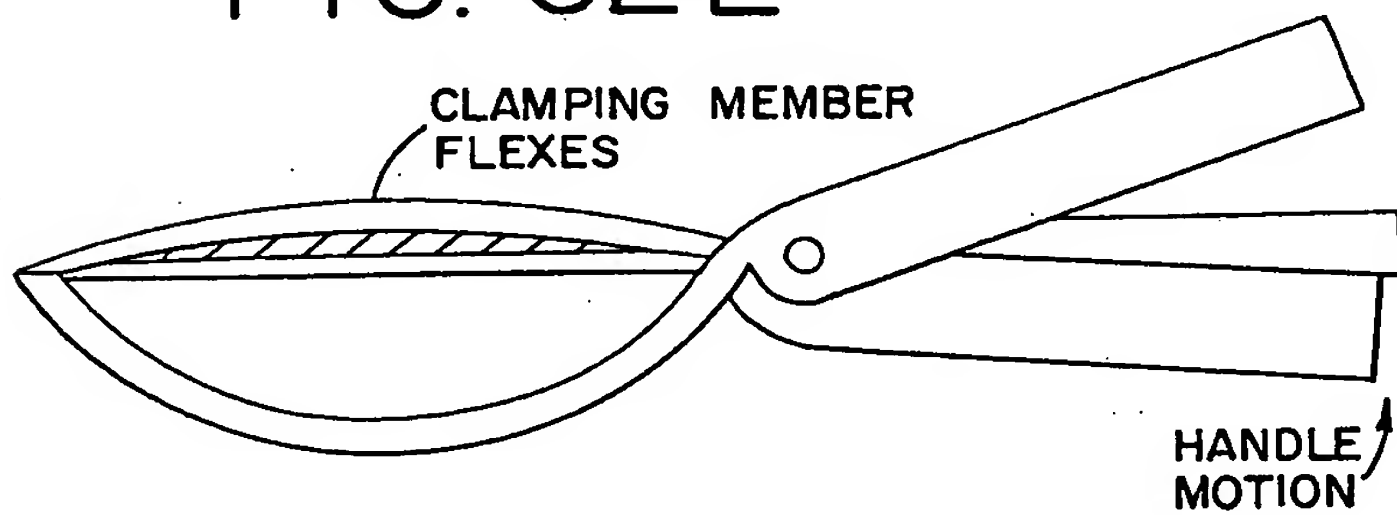

FIG. 62F



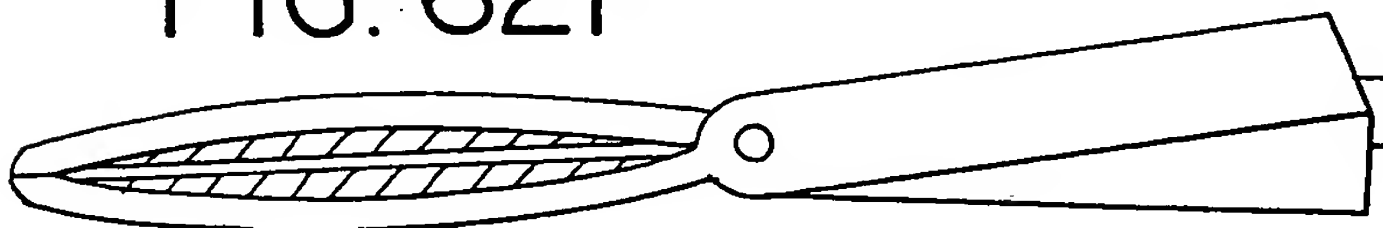

10015862 121201

FIG. 62G

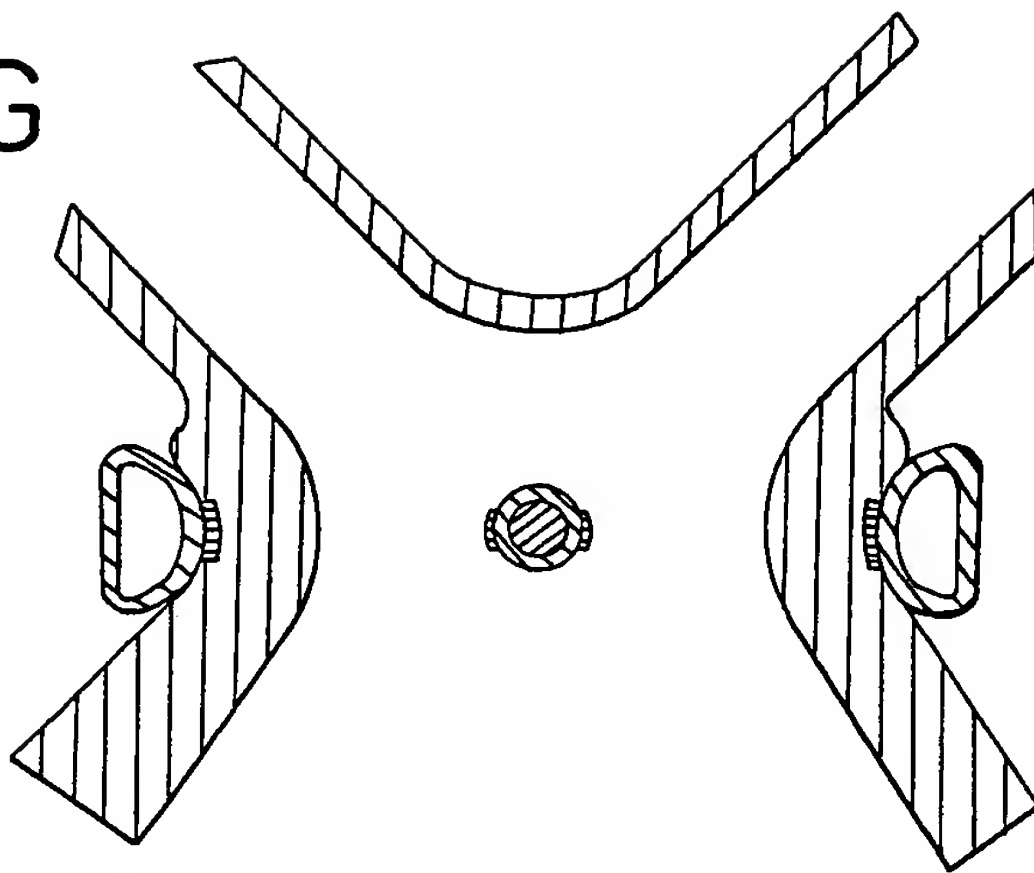

FIG. 62H

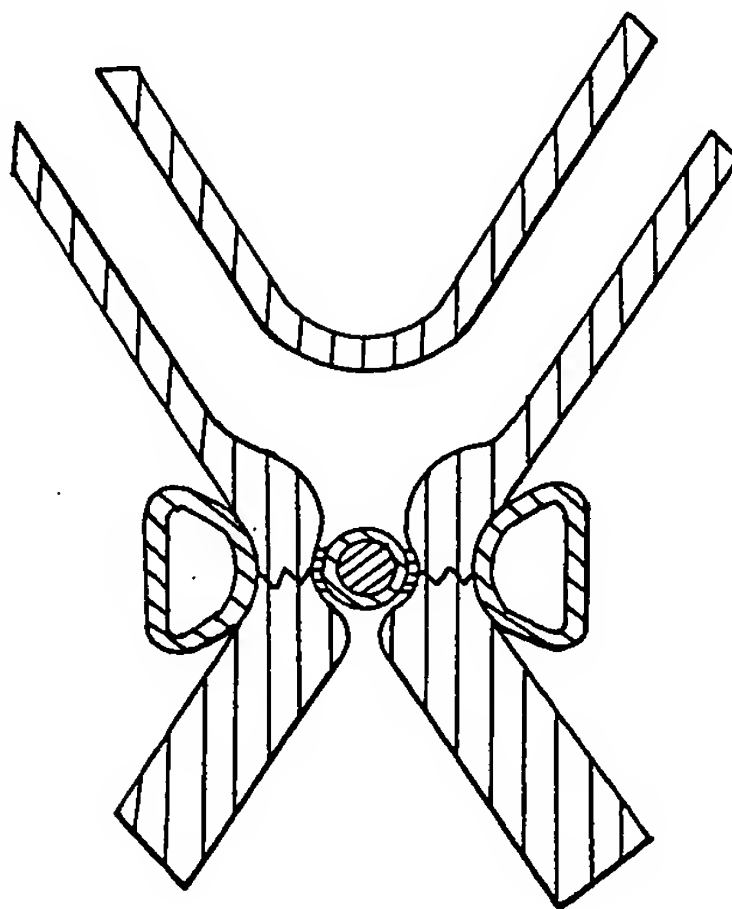

FIG. 62I

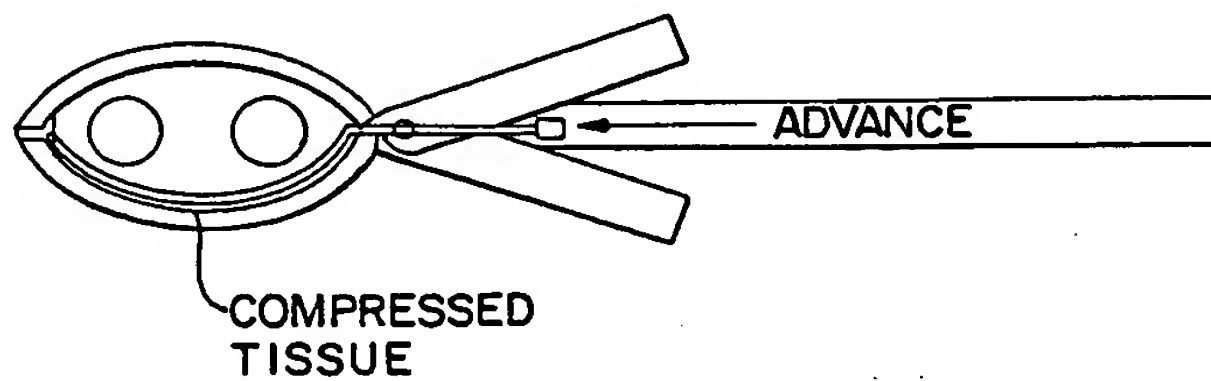

FIG. 63

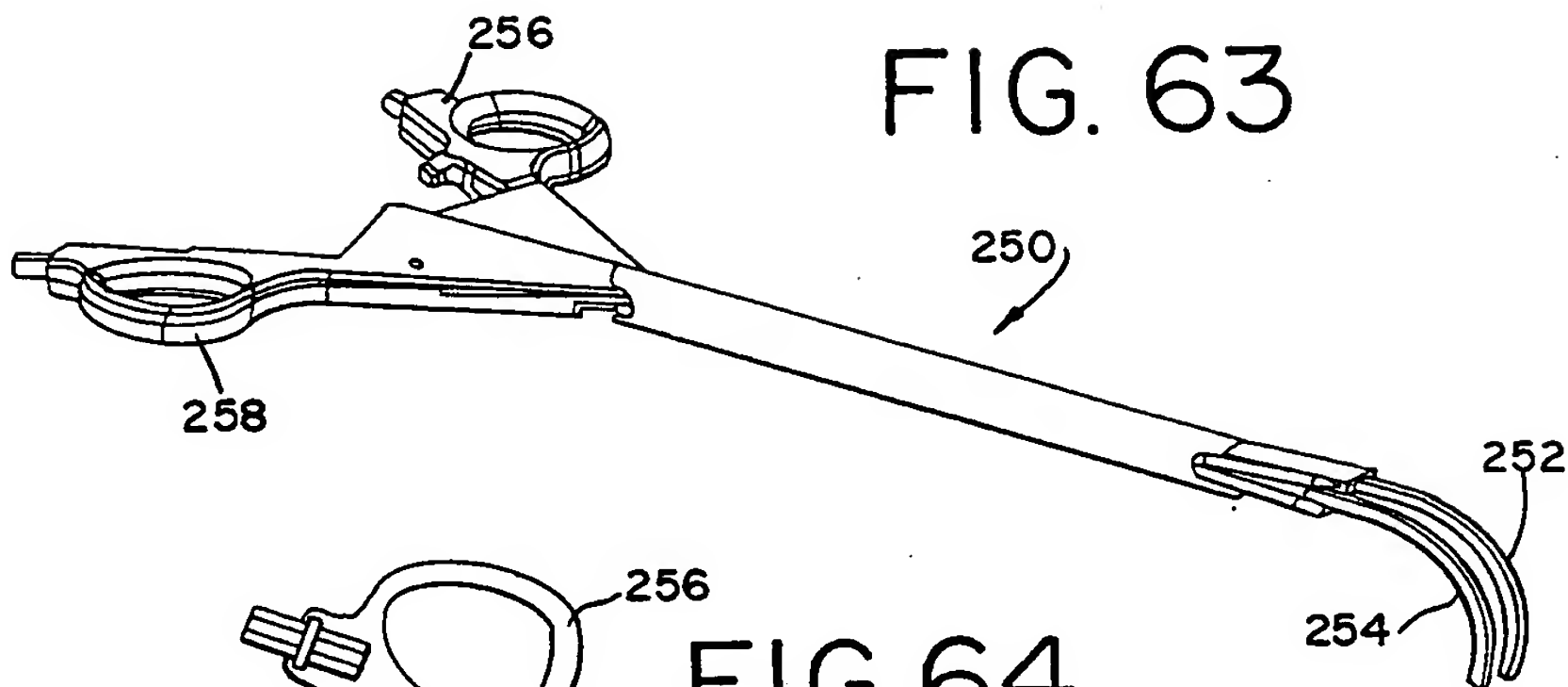

FIG. 64

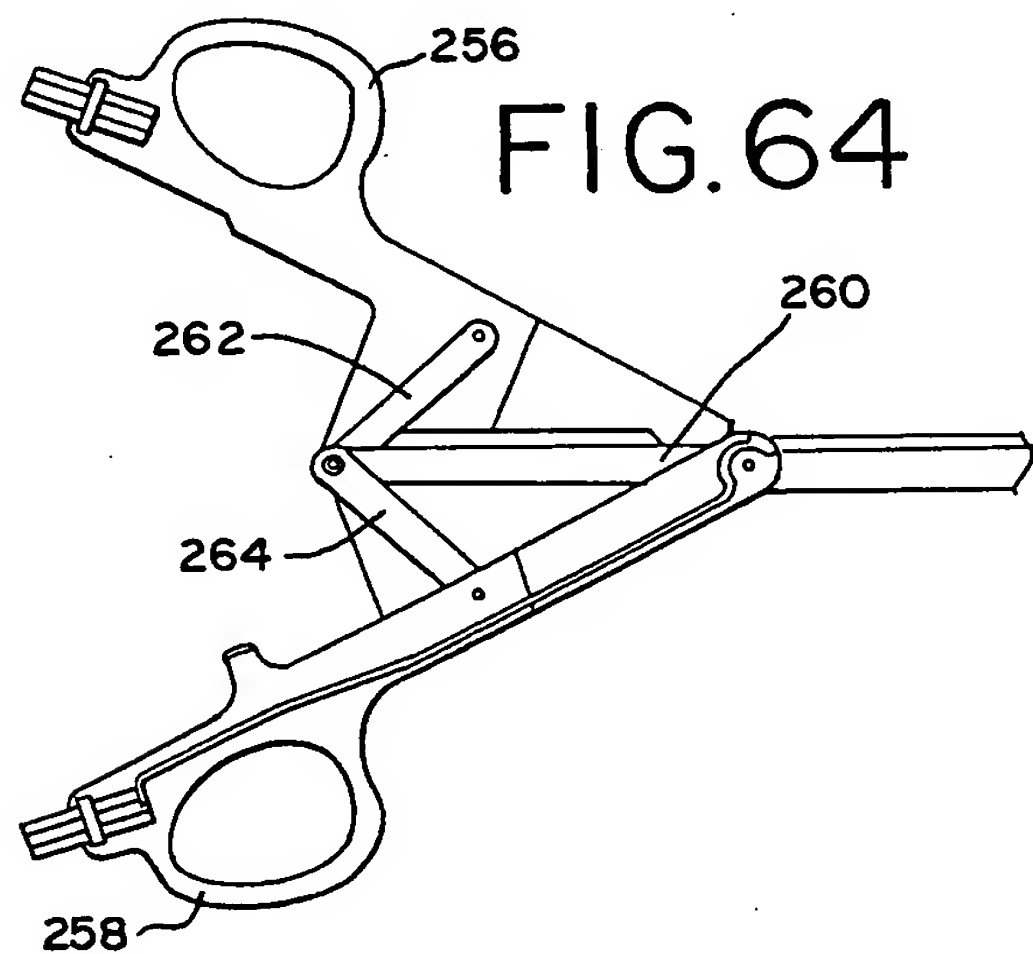

FIG. 65A

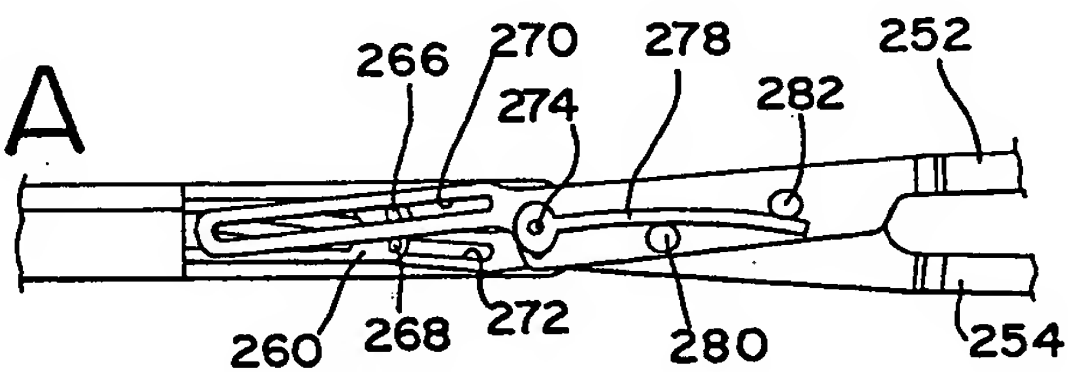

FIG. 65B



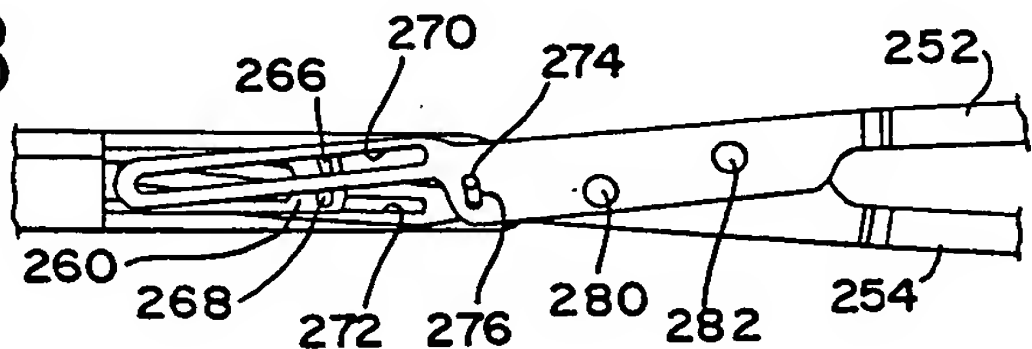

10015863-121201

FIG. 66

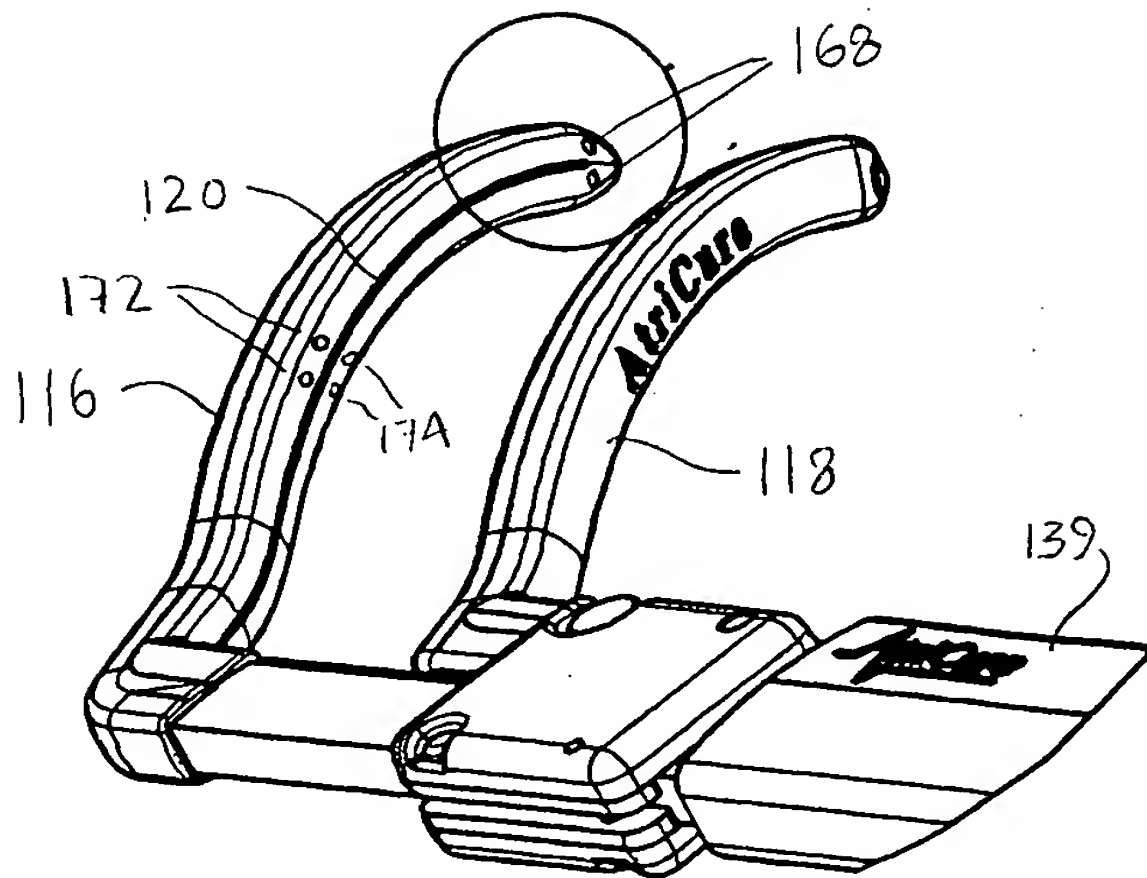

FIG. 67



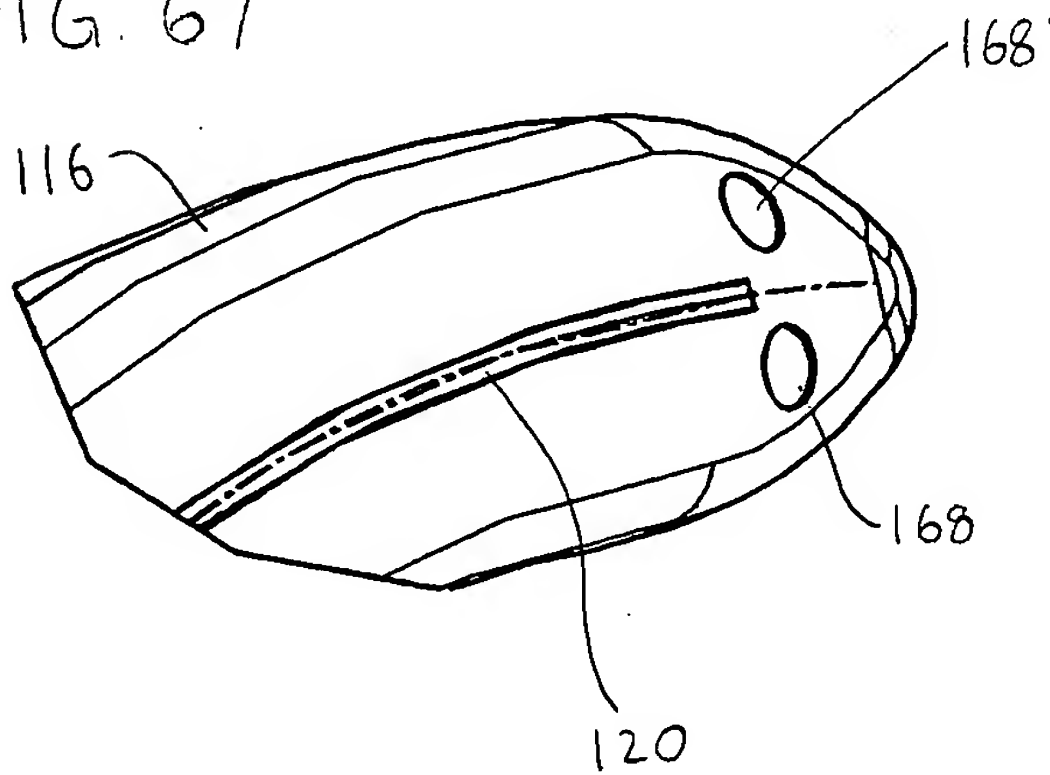

10015862-121201

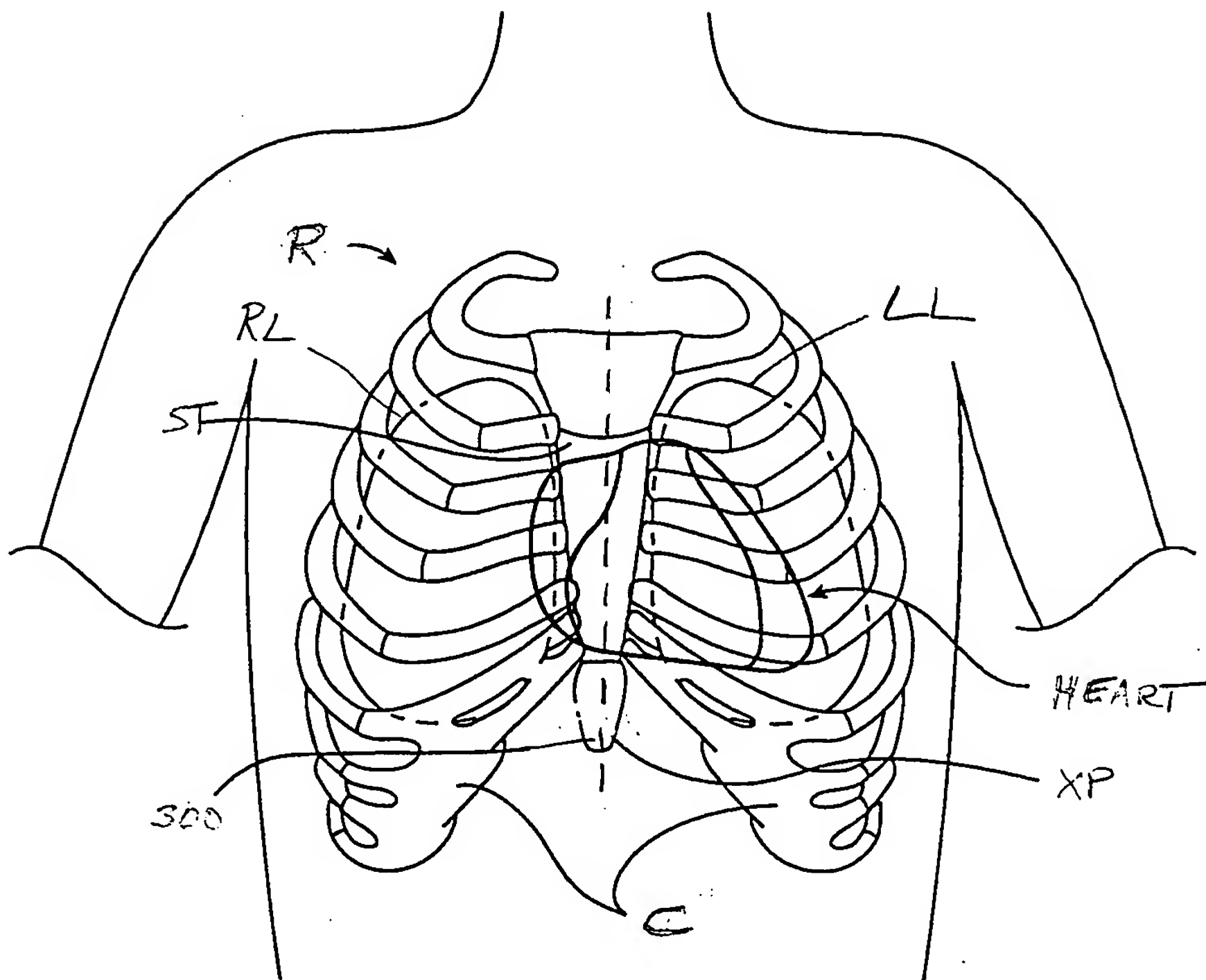

FIG. 68

10015862 121201

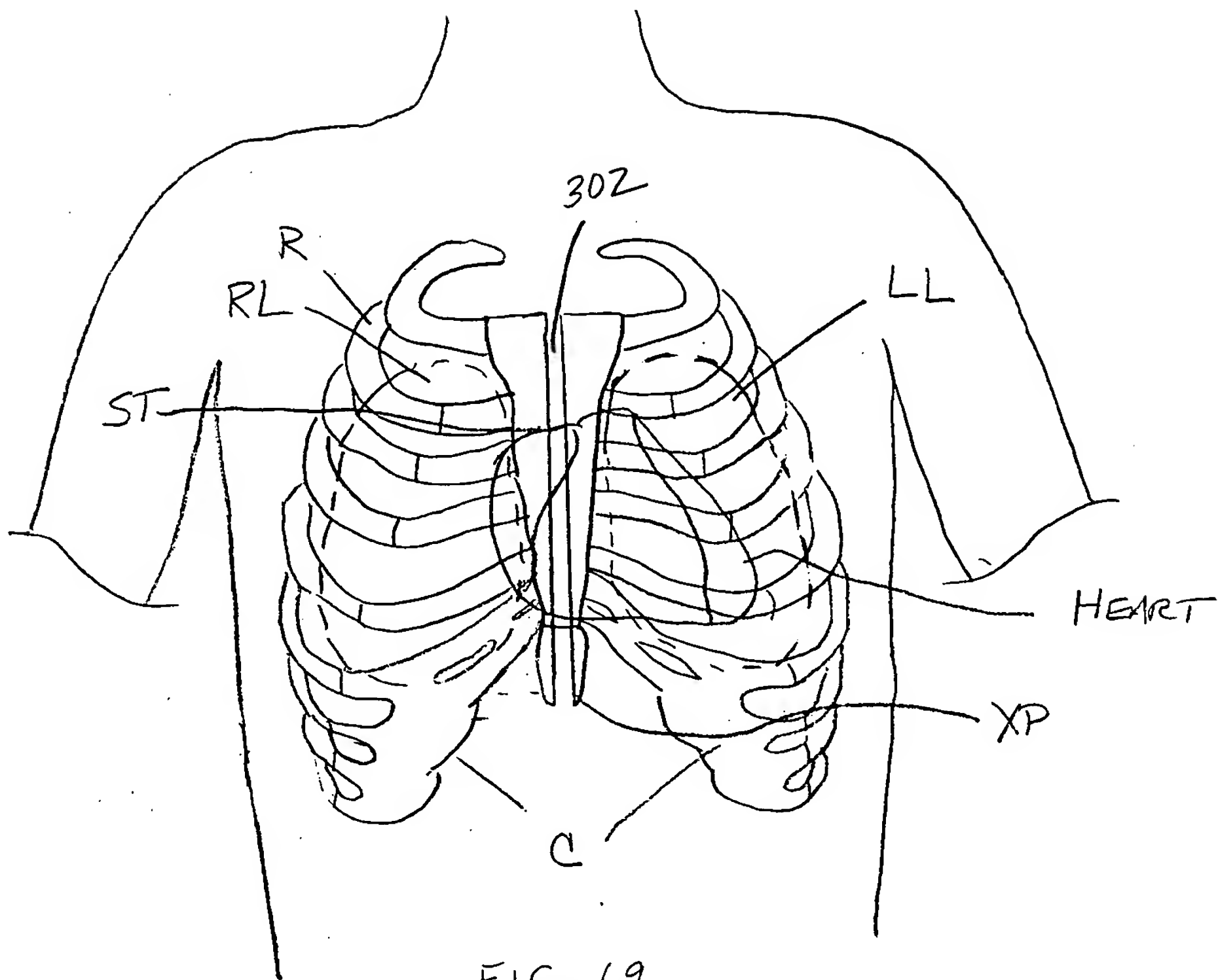

FIG. 69



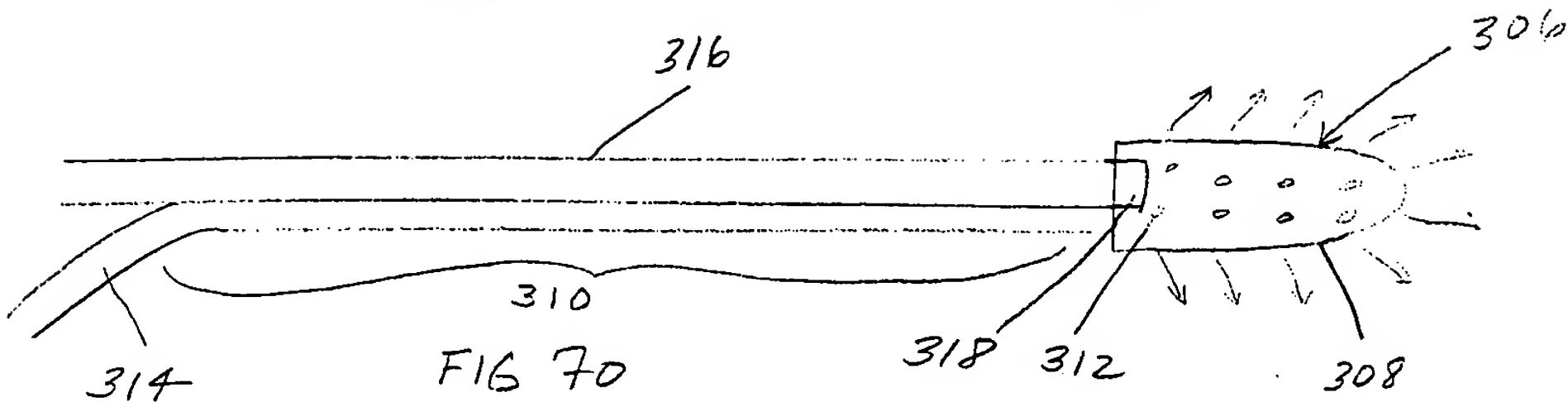

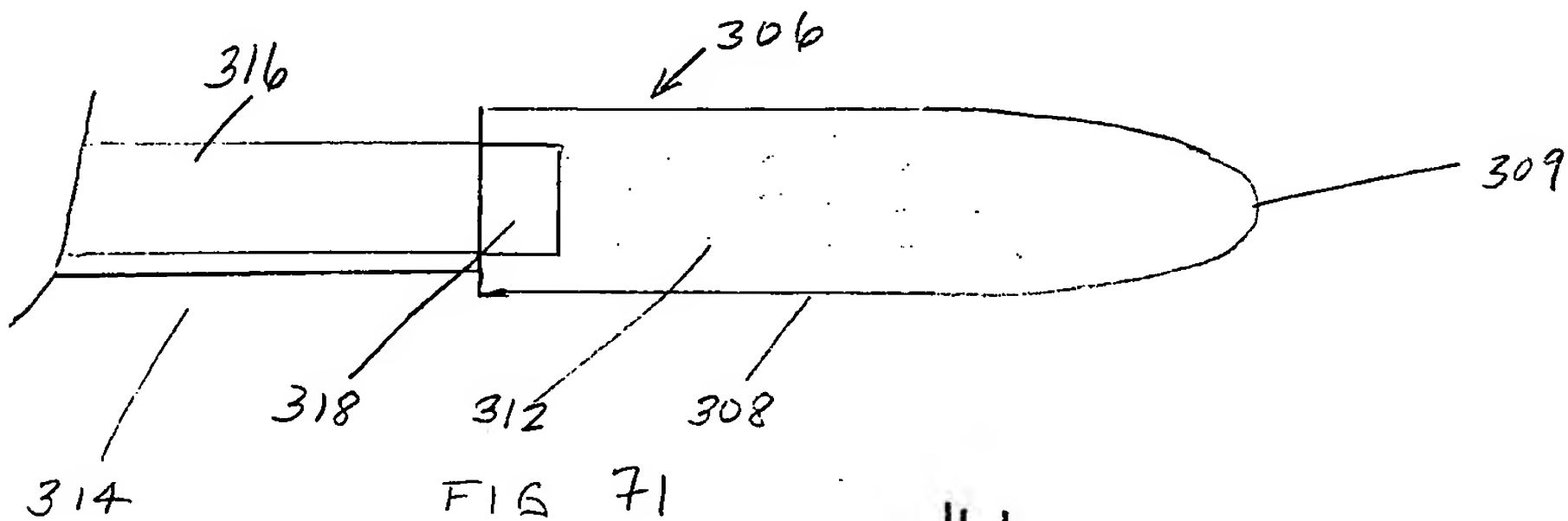

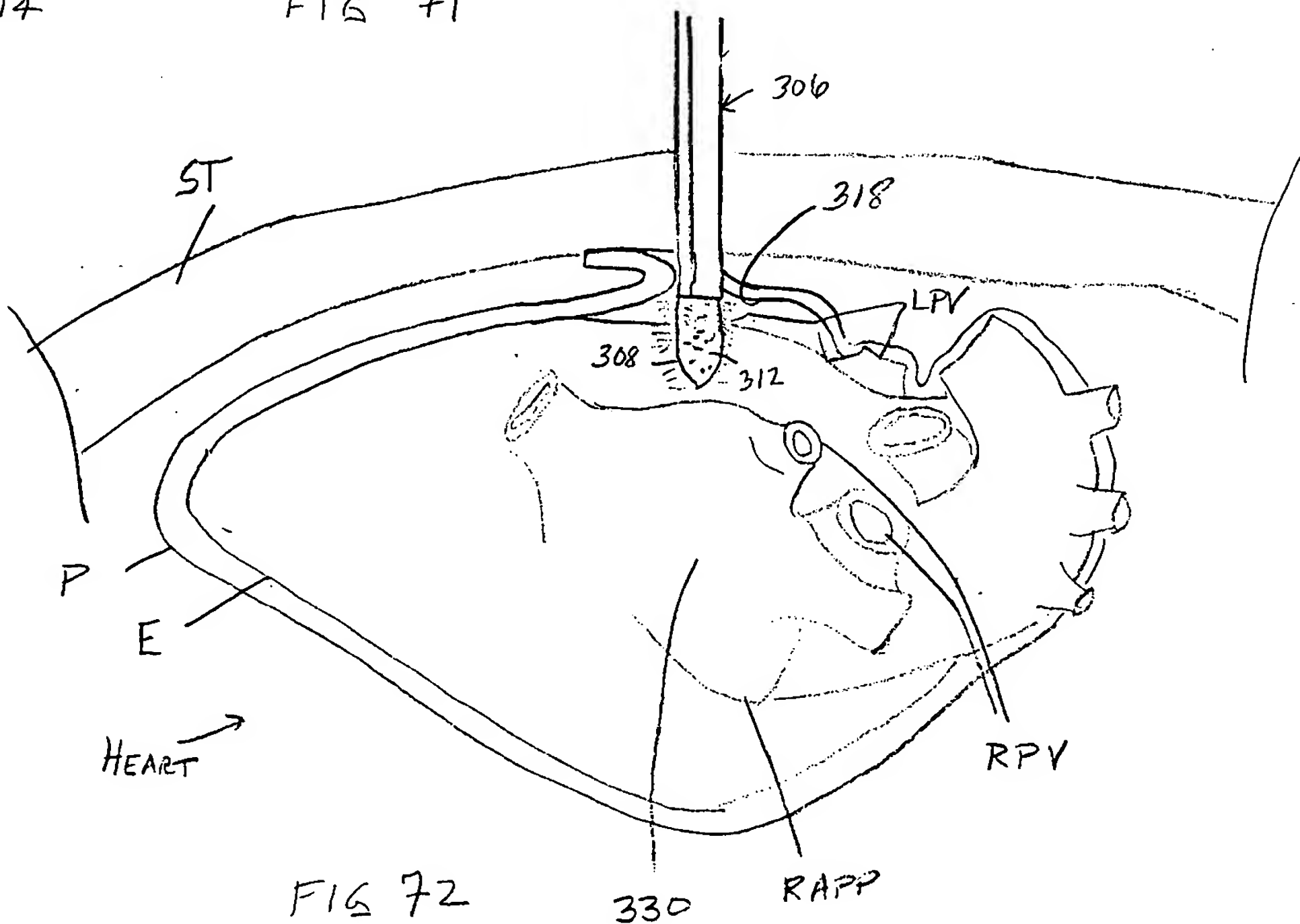

1001562-121201

10015862.121201

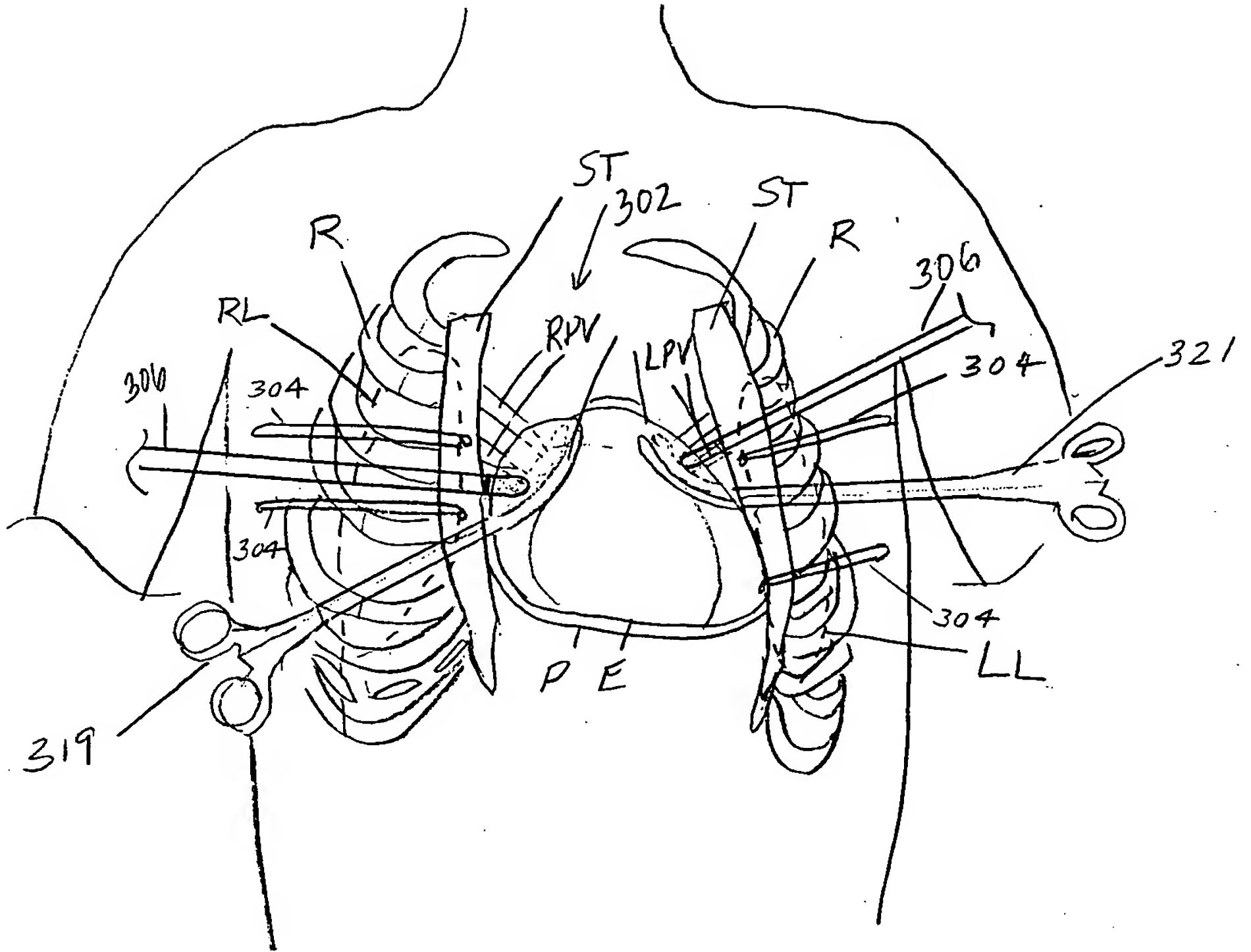

FIG. 73

FIG 74

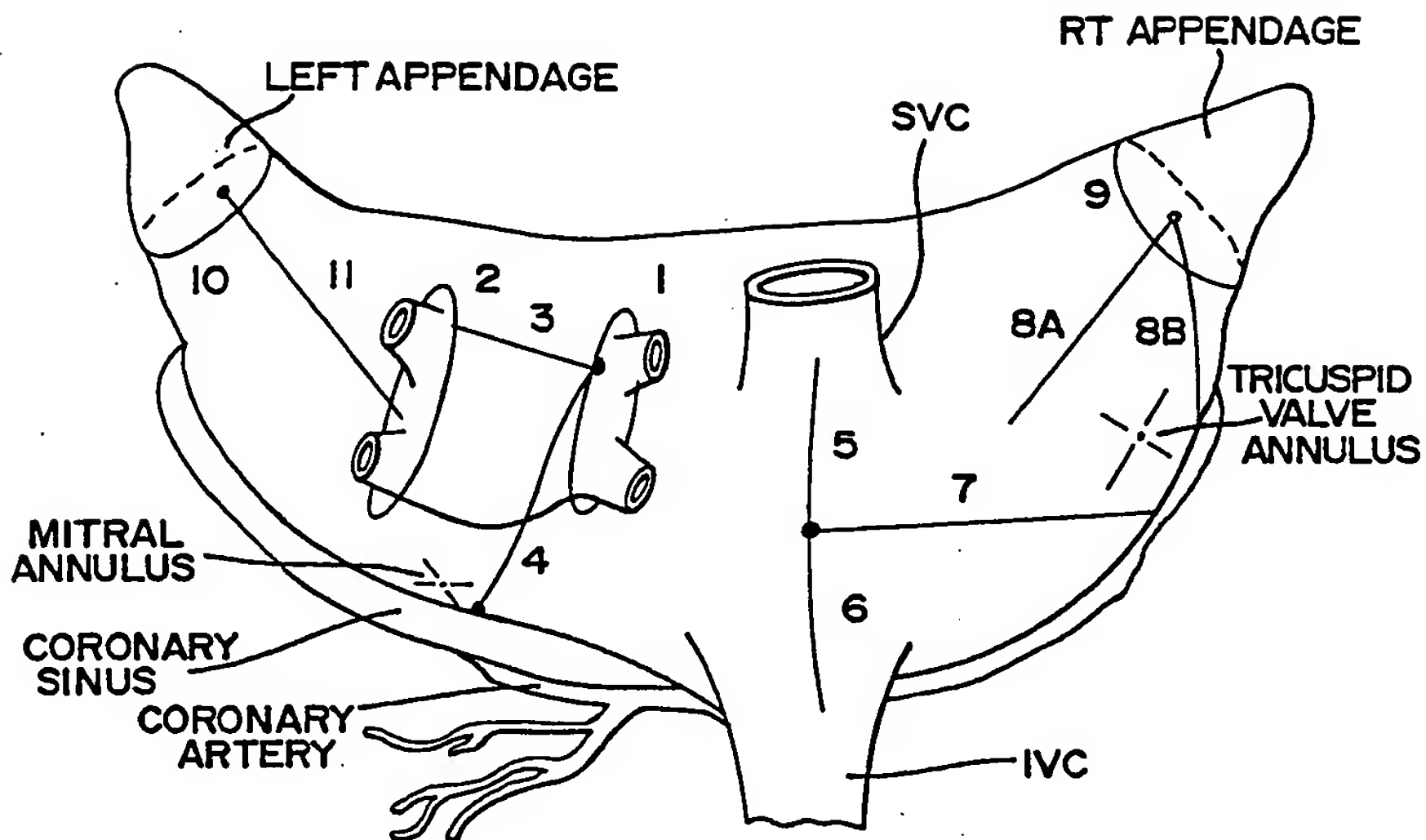

FIG. 75



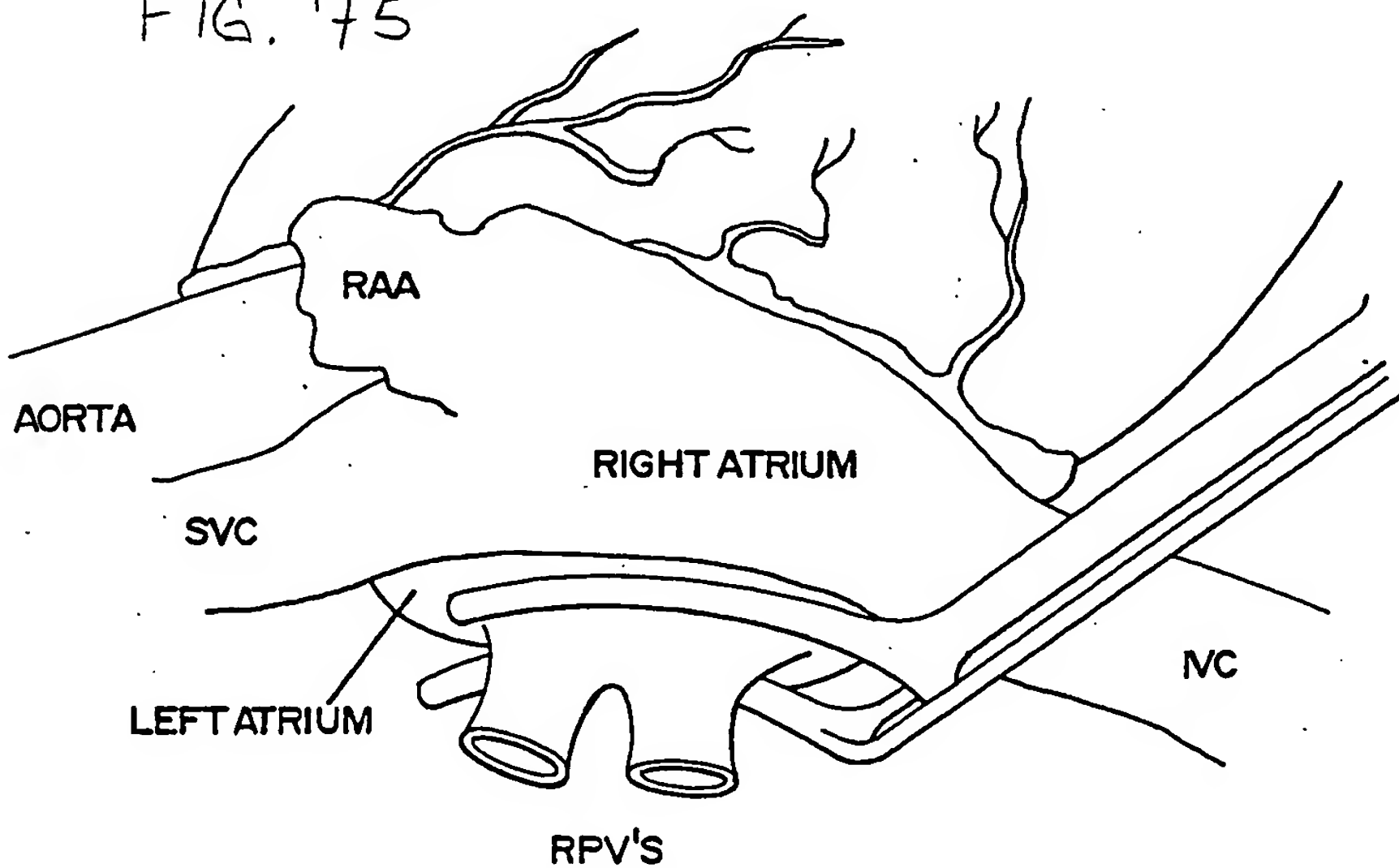

10045862-121201

FIG. 76

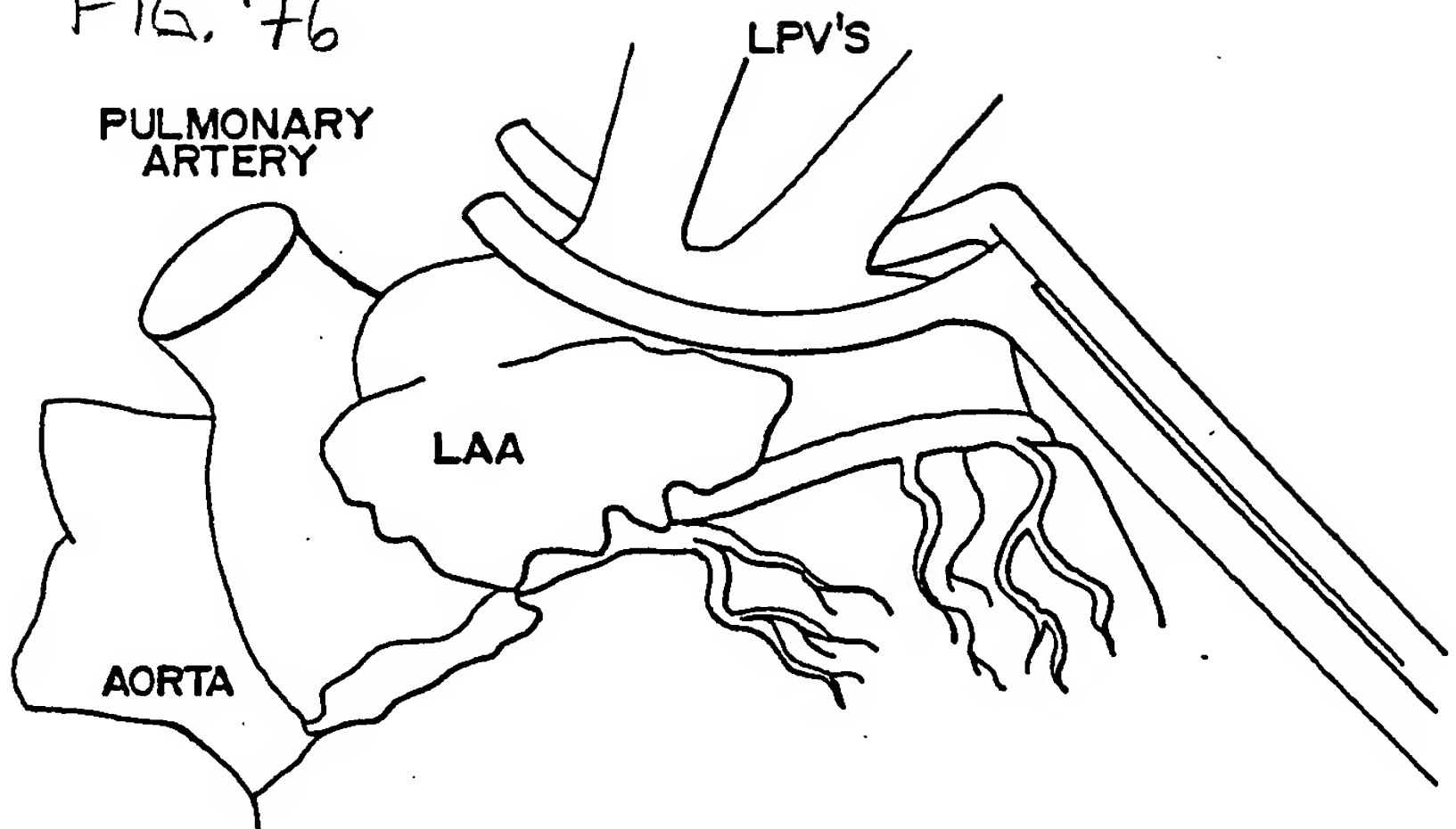

FIG. 77

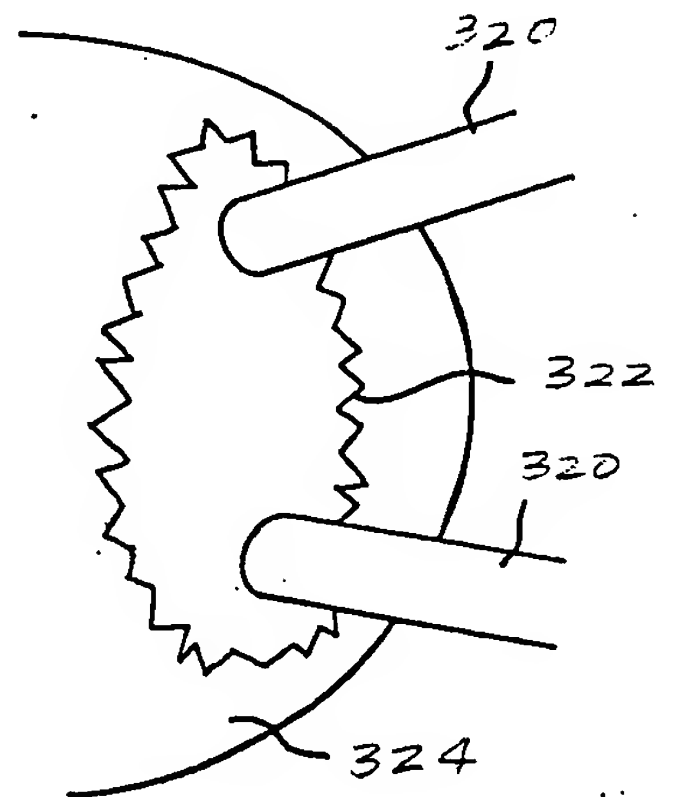

FIG. 78

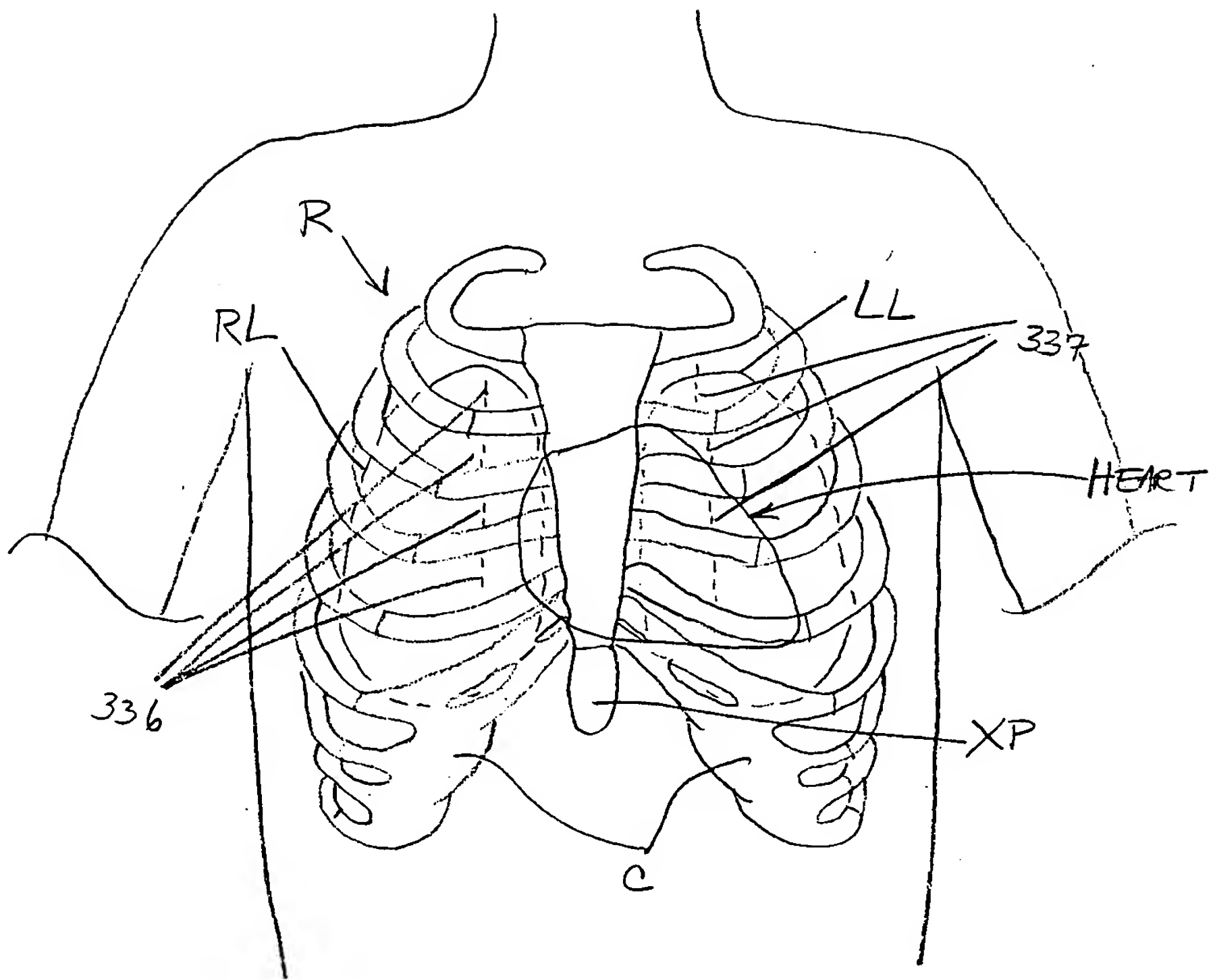

FIG. 78

10015862 121201

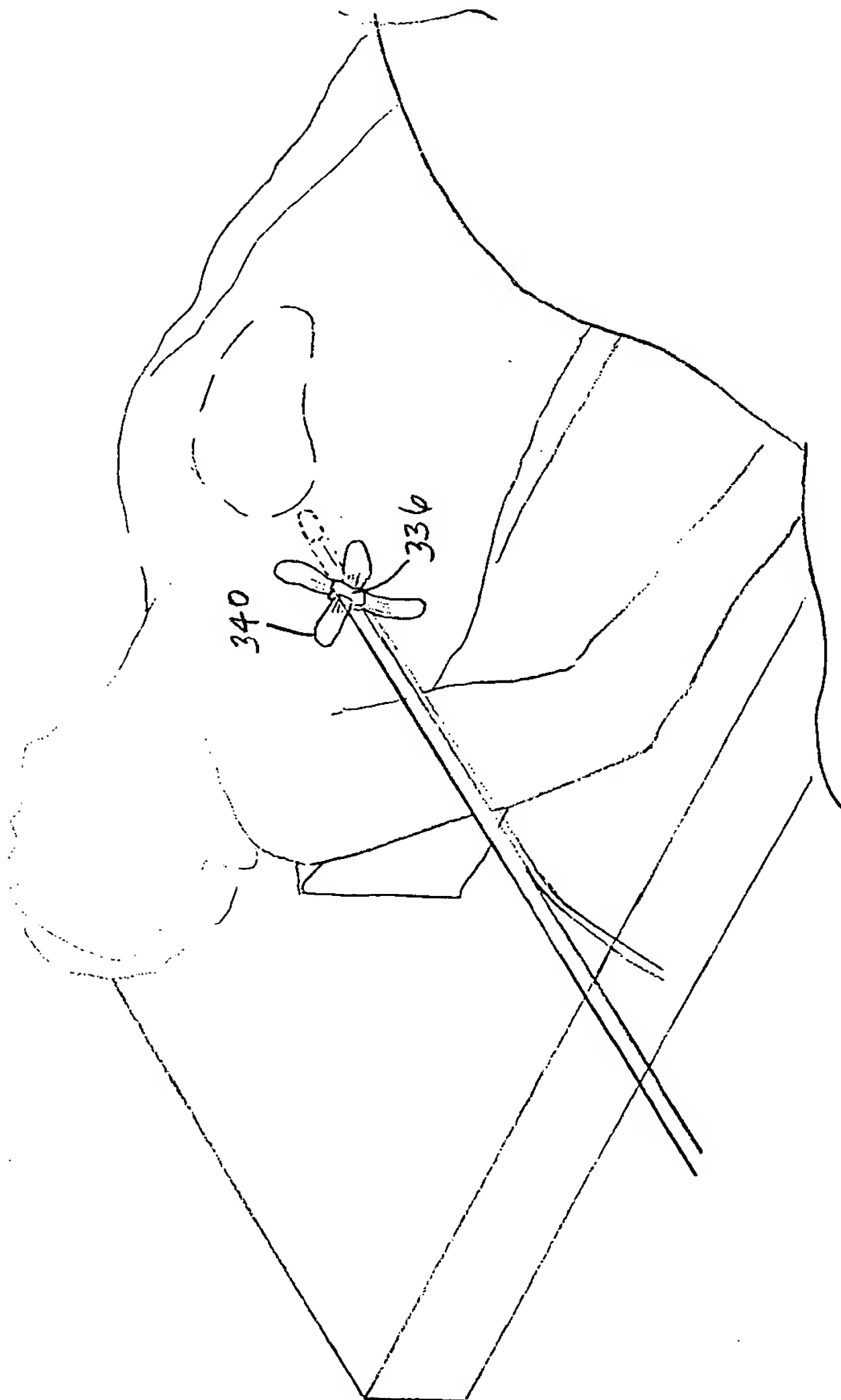

FIG. 79

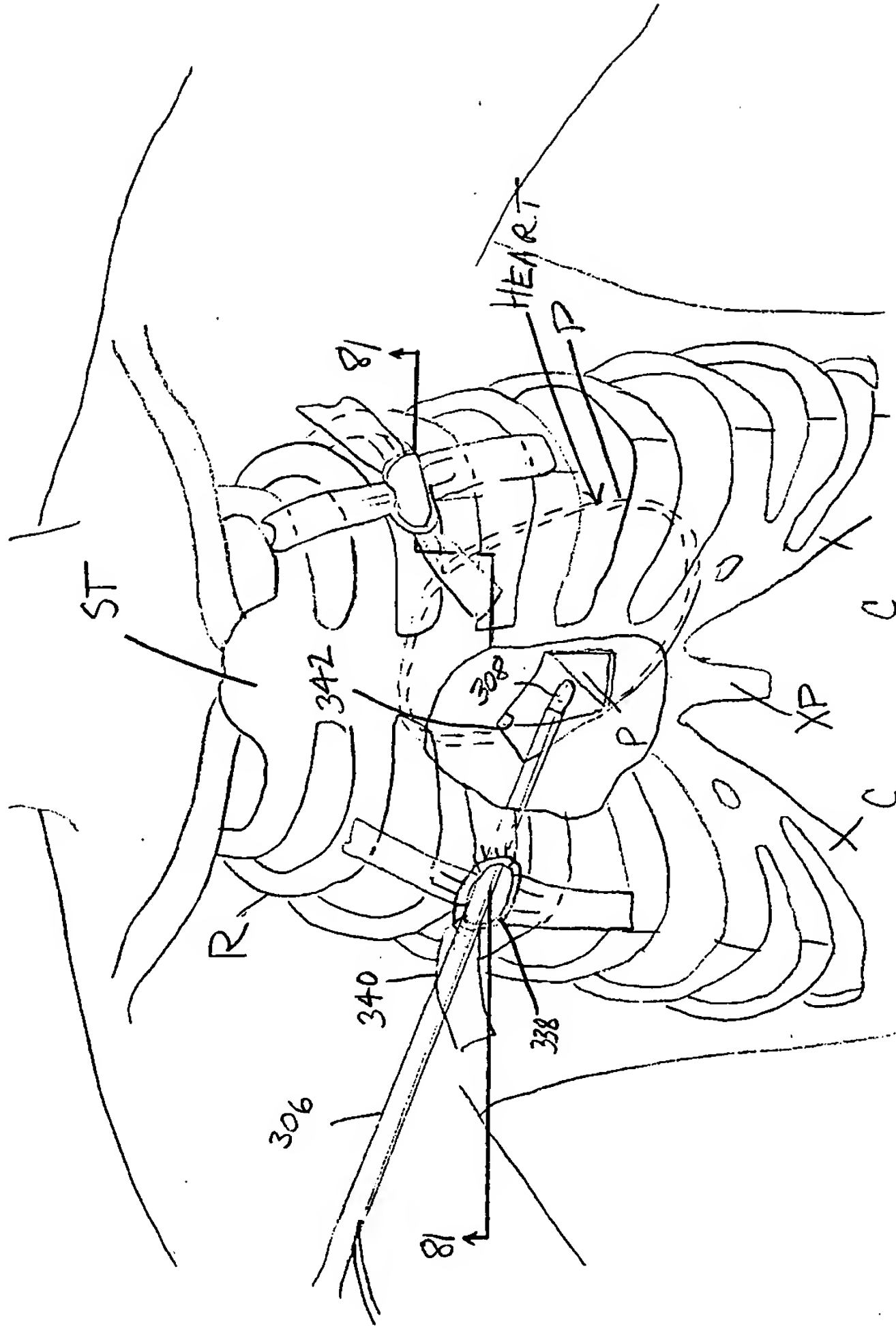

FIG. 80

A hand-drawn anatomical diagram of a human torso, viewed from the front, showing internal organs and a surgical incision. The diagram is labeled with various letters and numbers. The incision is labeled "ST HEART" and "R". The lungs are labeled "L" and "R". The stomach is labeled "ST". The liver is labeled "L". The pancreas is labeled "PS". The spleen is labeled "S". The kidneys are labeled "R" and "L". The intestines are labeled "R" and "L". The diagram also shows the heart, lungs, and other abdominal organs. A surgical instrument is shown making an incision in the abdominal wall. The incision is labeled "ST HEART" and "R". The diagram is a hand-drawn sketch, likely for educational or medical purposes.

18.5

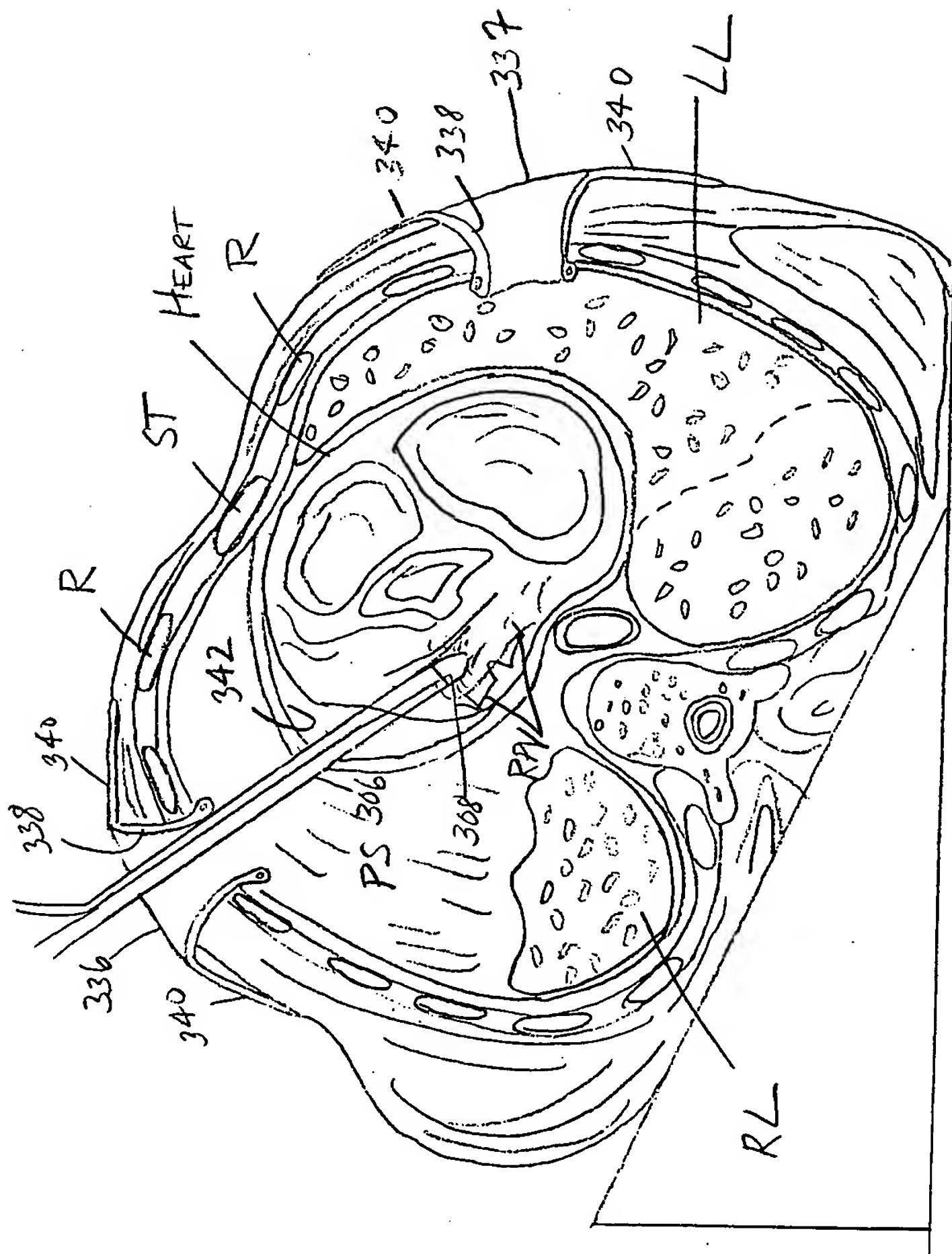

FIG. 82

48



FIG 83

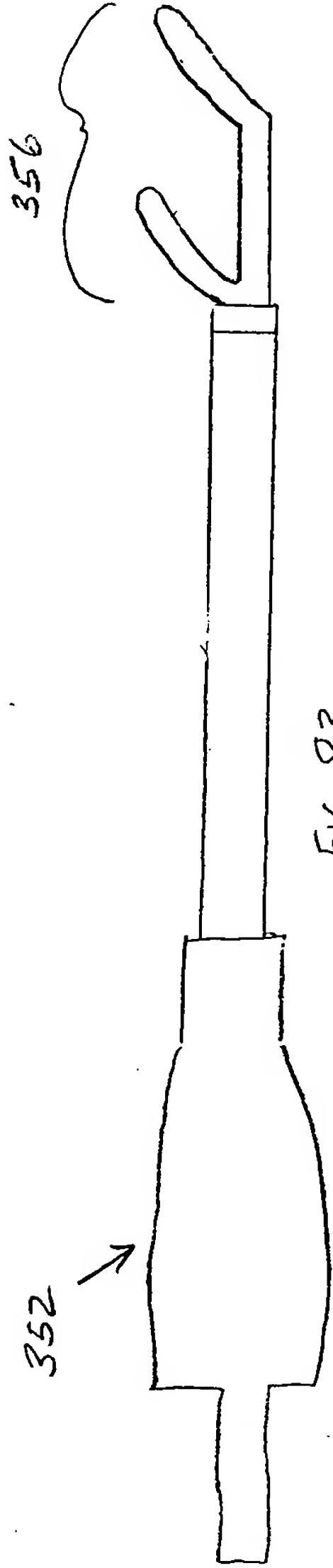

FIG. 83

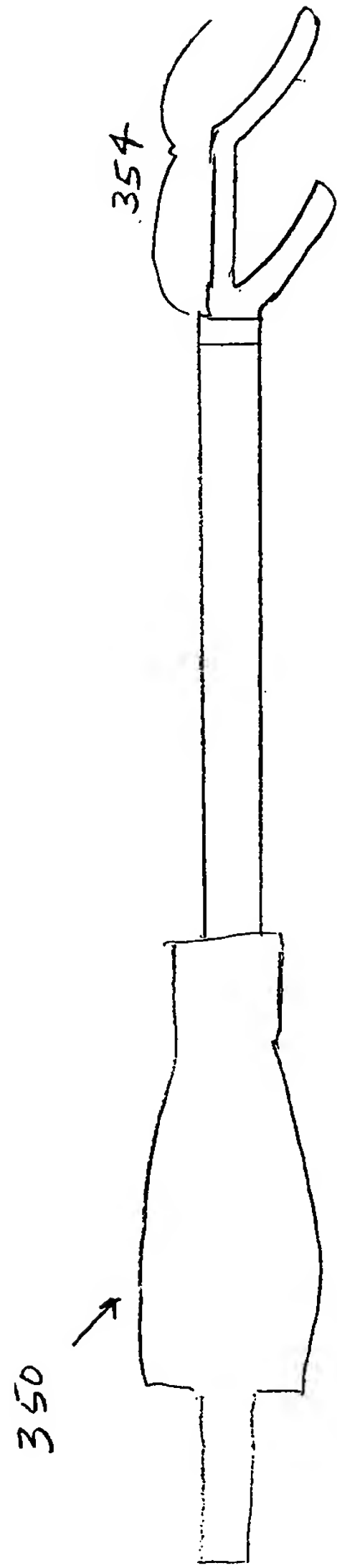

FIG. 83A

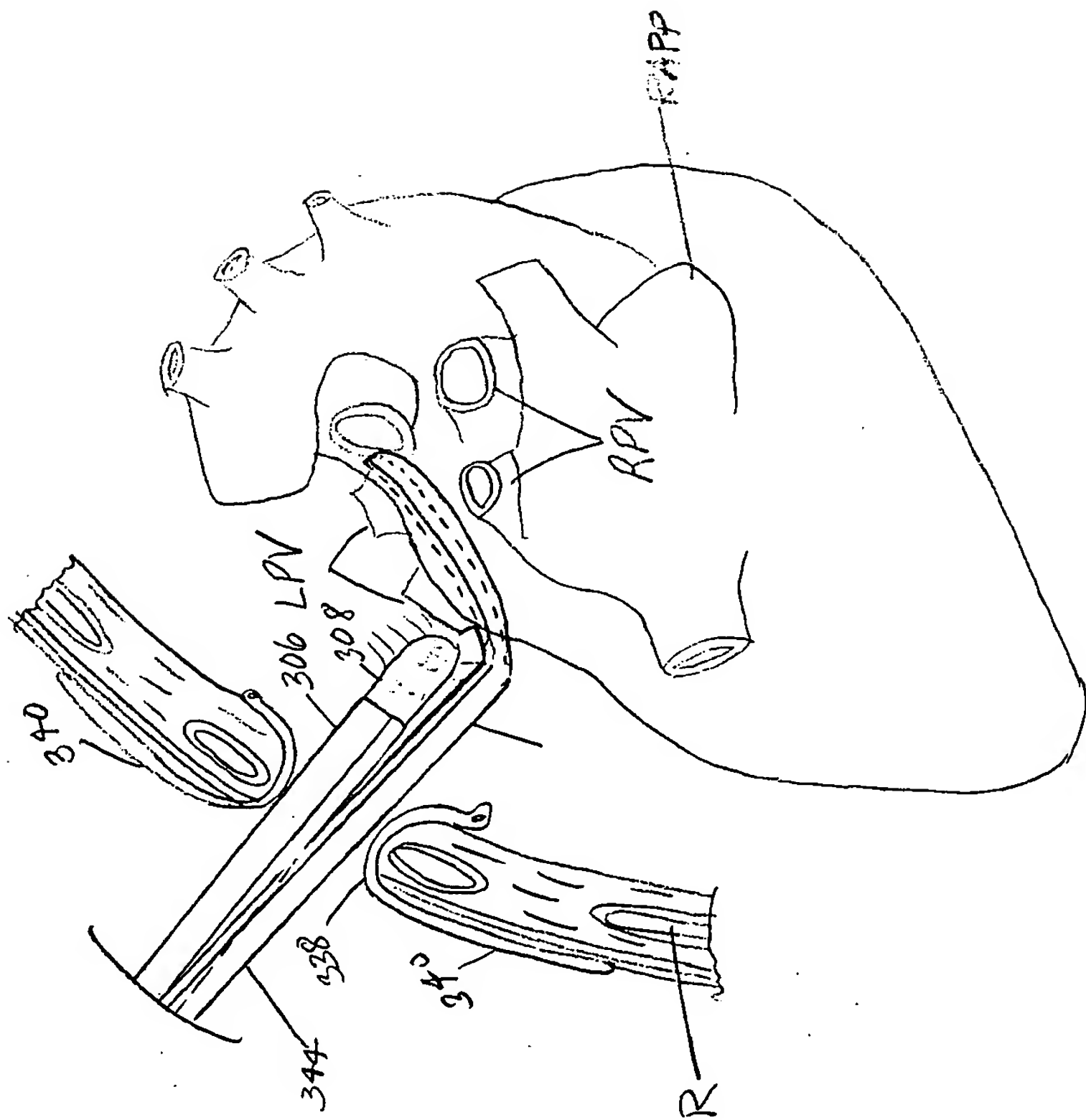

FIG 84

1	2	3	4	5	6	7	8	9	10	11	12	13	14	15	16	17	18	19	20	21	22	23	24	25	26	27	28	29	30	31	32	33	34	35	36	37	38	39	40	41	42	43	44	45	46	47	48	49	50	51	52	53	54	55	56	57	58	59	60	61	62	63	64	65	66	67	68	69	70	71	72	73	74	75	76	77	78	79	80	81	82	83	84	85	86	87	88	89	90	91	92	93	94	95	96	97	98	99	100
---	---	---	---	---	---	---	---	---	----	----	----	----	----	----	----	----	----	----	----	----	----	----	----	----	----	----	----	----	----	----	----	----	----	----	----	----	----	----	----	----	----	----	----	----	----	----	----	----	----	----	----	----	----	----	----	----	----	----	----	----	----	----	----	----	----	----	----	----	----	----	----	----	----	----	----	----	----	----	----	----	----	----	----	----	----	----	----	----	----	----	----	----	----	----	----	----	----	----	-----

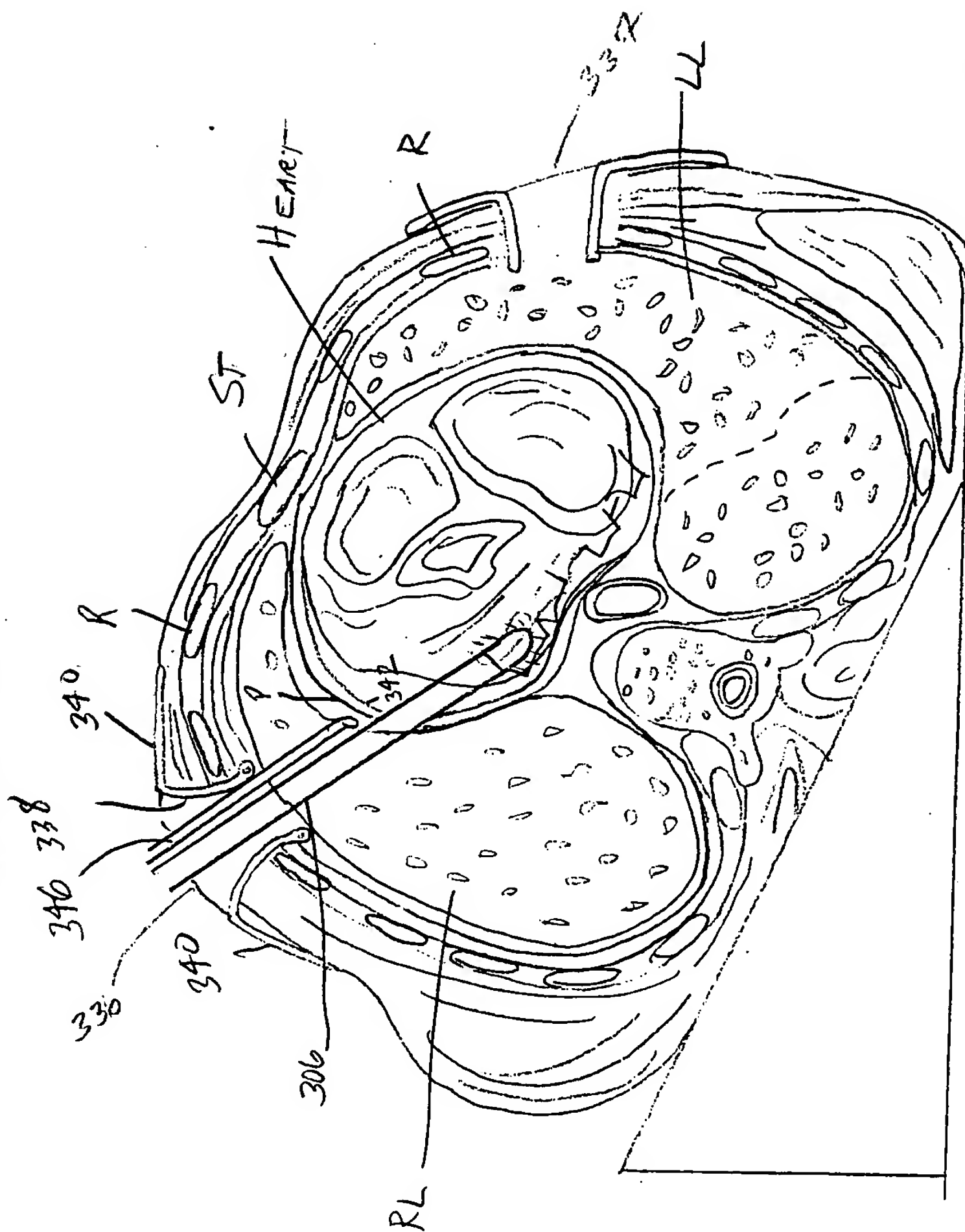

Fig. 85

FIG. 86

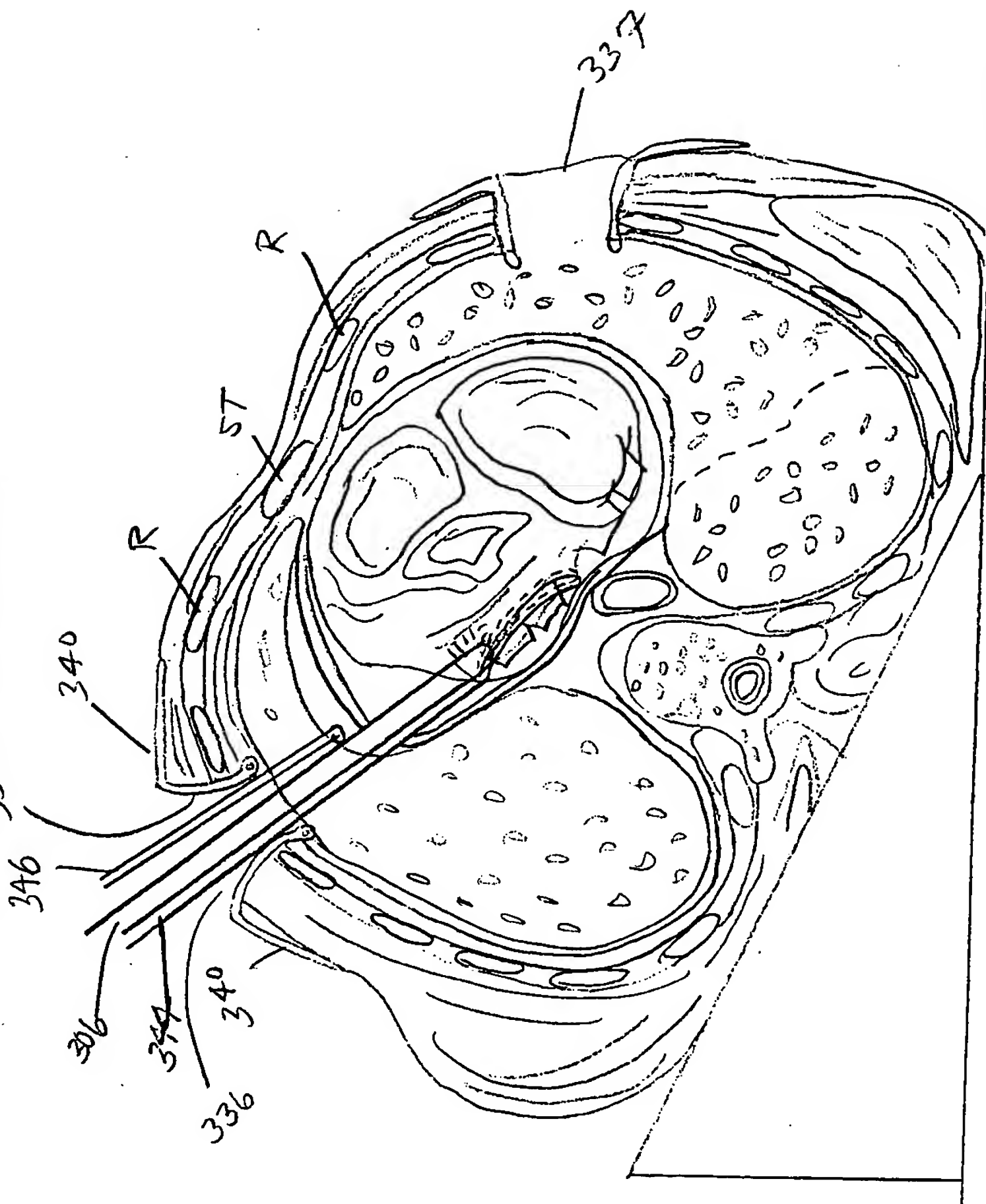

FIG. 86

FIG. 87

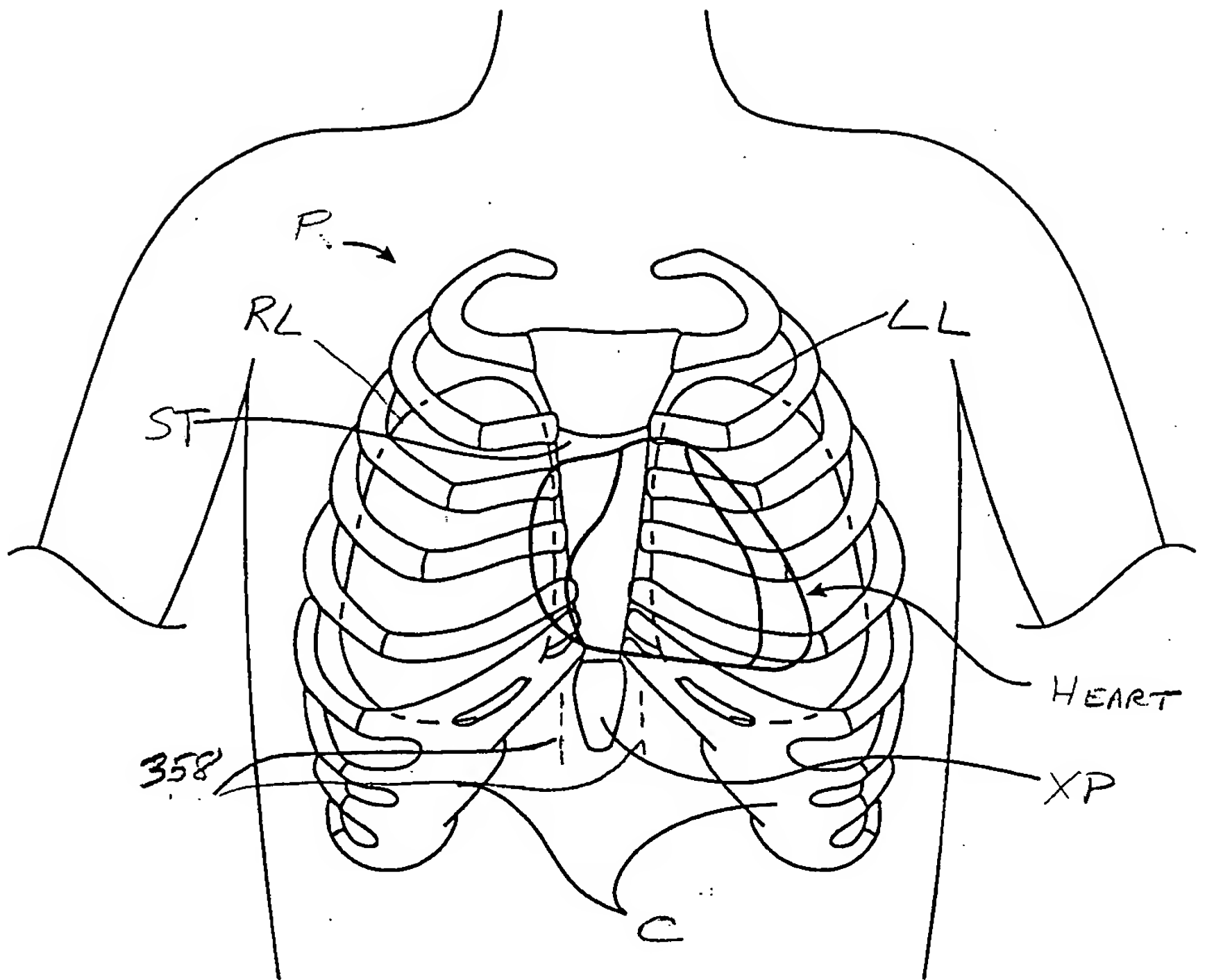

FIG. 87

FIG. 88

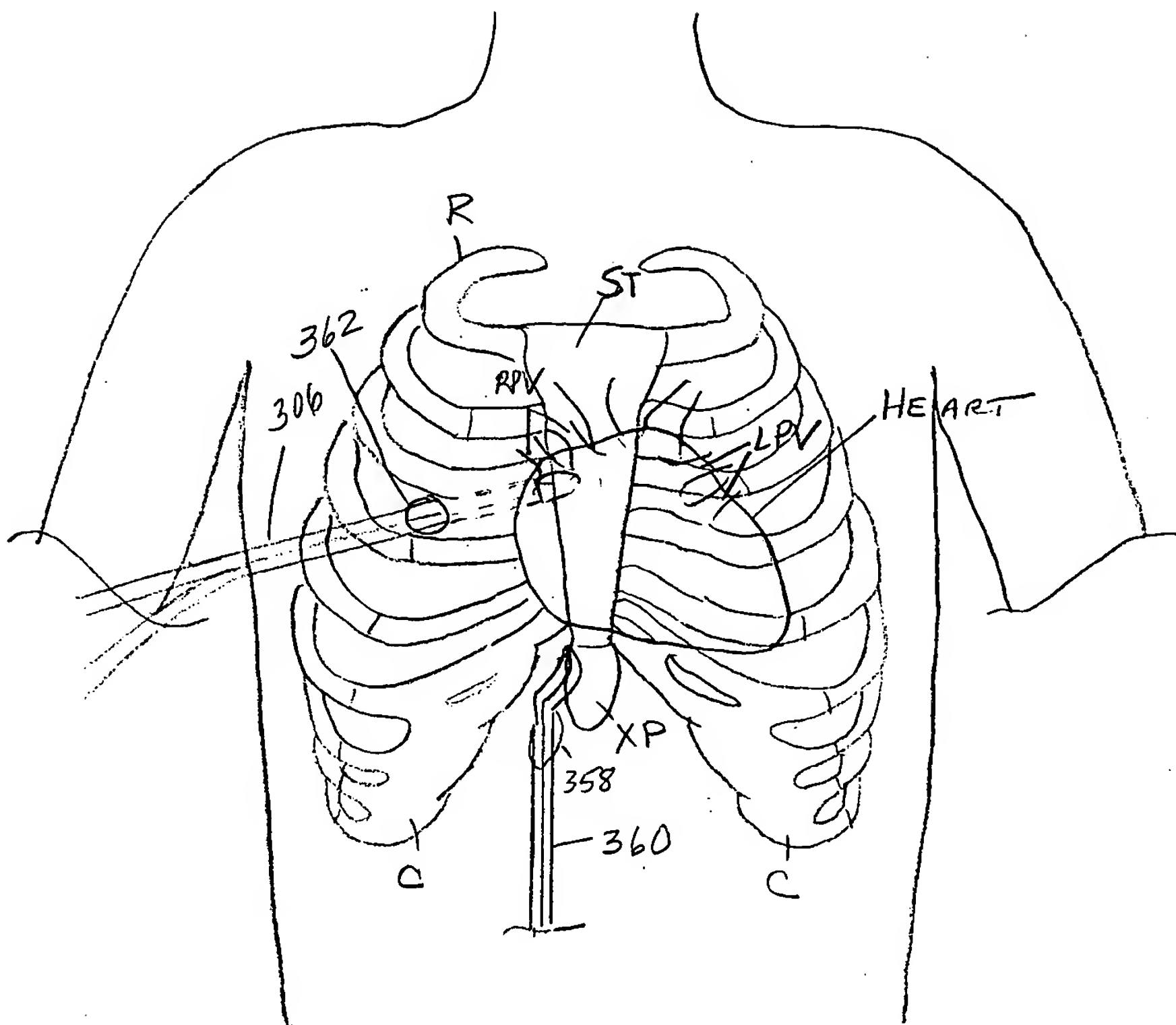

FIG. 88

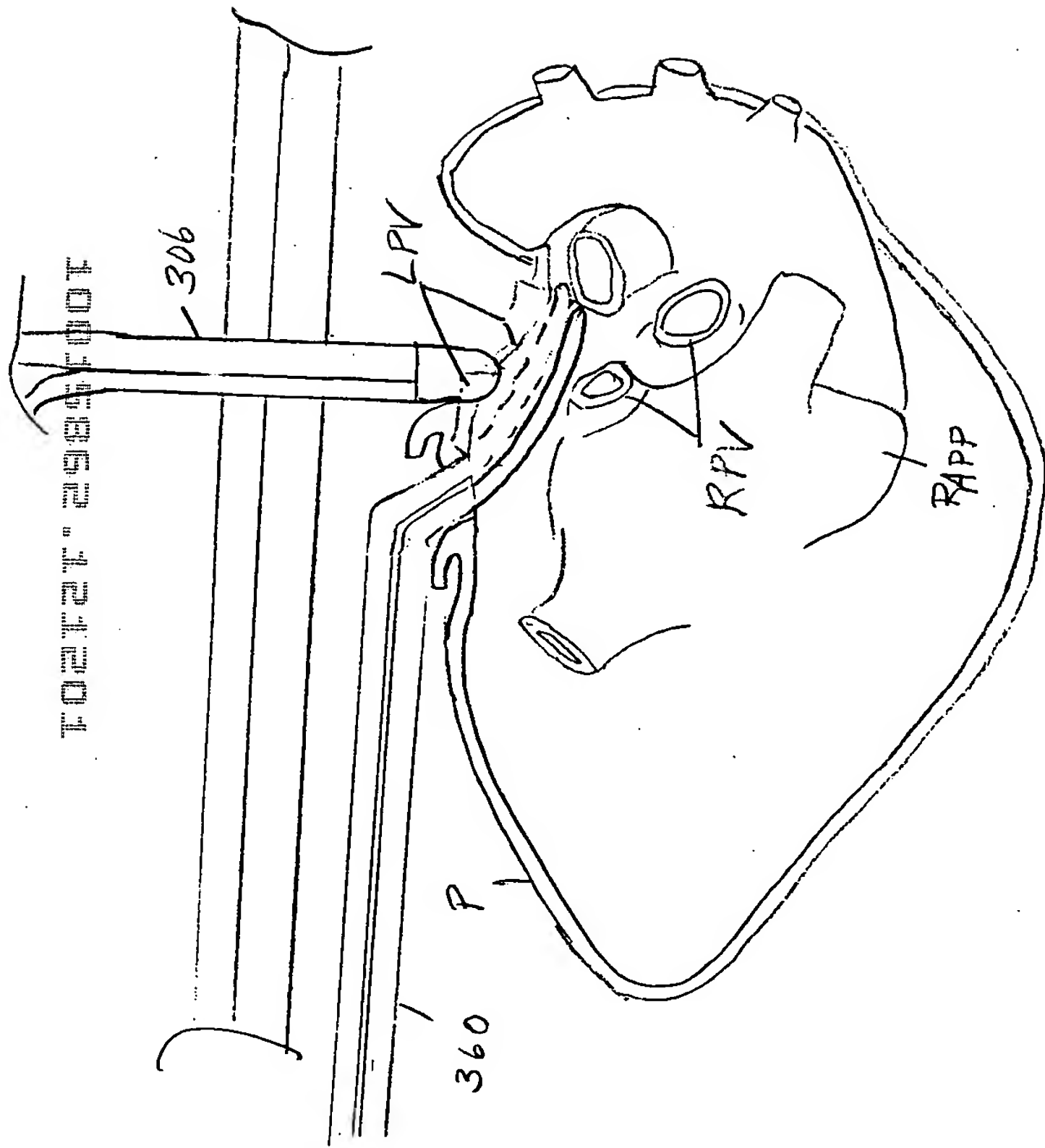

FIG. 90

FIG. 91

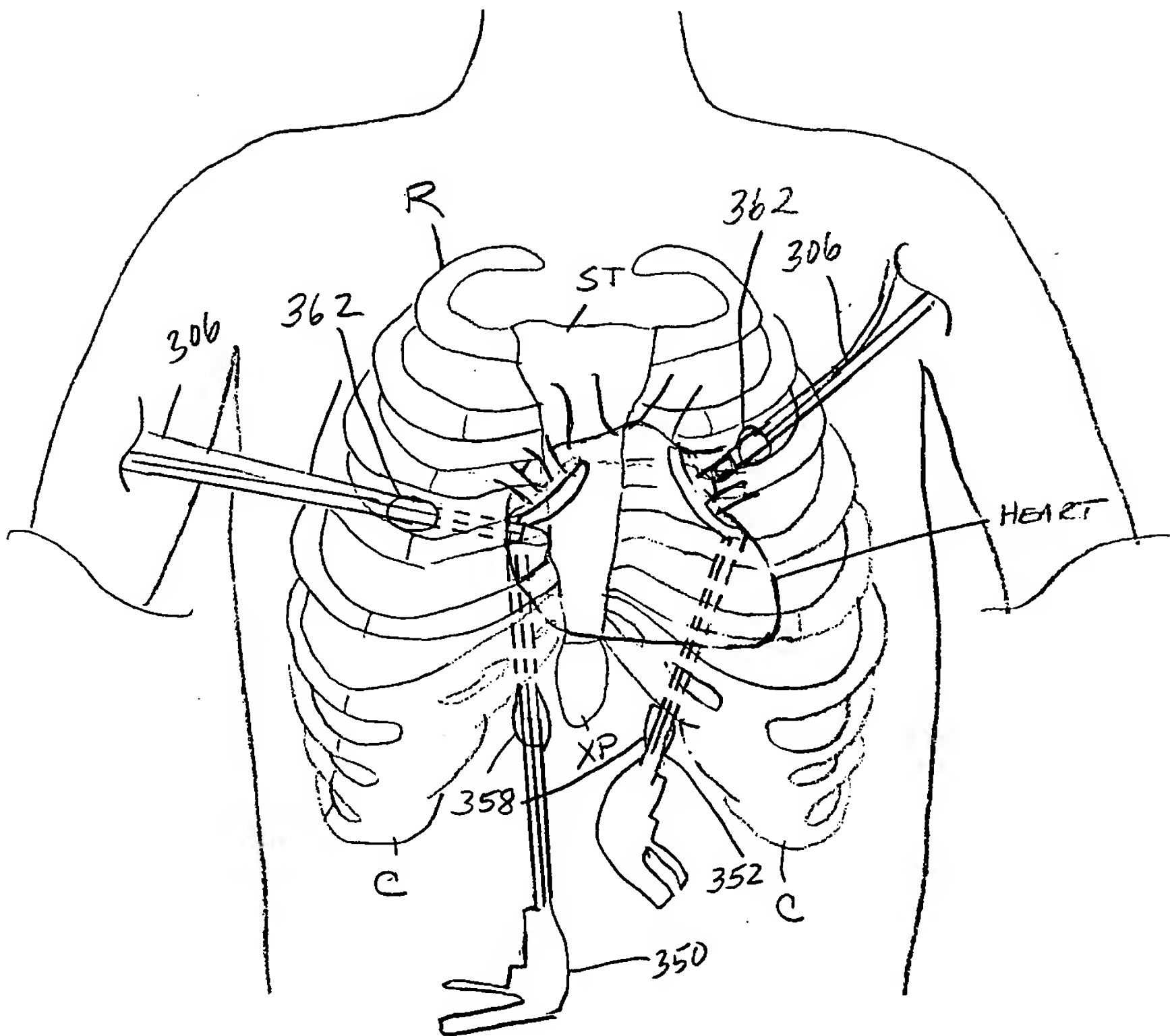

FIG 91

10015852 121201

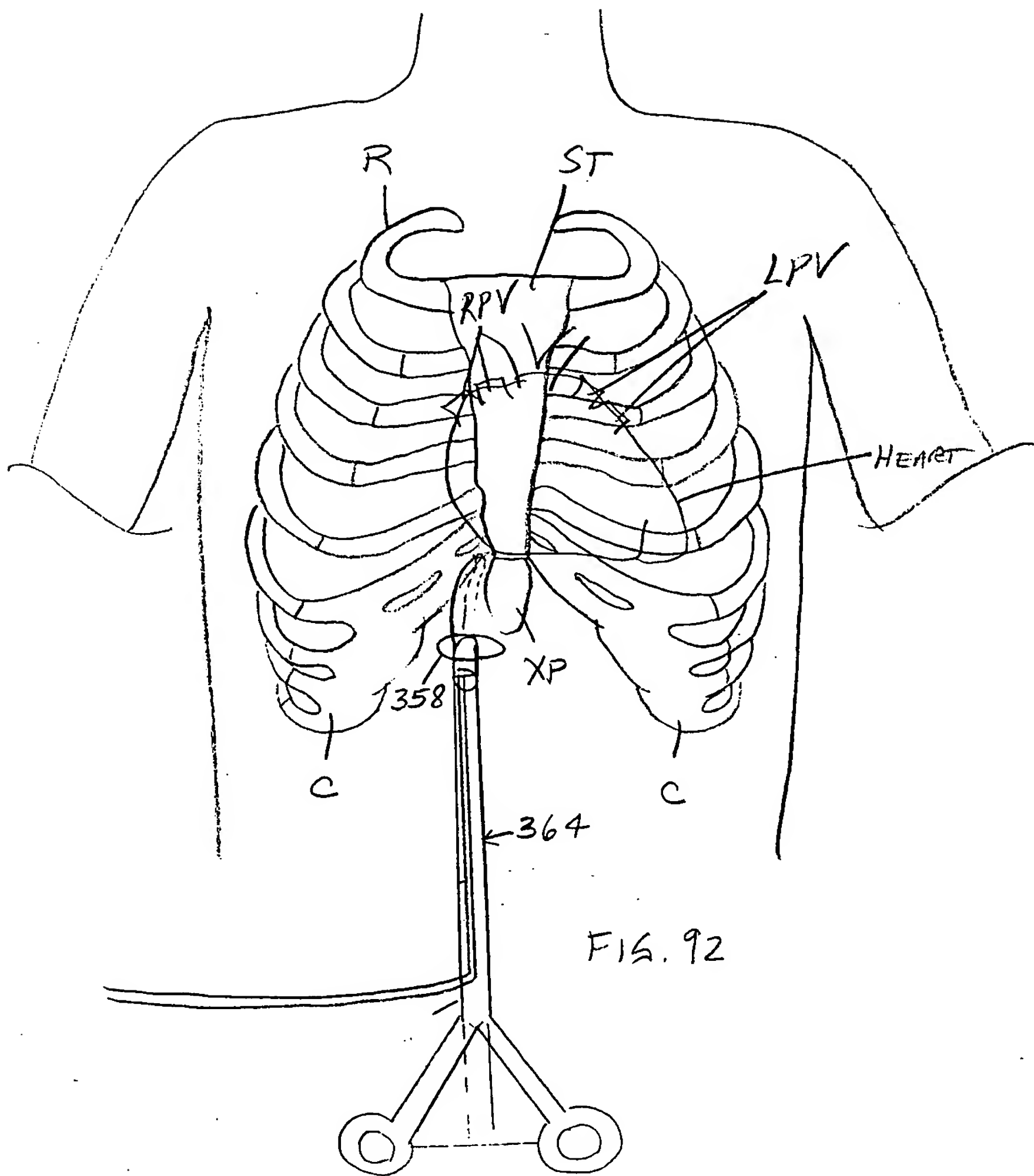

FIG. 95

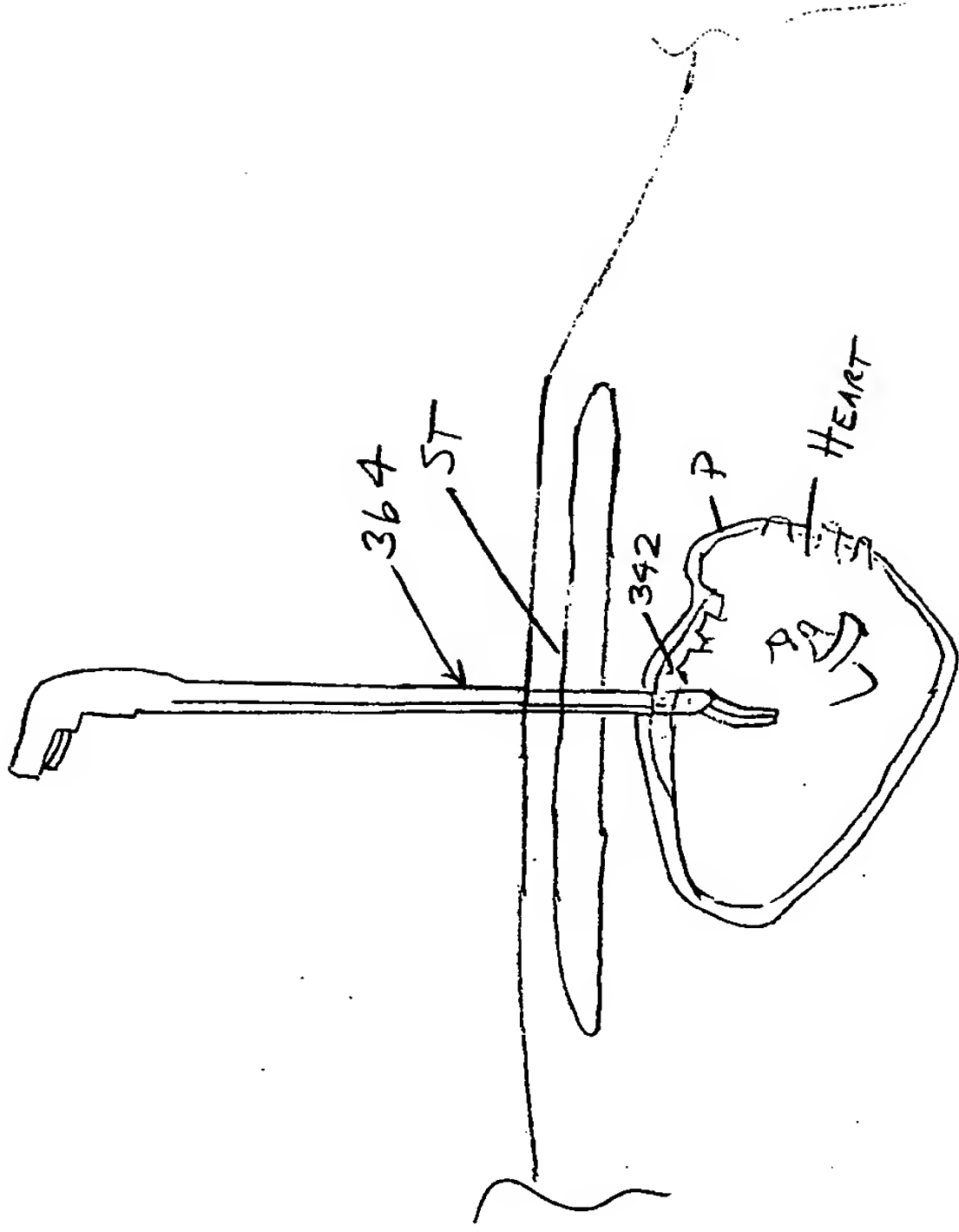

FIG. 95

10015862-121201

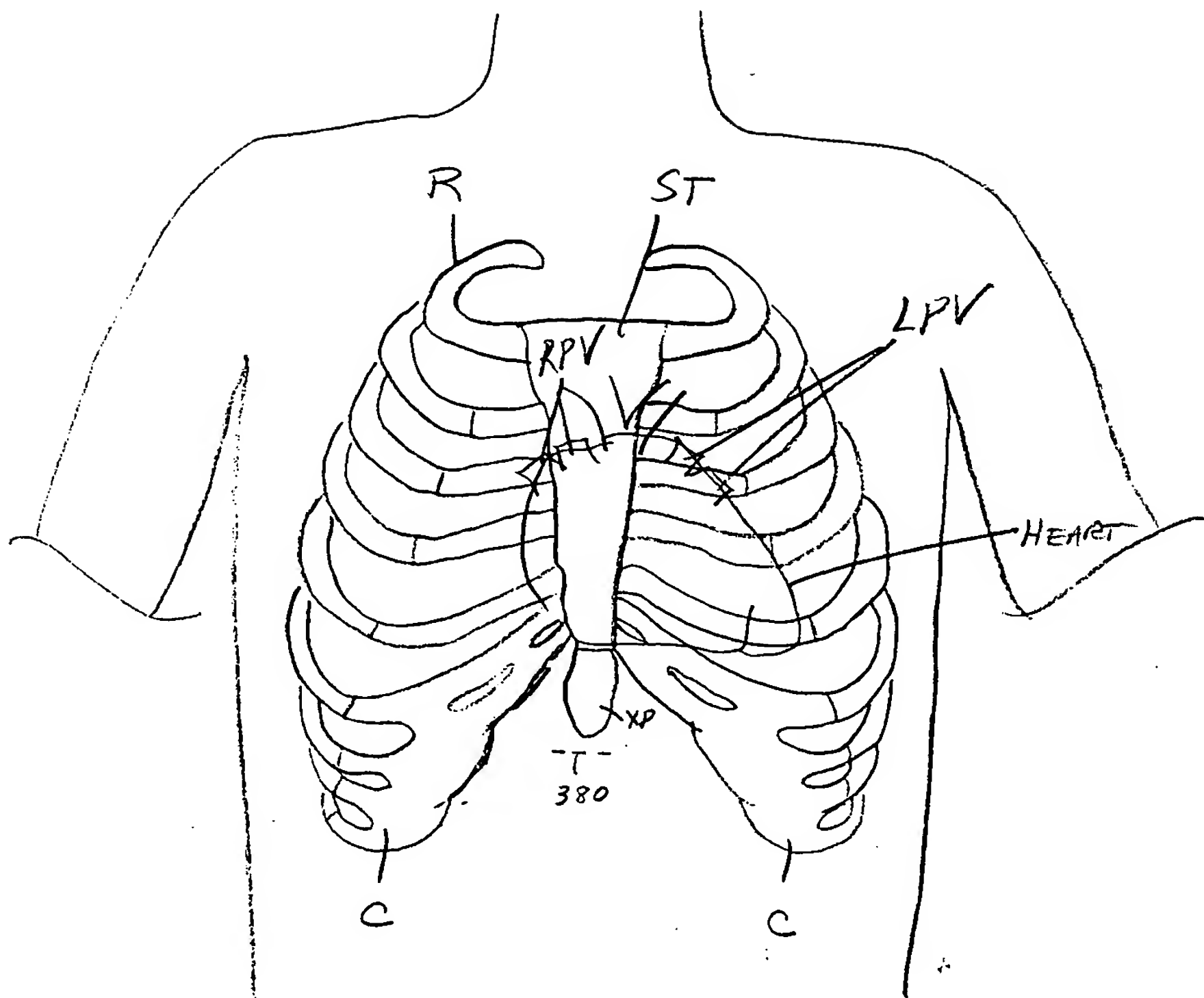

FIG. 96

10015852-121201

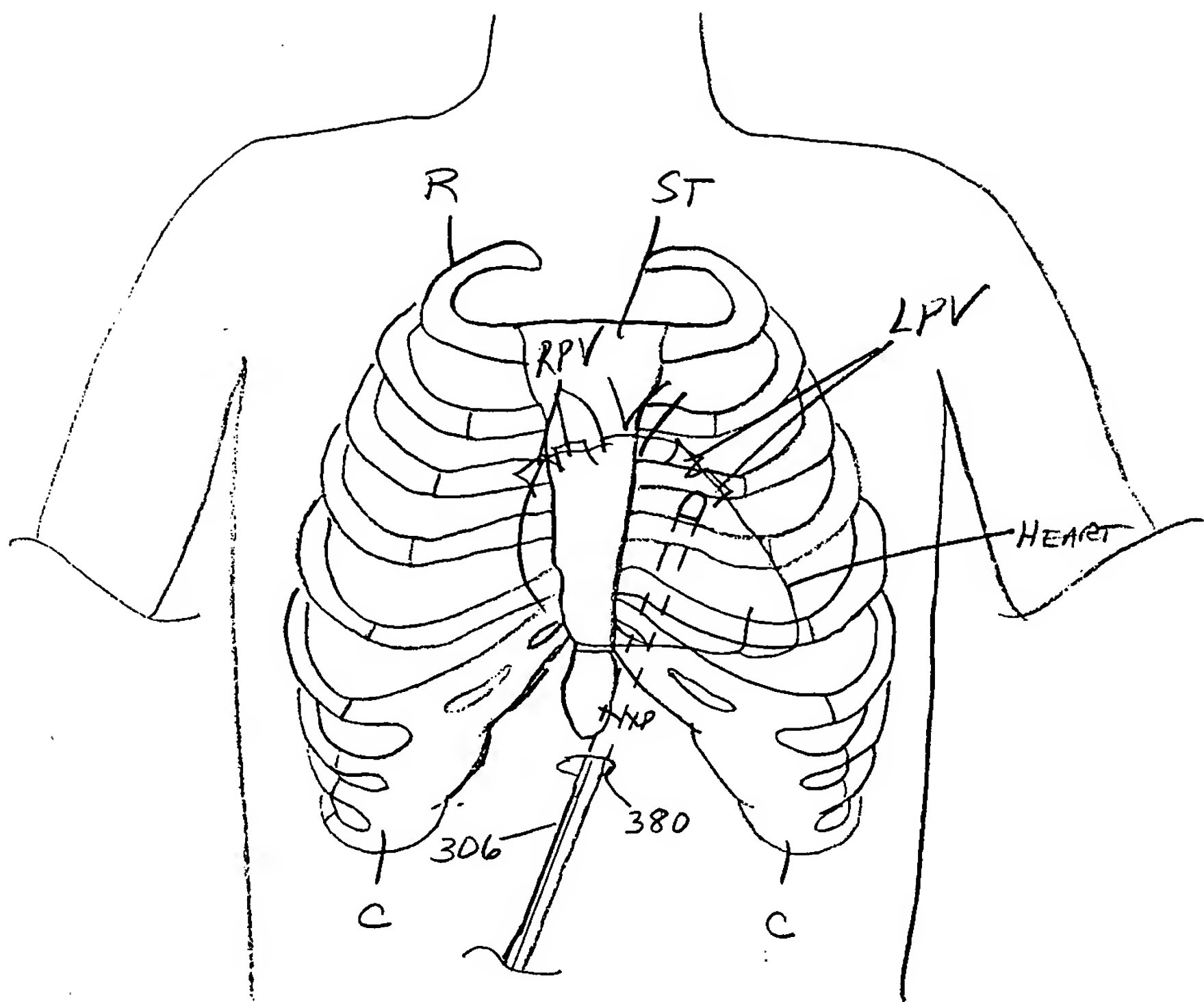

FIG. 97

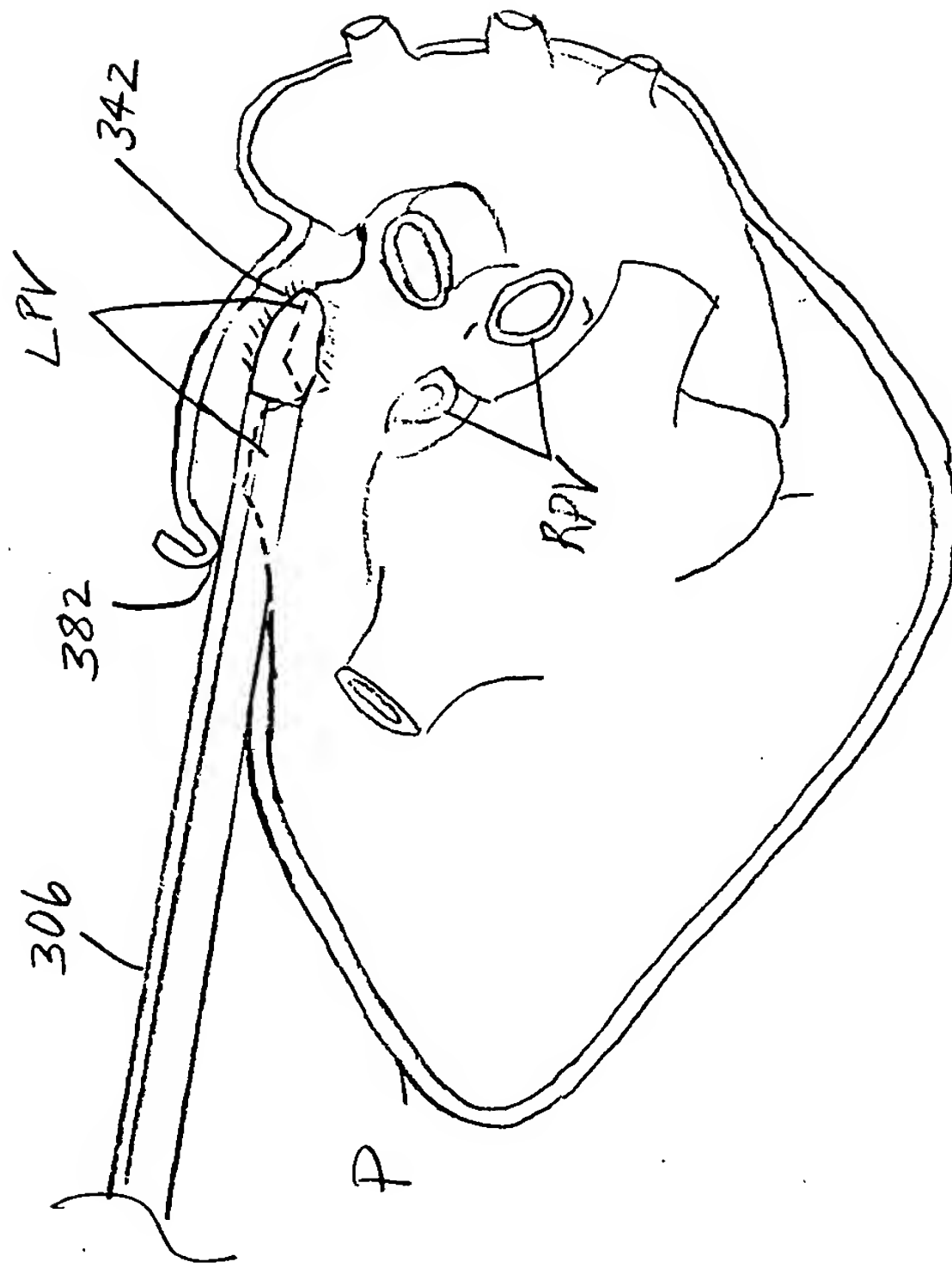

FIG. 98

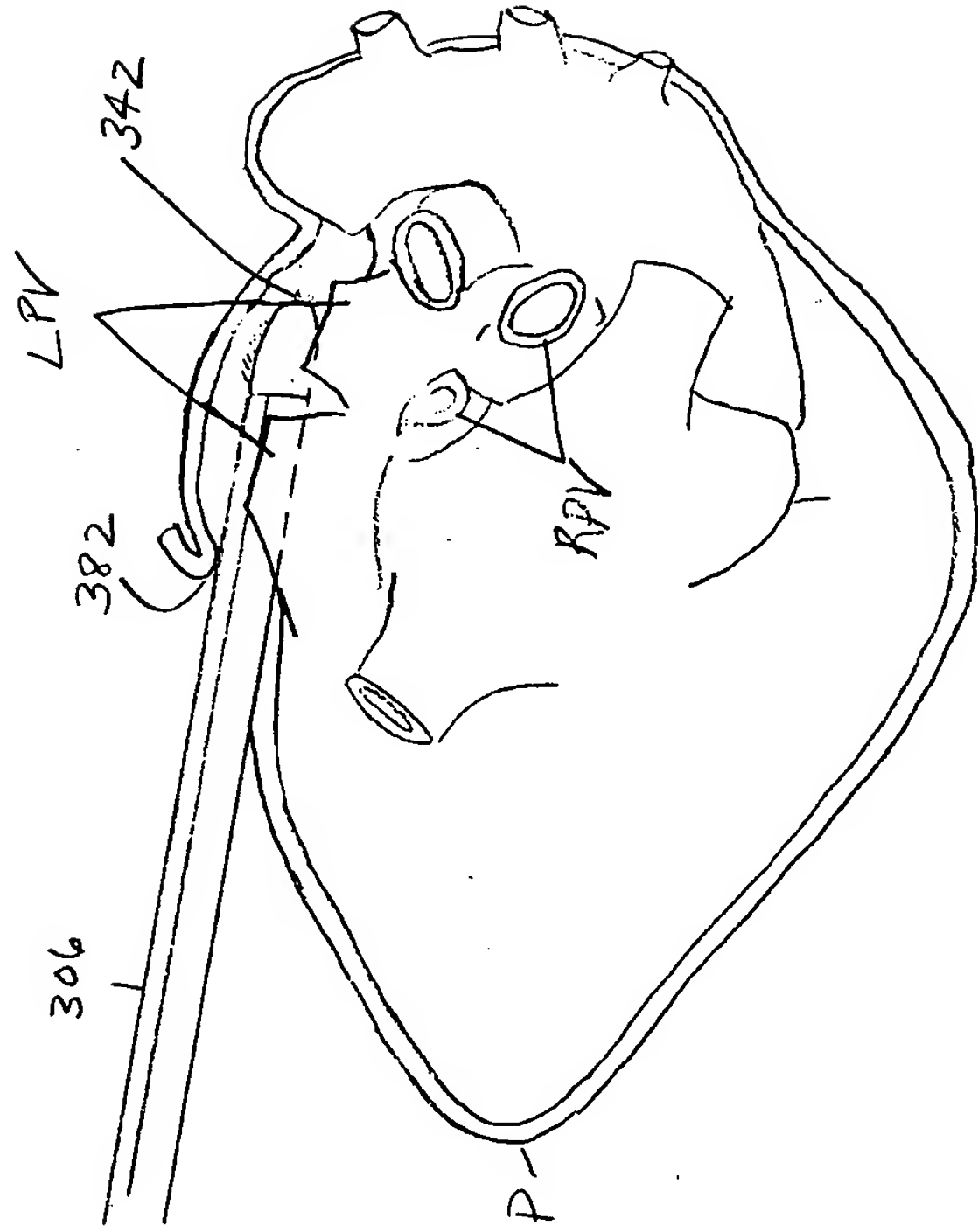

FIG. 99

X

10015862.121201

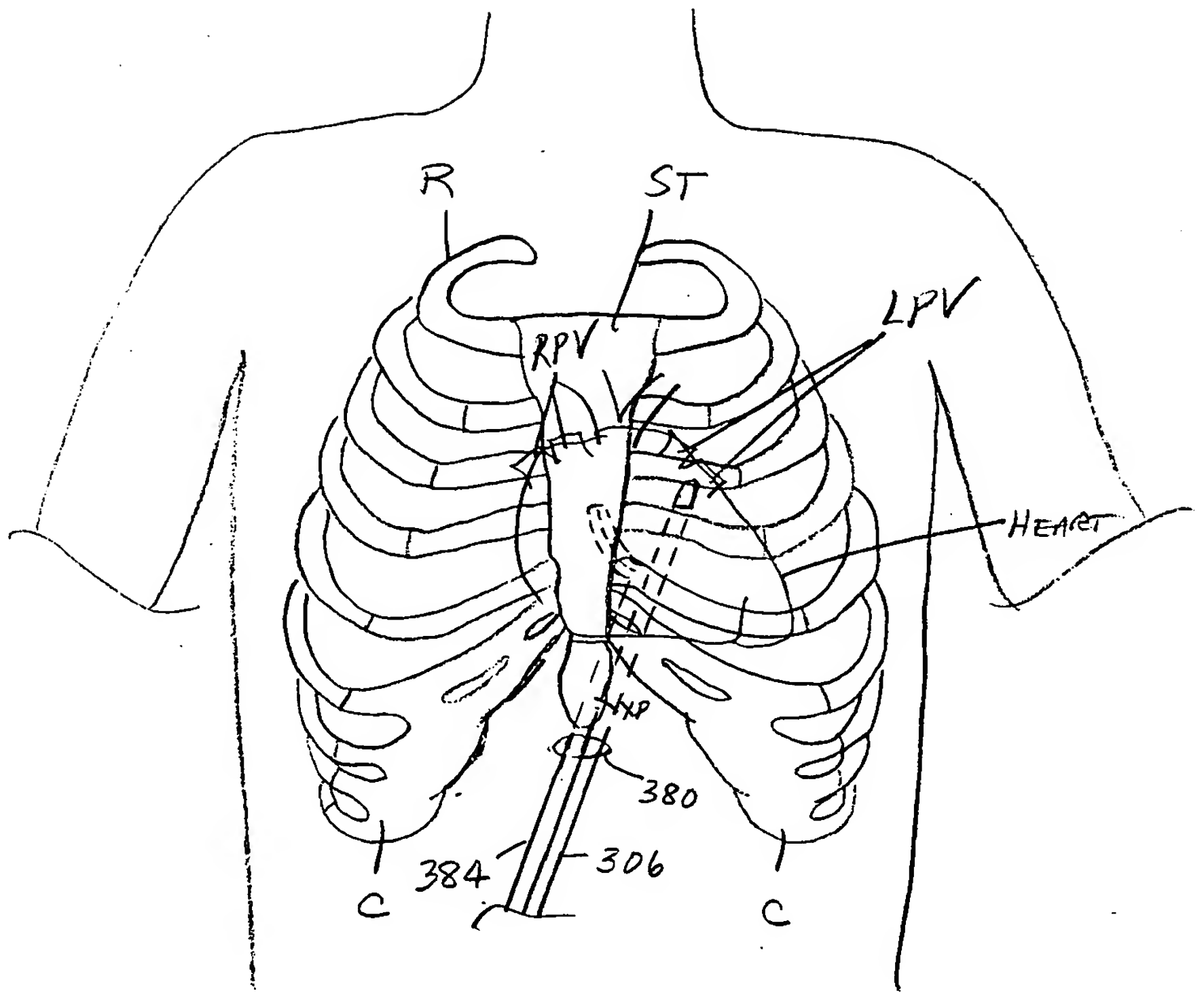

FIG. 100

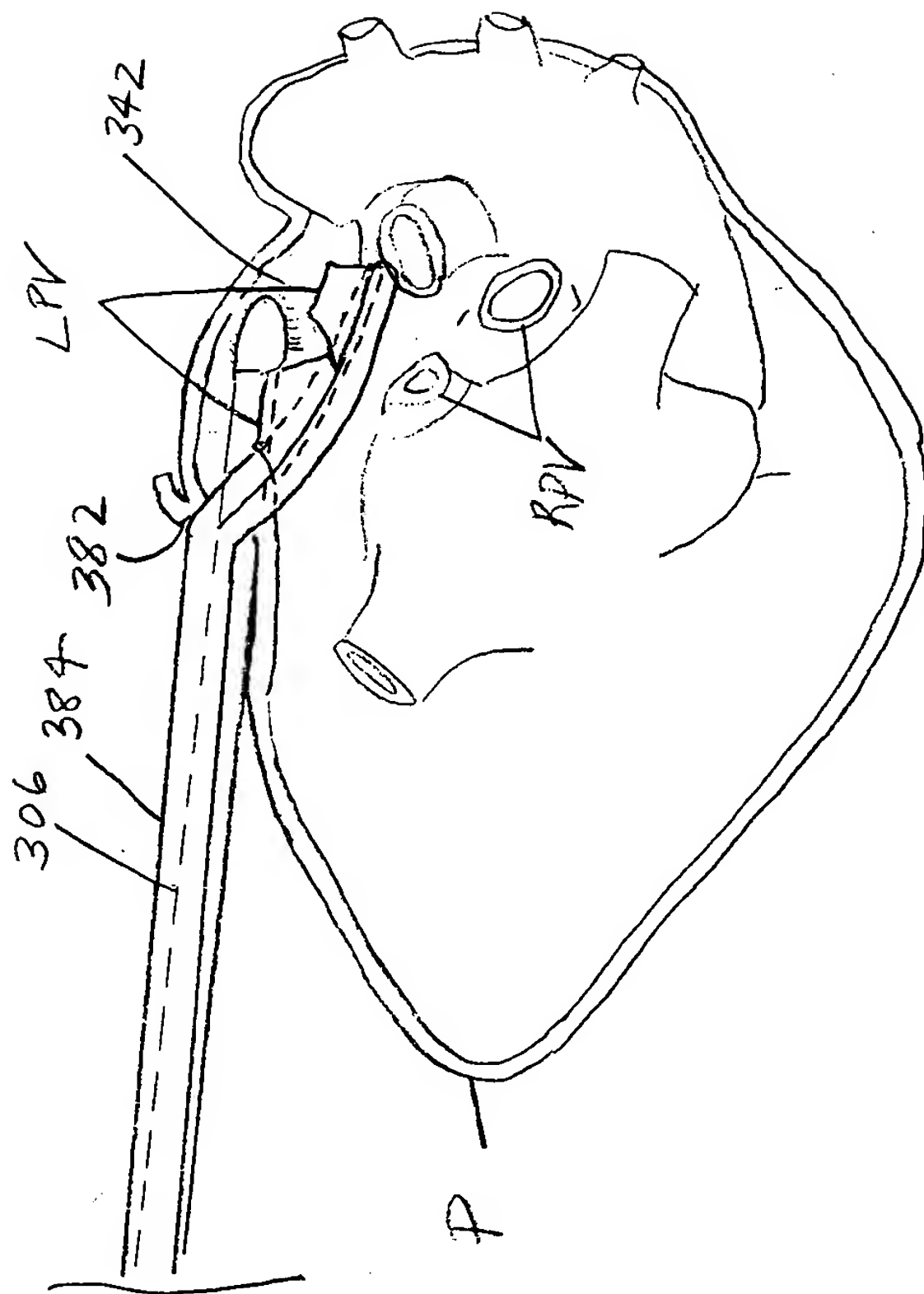

FIG. 101